



โรงพยาบาลสังขะ

700 ถนนสารคาม ตำบลสังขะ อำเภอสังขะ จังหวัดสุรินทร์ 32150

HN : 000020142

Name : นางมวน สมบัติดี

Gender : ชาย

Age : 56 ปี

Operation Date : 19-04-2568 (11:34:44)

โครงการคัดกรองมะเร็งลำไส้ (Colonoscopy Screening)

Screening Report (Colonoscopy)

ENDOSCOPIST

พญ.พัชรียา ปุญฺณสินการ

ASSISTANTS

N/A

ATTENDENT

PATIENT IN: 11:34:44

OPERATION TIME : 11:34:44 - 11:40:17 (5 Minutes)

WITHDRAWAL TIME : 11:40:15 - 11:40:17 (0 Minutes)

INSERTION TIME : 11:34:44 - 11:40:15 (5 Minutes)

PLACE : Station02

ENDOSCOPE USED : medica SN 00000 [medica]

BRIEF HISTORY :

INDICATION : CRC screening

ANESTHESIA : IV sedation

MEDICATION : N/A

BOWEL PREPARATION : Fair PEG

TECHNIQUE : None

FINDINGS:

Anal canal: Internal hemorrhoid grade 1
Rectum: Normal
Sigmoid Colon: Normal
Descending Colon: Normal
Splenic flexure: Normal
Transverse Colon: Normal
Hepatic flexure: Normal
Ascending Colon: Normal
Appendiceal Orifice: Normal
Cecum: Normal
Terminal ileum: Normal

POST-DIAGNOSTIC

Internal hemorrhoid grade 1

PROCEDURE

4523 Colonoscopy

COMPLICATION : No Immediate Complication

ESTIMATED BLOOD LOSS : N/A

BLOOD TRANSFUSION : N/A

PLAN : N/A



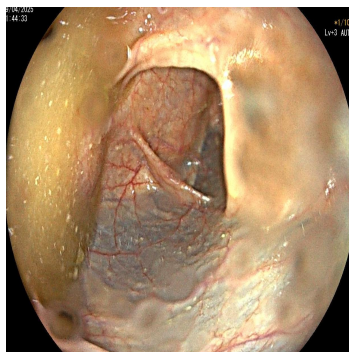

[1]



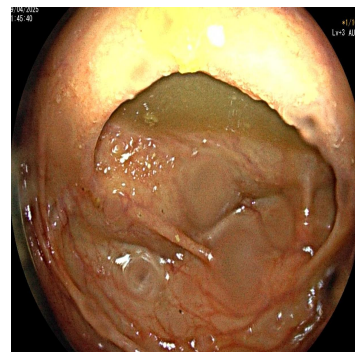

[2]



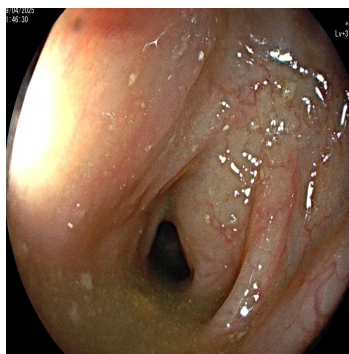

[3]



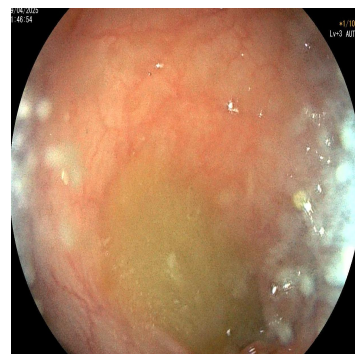

[4]



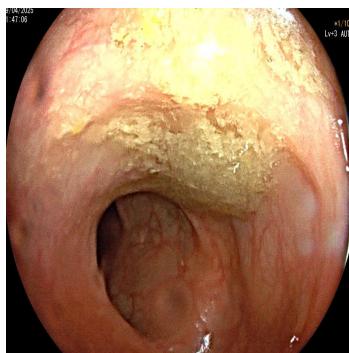

[5]



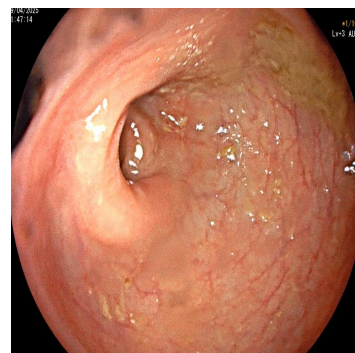

[6]



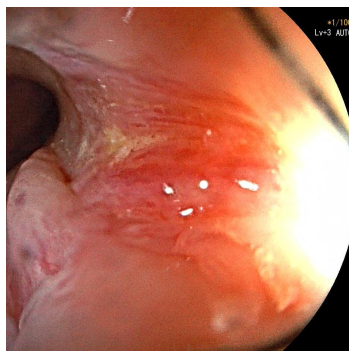

[7]

Signature

WST

พญ.พัชรียา ปุญฺณสินการ

Reported by EndoCAPTURE