



โรงพยาบาลสังขะ

700 ถนนสารคาม ตำบลสังขะ อำเภอสังขะ จังหวัดสุรินทร์ 32150

HN : 000023504

Name : นายสมนึก พลเยี่ยม

Gender : ชาย

Age : 51 ปี

Operation Date : 19-04-2568 (09:17:20)

โครงการคัดกรองมะเร็งลำไส้ (Colonoscopy Screening)

Screening Report (Colonoscopy)

ENDOSCOPIST

พญ.พัชรียา ปุณฺณสันถาร

ASSISTANTS

N/A

ATTENDENT

PATIENT IN: 09:17:20

OPERATION TIME : 09:17:20 - 09:23:44 (6 Minutes)

WITHDRAWAL TIME :

INSERTION TIME :

PLACE : Station02

ENDOSCOPE USED : medica SN 00000 [medica]

BRIEF HISTORY :

INDICATION : CRC screening

ANESTHESIA : IV sedation

MEDICATION : N/A

BOWEL PREPARATION : Poor PEG

TECHNIQUE : None

FINDINGS:

Anal canal:	Normal
Rectum:	Normal
Sigmoid Colon:	diverticulum
Descending Colon:	Normal
Splenic flexure:	Normal
Transverse Colon:	pedunculated polyp at 80 cm from AV
Hepatic flexure:	Normal
Ascending Colon:	diverticulum
Appendiceal Orifice:	diverticulum
Cecum:	diverticulum
Terminal ileum:	Normal

POST-DIAGNOSTIC

K635 Colonic polyp

K573 Diverticulitis/Diverticulosis/Diverticulum

cold snare polypectomy was done

PROCEDURE

4542 Polypectomy

COMPLICATION : None Complication

ESTIMATED BLOOD LOSS : N/A

BLOOD TRANSFUSION : N/A

PLAN : N/A



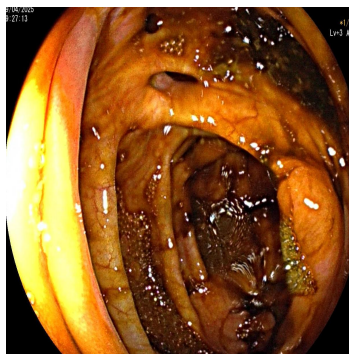

[1]



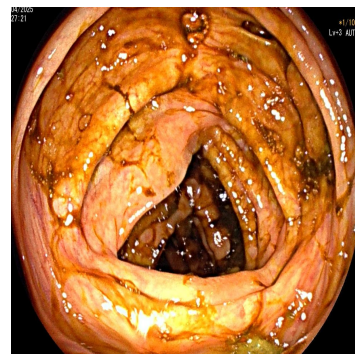

[2]



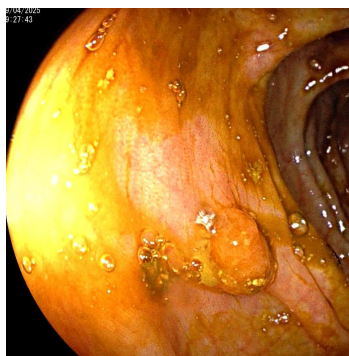

[3]



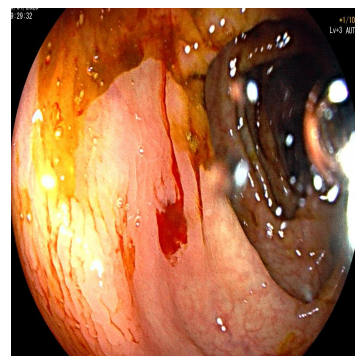

[4]



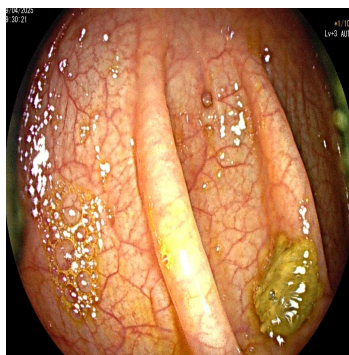

[5]



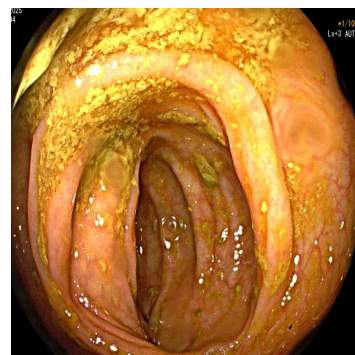

[6]

Signature

WTT

พญ.พัชรียา ปุณฺณสันถาร

Reported by EndoCAPTURE