



โรงพยาบาลสังขะ

700 ถนนสารคาม ตำบลสังขะ อำเภอสังขะ จังหวัดสุรินทร์ 32150

HN : 000029089

Name : นางสาวเวียน บินอริญ

Gender : หญิง

Age : 72 ปี

Operation Date : 20-04-2568 (09:11:21)

โครงการคัดกรองมะเร็งลำไส้ (Colonoscopy Screening)
Screening Report (Colonoscopy)

ENDOSCOPIST

นพ.พิรพงษ์ อินทร์เภา

ASSISTANTS

N/A

ATTENDENT

PATIENT IN: 09:11:21

OPERATION TIME : 09:11:21 - 09:25:05 (13 Minutes)

WITHDRAWAL TIME :

INSERTION TIME :

PLACE :

ENDOSCOPE USED : medica SN 00000 [medica]

BRIEF HISTORY : fit +

INDICATION :

ANESTHESIA : N/A

MEDICATION : N/A

PRE-DIAGNOSTIC : fit +

BOWEL PREPARATION : Good

TECHNIQUE : None

FINDINGS:

Anal canal:

Normal

Rectum:

Normal

Sigmoid Colon:

Normal

Descending Colon:

Normal

Splenic flexure:

Normal

Transverse Colon:

Normal

Hepatic flexure:

Normal

Ascending Colon:

Normal

Appendiceal Orifice:

Normal

Cecum:

Normal

Terminal ileum:

N/A

POST-DIAGNOSTIC

Normal Colonoscopy

PROCEDURE

COMPLICATION : None Complication

ESTIMATED BLOOD LOSS : N/A

BLOOD TRANSFUSION : N/A

PLAN : N/A



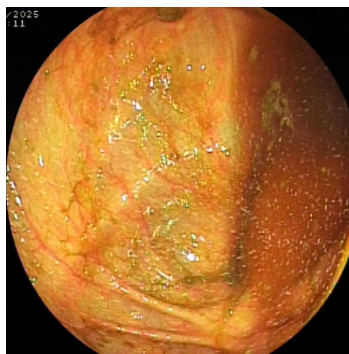

[1]



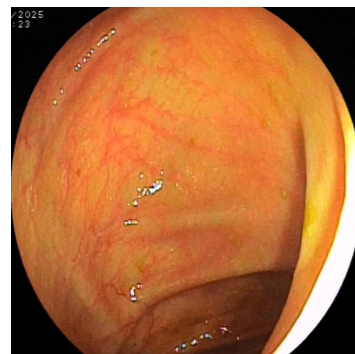

[2]



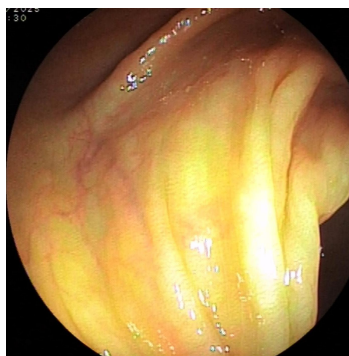

[3]



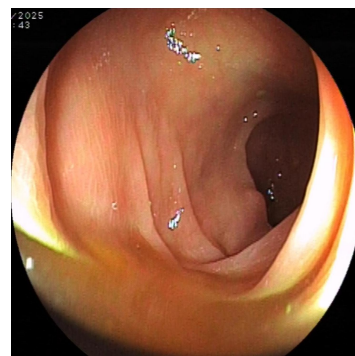

[4]



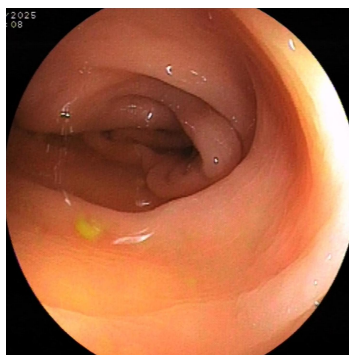

[5]



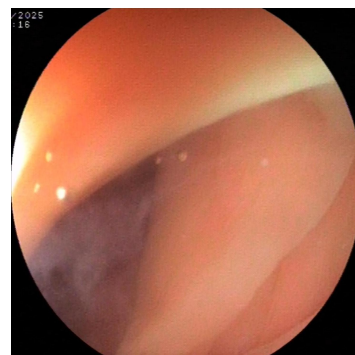

[6]



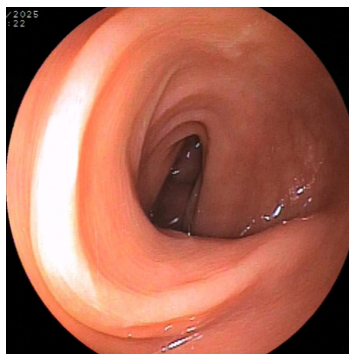

[7]



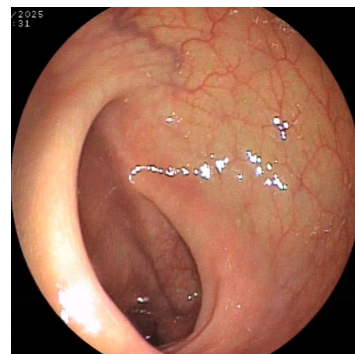

[8]

Signature _____ นพ.พิรพงษ์ อินทร์เภา

Reported by EndoCAPTURE