



โรงพยาบาลสังขะ

700 ถนนสารคาม ตำบลสังขะ อำเภอสังขะ จังหวัดสุรินทร์ 32150

HN : 000030286

Name : นางพลอน ภาวิสิต

Gender : หญิง

Age : 67 ปี

Operation Date : 19-04-2568 (13:34:17)

โครงการคัดกรองมะเร็งลำไส้ (Colonoscopy Screening) Screening Report (Colonoscopy)

ENDOSCOPIST

พญ.พัชรียา ปุญฺณสินการ

ASSISTANTS

N/A

ATTENDENT

PATIENT IN: 13:34:17

OPERATION TIME : 13:34:17 - 13:40:36 (6 Minutes)

WITHDRAWAL TIME :

INSERTION TIME :

PLACE : Station02

ENDOSCOPE USED : medica SN 00000 [medica]

BRIEF HISTORY :

INDICATION : CRC screening

ANESTHESIA : IV sedation

MEDICATION : N/A

BOWEL PREPARATION : Fair PEG

TECHNIQUE : None

FINDINGS:

Anal canal:	Internal hemorrhoid grade 1
Rectum:	Normal
Sigmoid Colon:	Normal
Descending Colon:	Normal
Splenic flexure:	Normal
Transverse Colon:	Normal
Hepatic flexure:	Normal
Ascending Colon:	Normal
Appendiceal Orifice:	Normal
Cecum:	Normal
Terminal ileum:	Normal

POST-DIAGNOSTIC

Internal hemorrhoid grade 1

PROCEDURE

4523 Colonoscopy

COMPLICATION : No Immediate Complication

ESTIMATED BLOOD LOSS : N/A

BLOOD TRANSFUSION : N/A

PLAN : N/A



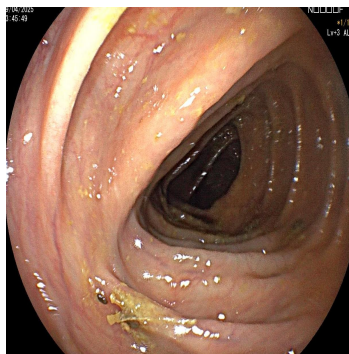

[1]



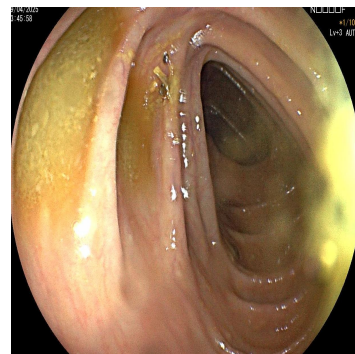

[2]



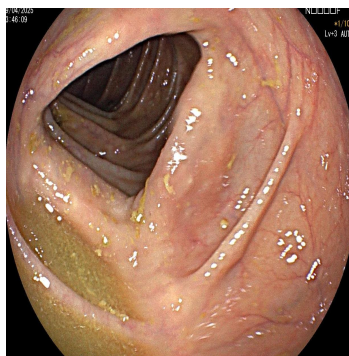

[3]



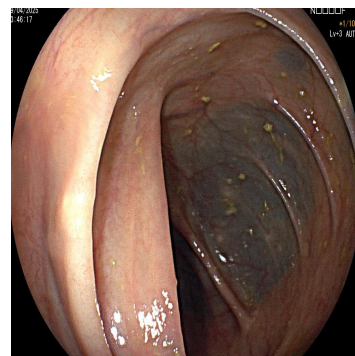

[4]



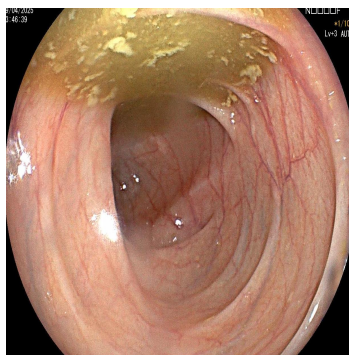

[5]



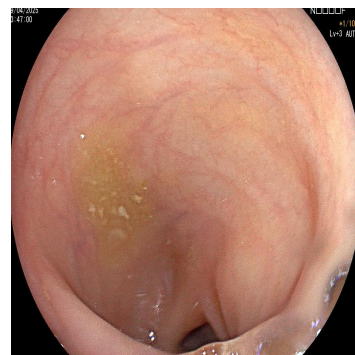

[6]



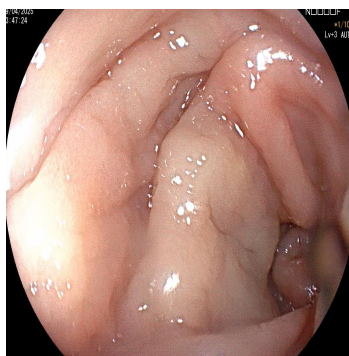

[7]



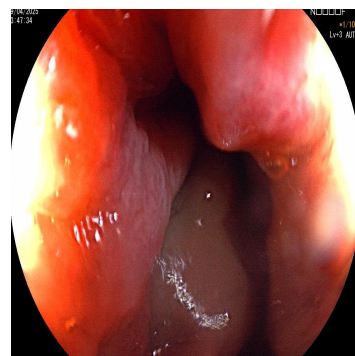

[8]

Signature

WPT

พญ.พัชรียา ปุญฺณสินการ

Reported by EndoCAPTURE