



โรงพยาบาลสังขะ

700 ถนนสารณ ตำบลสังขะ อำเภอสังขะ จังหวัดสุรินทร์ 32150

HN : 000030328

Name : นายบุญถึง พานา

Gender : ชาย

Age : 53 ปี

Operation Date : 19-04-2568 (15:37:22)

โครงการคัดกรองมะเร็งลำไส้ (Colonoscopy Screening)
Screening Report (Colonoscopy)

ENDOSCOPIST

นพ.พิรพงษ์ อินทร์เภา

ASSISTANTS

N/A

ATTENDENT

PATIENT IN: 15:37:10

OPERATION TIME : 15:37:22 - 15:48:04 (10 Minutes)

WITHDRAWAL TIME : 15:47:54 - 15:48:04 (0 Minutes)

INSERTION TIME : 15:37:22 - 15:47:54 (10 Minutes)

PLACE :

ENDOSCOPE USED : medica SN 00000 [medica]

BRIEF HISTORY : fit +

INDICATION : Fit Positive

ANESTHESIA : N/A

MEDICATION : N/A

PRE-DIAGNOSTIC :

BOWEL PREPARATION : Good

TECHNIQUE : None

FINDINGS:

Anal canal: Normal

Rectum: Normal

Sigmoid Colon: Normal

Descending Colon: Normal

Splenic flexure: Normal

Transverse Colon: Normal

Hepatic flexure: Normal

Ascending Colon: Normal

Appendiceal Orifice: Normal

Cecum: Normal

Terminal ileum: N/A

POST-DIAGNOSTIC

Normal Colonoscopy

PROCEDURE

COMPLICATION : None Complication

ESTIMATED BLOOD LOSS : N/A

BLOOD TRANSFUSION : N/A

PLAN : N/A



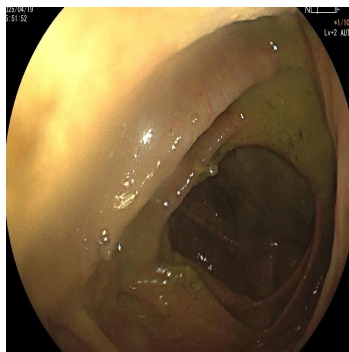

[1]



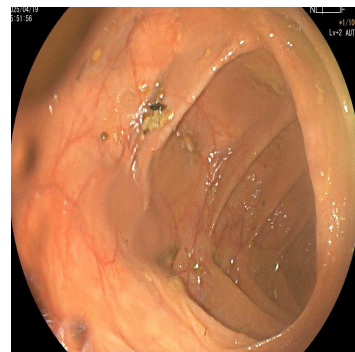

[2]



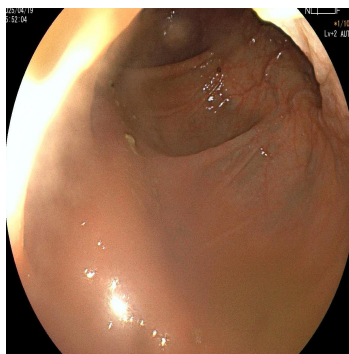

[3]



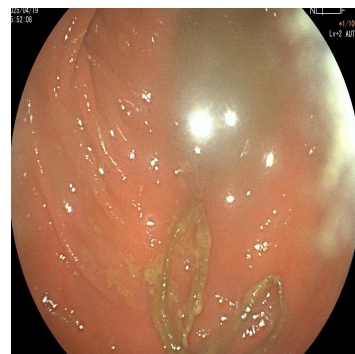

[4]



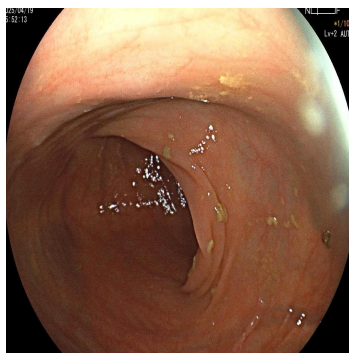

[5]



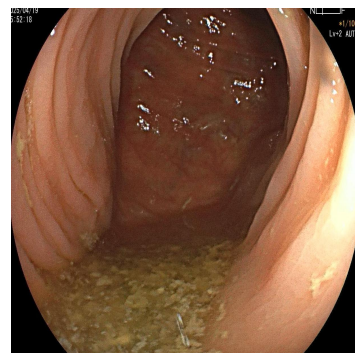

[6]



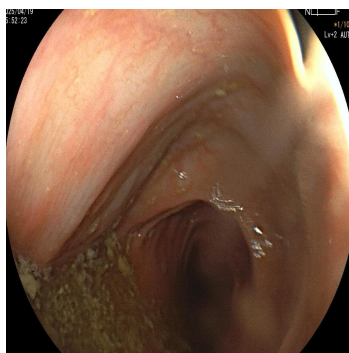

[7]



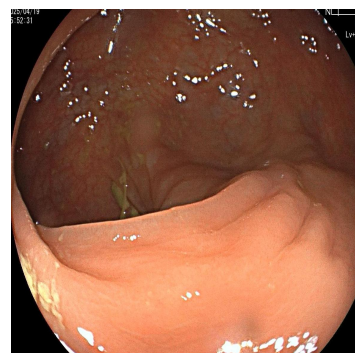

[8]

Signature _____ นพ.พิรพงษ์ อินทร์เภา

Reported by EndoCAPTURE