โรงพยาบาลสังขะ

700 ถนนสาธร ตำบลสังขะ อำเภอสังขะ จังหวัดสุรินทร์ 32150

HN : 000031202

Name : นายประมวล พิศโฉฒ

Gender : ชาย

Age : 55 ปี

Operation Date : 19-04-2568 (09:21:16)

โครงการคัดกรองมะเร็งลำไส้ (Colonoscopy Screening)

Screening Report (Colonoscopy)

ENDOSCOPIST
นพ.สิชานนท์ ยืนยาว

ASSISTANTS
N/A

ATTENDENT

PATIENT IN: 09:19:49
OPERATION TIME : 09:21:16 - 09:33:25 (12 Minutes)
WITHDRAWAL TIME :
INSERTION TIME :
PLACE :
ENDOSCOPE USED : medica SN 00000 [medica]
BRIEF HISTORY : FIT +ve
INDICATION : CRC screening
ANESTHESIA : MAC
MEDICATION : N/A
PRE-DIAGNOSTIC : None
BOWEL PREPARATION : Good PEG
TECHNIQUE : None
FINDINGS:

Anal canal:	Normal
Rectum:	Normal
Sigmoid Colon:	Normal
Descending Colon:	Normal
Splenic flexure:	Normal
Transverse Colon:	Normal
Hepatic flexure:	Normal
Ascending Colon:	Normal
Appendiceal Orifice:	Normal
Cecum:	Normal
Terminal ileum:	Normal

POST-DIAGNOSTIC
Normal Colonoscopy
PROCEDURE
4523 Colonoscopy

COMPLICATION : No Immediate Complication
ESTIMATED BLOOD LOSS : N/A
BLOOD TRANSFUSION : N/A
PLAN : N/A

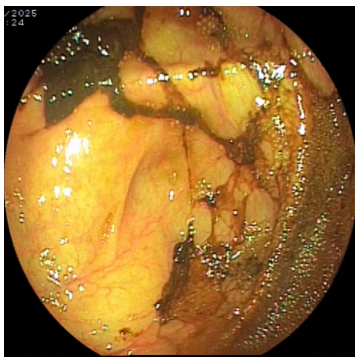
[1]Cecum

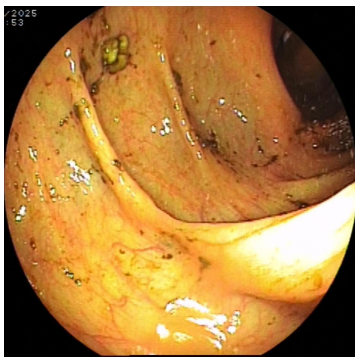
[2]Ascending Colon

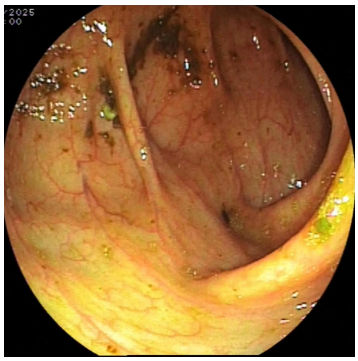
[3]Hepatic flexure

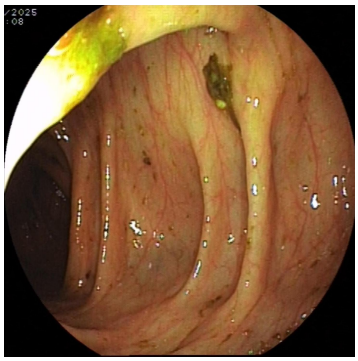
[4]Transverse Colon

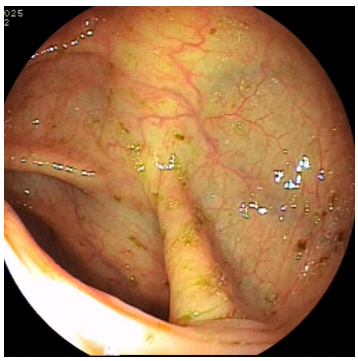
[5]Splenic flexure

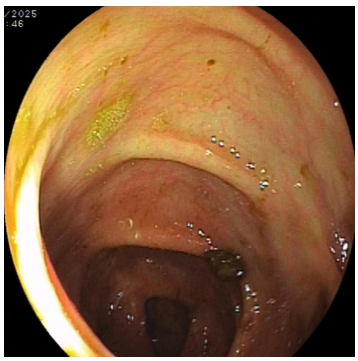
[6]Descending Colon

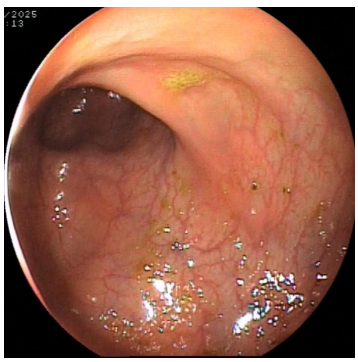
[7]Sigmoid Colon

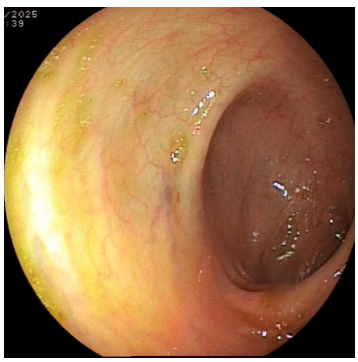
[8]Rectum

Signature นพ.สิชานนท์ ยืนยาว **Reported by EndoCAPTURE**