



โรงพยาบาลสังขะ

700 ถนนสารคาม ตำบลสังขะ อำเภอสังขะ จังหวัดสุรินทร์ 32150

HN : 000031818

Name : นางอรทัย แหวนอ่อน

Gender : ชาย

Age : 61 ปี

Operation Date : 19-04-2568 (14:28:03)

โครงการคัดกรองมะเร็งลำไส้ (Colonoscopy Screening)

Screening Report (Colonoscopy)

ENDOSCOPIST

นพ.ลิขานนท์ ยืนยาว

ASSISTANTS

N/A

ATTENDENT

PATIENT IN: 14:25:31

OPERATION TIME : 14:28:03 - 15:11:49 (43 Minutes)

WITHDRAWAL TIME : 15:11:16 - 15:11:49 (0 Minutes)

INSERTION TIME : 14:28:03 - 15:11:16 (43 Minutes)

PLACE :

ENDOSCOPE USED : medica SN 00000 [medica]

BRIEF HISTORY : FIT +ve

INDICATION : Fit Positive

ANESTHESIA : N/A

MEDICATION : N/A

PRE-DIAGNOSTIC :

BOWEL PREPARATION : Fair

TECHNIQUE : None

FINDINGS:

Anal canal:

Normal

Rectum:

Normal

Sigmoid Colon:

pedunculated polyp 15 cm from AV

Descending Colon:

Normal

Splenic flexure:

Normal

Transverse Colon:

Normal

Hepatic flexure:

Normal

Ascending Colon:

Normal

Appendiceal Orifice:

Normal

Cecum:

Normal

Terminal ileum:

Normal

POST-DIAGNOSTIC

K635 Colonic polyp

PROCEDURE

4542 Polypectomy

4523 Colonoscopy

SPECIMEN : polyp 15 cm 1 Bottle

COMPLICATION : No Immediate Complication

ESTIMATED BLOOD LOSS : N/A

BLOOD TRANSFUSION : N/A

PLAN : N/A



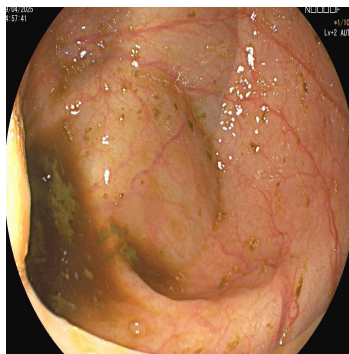

[1]Cecum



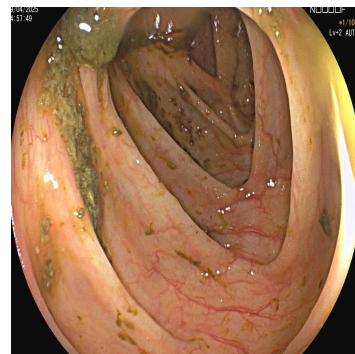

[2]Ascending Colon



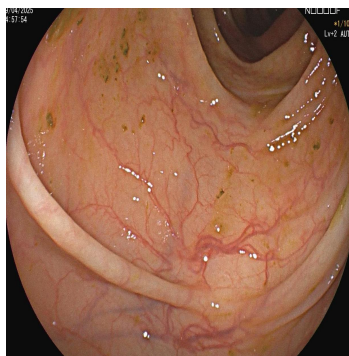

[3]Hepatic flexure



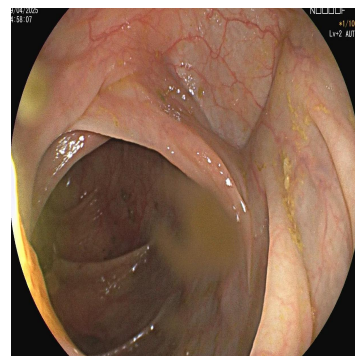

[4]Transverse Colon



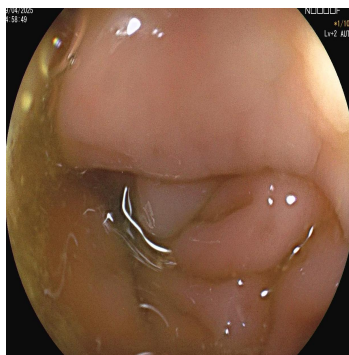

[5]Splenic flexure



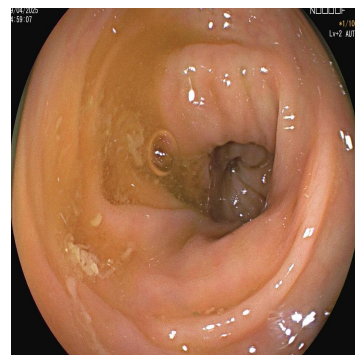

[6]Descending Colon



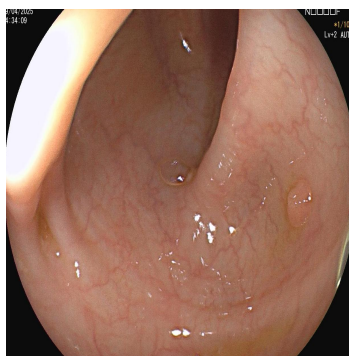

[7]Sigmoid Colon



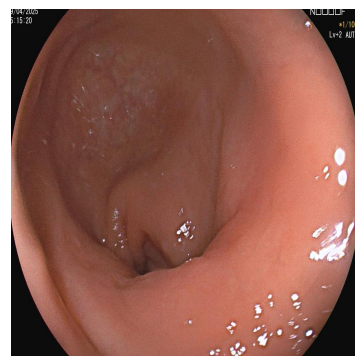

[8]Rectum

Signature _____ นพ.ลิขานนท์ ยืนยาว

Reported by EndoCAPTURE