



โรงพยาบาลสังขะ

700 ถนนสารณ ตำบลสังขะ อำเภอสังขะ จังหวัดสุรินทร์ 32150

HN : 000035671

Name : นายยวง สุวรรณศรี

Gender : ชาย

Age : 62 ปี

Operation Date : 19-04-2568 (14:42:18)

โครงการคัดกรองมะเร็งลำไส้ (Colonoscopy Screening) Screening Report (Colonoscopy)

ENDOSCOPIST

นพ.นภาพงษ์ ประดับสุข

ASSISTANTS

N/A

ATTENDENT

PATIENT IN: 14:41:36

OPERATION TIME : 14:42:18 - 15:08:57 (26 Minutes)

WITHDRAWAL TIME : 14:51:31 - 15:08:57 (17 Minutes)

INSERTION TIME : 14:42:18 - 14:51:31 (9 Minutes)

PLACE :

ENDOSCOPE USED : medica SN 00000 [medica]

BRIEF HISTORY : fit+ve

INDICATION : Fit Positive

ANESTHESIA : N/A

MEDICATION : N/A

PRE-DIAGNOSTIC :

BOWEL PREPARATION : None

TECHNIQUE : None

FINDINGS:

Anal canal:

Normal

Rectum:

polyp 0.3 cm , 20 cm from AV

Sigmoid Colon:

Normal

Descending Colon:

Normal

Splenic flexure:

Normal

Transverse Colon:

Normal

Hepatic flexure:

Normal

Ascending Colon:

Normal

Appendiceal Orifice:

Normal

Cecum:

Normal

Terminal ileum:

Normal

POST-DIAGNOSTIC

K621 Rectal polyp

PROCEDURE

4523 Colonoscopy

4542 Polypectomy

COMPLICATION : None Complication

ESTIMATED BLOOD LOSS : N/A

BLOOD TRANSFUSION : N/A

PLAN : N/A



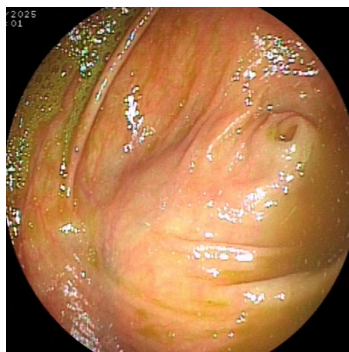

[1]Appendiceal Orifice



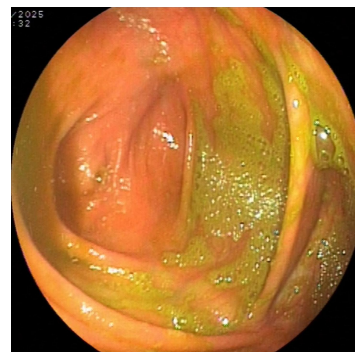

[2]Cecum



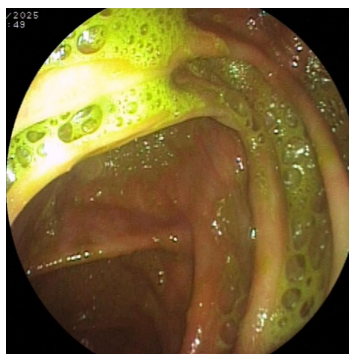

[3]Ascending Colon



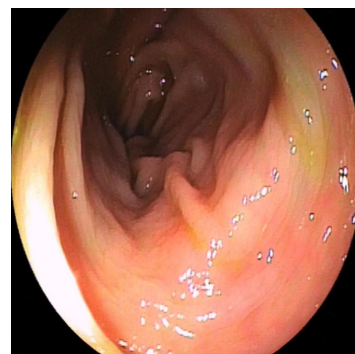

[4]Transverse Colon



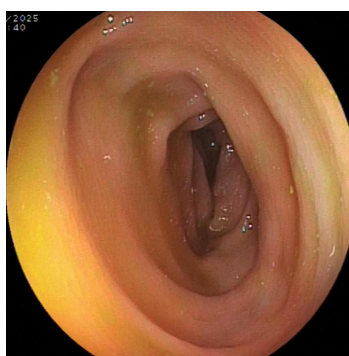

[5]Splenic flexure



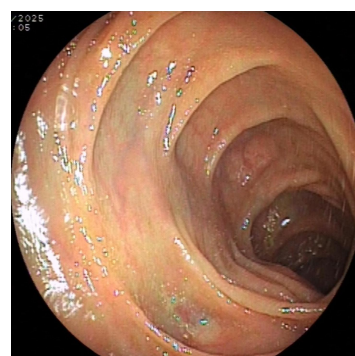

[6]Descending Colon



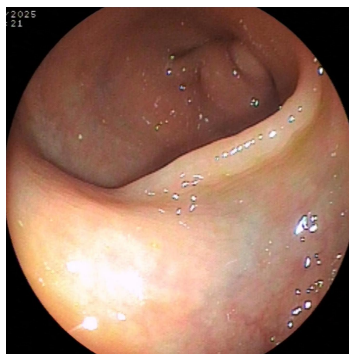

[7]Rectum



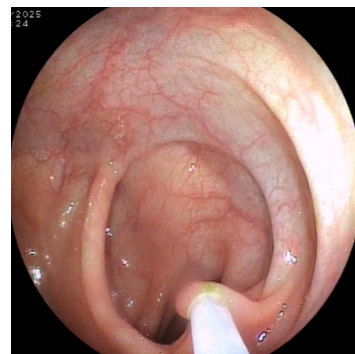

[8]Rectum

Signature _____ นพ.นภาพงษ์ ประดับสุข

Reported by EndoCAPTURE