



โรงพยาบาลสังขะ

700 ถนนสารณ ตำบลสังขะ อำเภอสังขะ จังหวัดสุรินทร์ 32150

HN : 000036482

Name : นางสาวอิง อินทรบุษ

Gender : หญิง

Age : 62 ปี

Operation Date : 19-04-2568 (11:23:27)

โครงการคัดกรองมะเร็งลำไส้ (Colonoscopy Screening) Screening Report (Colonoscopy)

ENDOSCOPIST

นพ.พัชร ฮ่อรินทร์

ASSISTANTS

N/A

ATTENDENT

PATIENT IN: 11:22:17

OPERATION TIME : 11:23:27 - 11:32:24 (8 Minutes)

WITHDRAWAL TIME : 11:31:59 - 11:32:24 (0 Minutes)

INSERTION TIME : 11:23:27 - 11:31:59 (8 Minutes)

PLACE :

ENDOSCOPE USED : medica SN 00000 [medica]

BRIEF HISTORY :

INDICATION :

ANESTHESIA : N/A

MEDICATION : N/A

BOWEL PREPARATION : None

TECHNIQUE : None

FINDINGS:

Anal canal:	Normal
Rectum:	Normal
Sigmoid Colon:	Normal
Descending Colon:	polyp 0.5 cm
Splenic flexure:	Normal
Transverse Colon:	Normal
Hepatic flexure:	Normal
Ascending Colon:	Normal
Appendiceal Orifice:	Normal
Cecum:	Normal
Terminal ileum:	N/A

POST-DIAGNOSTIC

K635 Colonic polyp

PROCEDURE

4523 Colonoscopy

4542 Polypectomy

COMPLICATION : None Complication

ESTIMATED BLOOD LOSS : N/A

BLOOD TRANSFUSION : N/A

PLAN : N/A



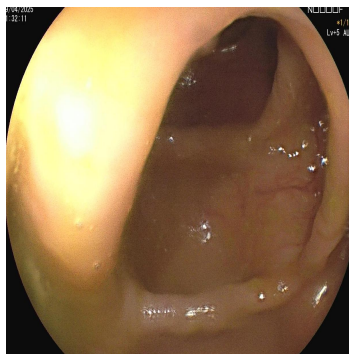

[1]



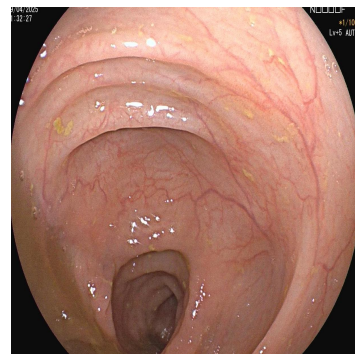

[2]



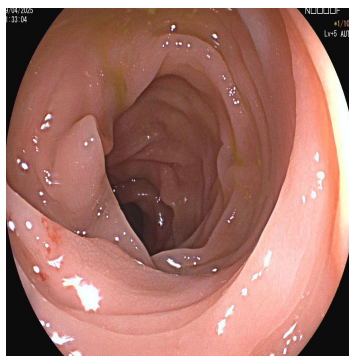

[3]



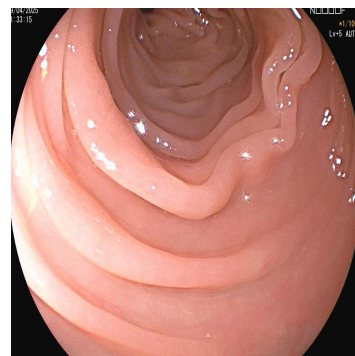

[4]



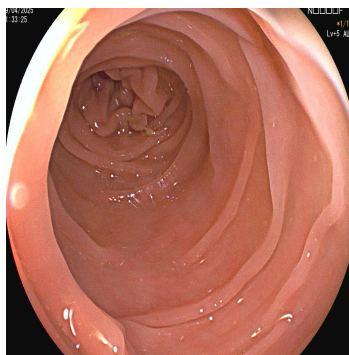

[5]



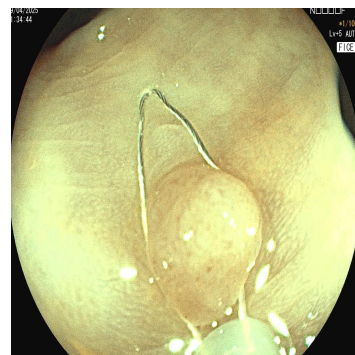

[6]



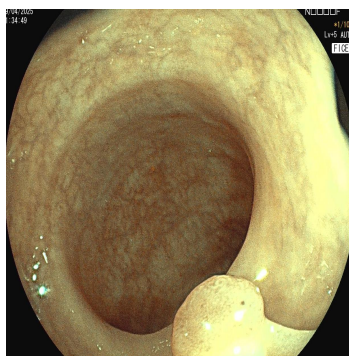

[7]



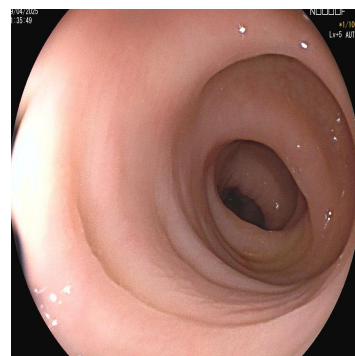

[8]

Signature

นพ.พัชร ฮ่อรินทร์

Reported by EndoCAPTURE