



โรงพยาบาลสังขะ

700 ถนนสารน ตำบลสังขะ อำเภอสังขะ จังหวัดสุรินทร์ 32150

HN : 000037406

Name : นางเอียง โพธิ์หอม

Gender : หญิง

Age : 69 ปี

Operation Date : 20-04-2568 (13:44:07)

โครงการคัดกรองมะเร็งลำไส้ (Colonoscopy Screening)

Screening Report (Colonoscopy)

ENDOSCOPIST

นพ.ภาพงษ์ ประดับสุข

ASSISTANTS

N/A

ATTENDENT

PATIENT IN: 13:42:33

OPERATION TIME : 13:44:07 - 14:01:58 (17 Minutes)

WITHDRAWAL TIME : 14:00:53 - 14:01:58 (1 Minutes)

INSERTION TIME : 13:44:07 - 14:00:53 (16 Minutes)

PLACE :

ENDOSCOPE USED : medica SN 00000 [medica]

BRIEF HISTORY : FIT test+ve

INDICATION : Fit Positive

ANESTHESIA : N/A

MEDICATION : N/A

PRE-DIAGNOSTIC :

BOWEL PREPARATION : None

TECHNIQUE : None

FINDINGS:

Anal canal: Normal

Rectum: Normal

Sigmoid Colon: polyp 1 cm at 30 cm from AV

Descending Colon: Normal

Splenic flexure: Normal

Transverse Colon: Normal

Hepatic flexure: polyp 0.5 cm 60 cm from AV

Ascending Colon: Normal

Appendiceal Orifice: Normal

Cecum: Normal

Terminal ileum: Normal

POST-DIAGNOSTIC

K635 Colonic polyp

PROCEDURE

4523 Colonoscopy

4542 Polypectomy

Hemoclip 1 pcs.

COMPLICATION : None Complication

ESTIMATED BLOOD LOSS : N/A

BLOOD TRANSFUSION : N/A

PLAN : N/A



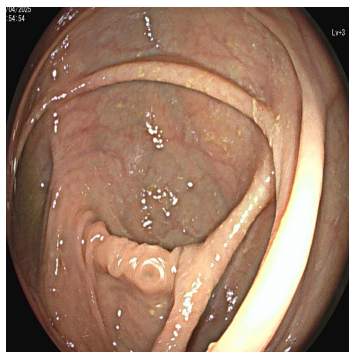

[1]



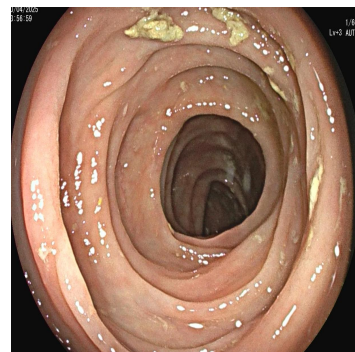

[2]



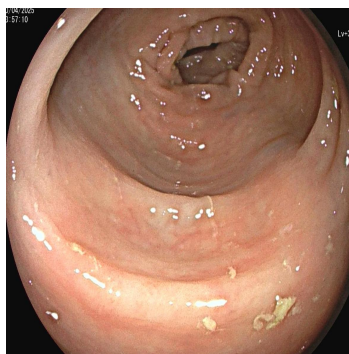

[3]



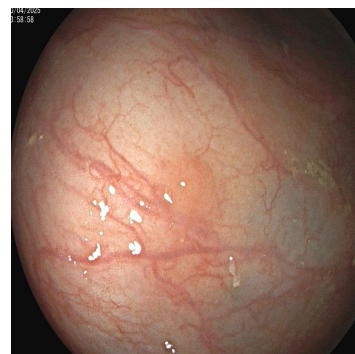

[4]



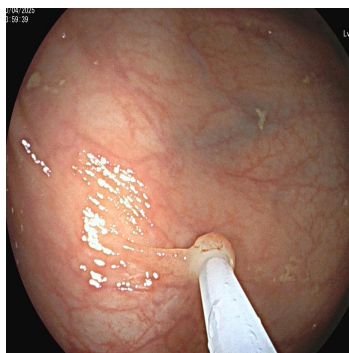

[5]



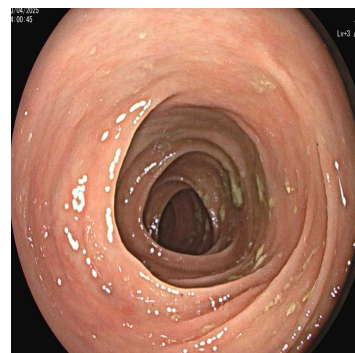

[6]



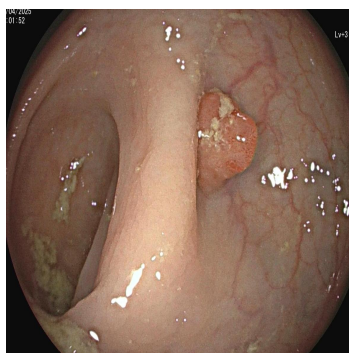

[7]



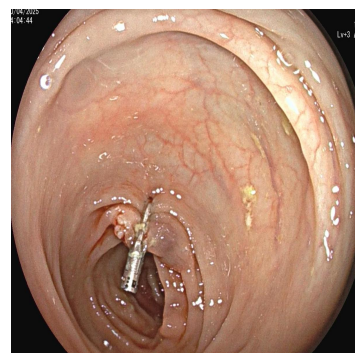

[8]

Signature _____ นพ.ภาพงษ์ ประดับสุข

Reported by EndoCAPTURE