



โรงพยาบาลสังขะ

700 ถนนสารคาม ตำบลสังขะ อำเภอสังขะ จังหวัดสุรินทร์ 32150

HN : 000037552

Name : นางแตงนก อินทร์ตา

Gender : หญิง

Age : 64 ปี

Operation Date : 20-04-2568 (13:41:56)

โครงการคัดกรองมะเร็งลำไส้ (Colonoscopy Screening)

Screening Report (Colonoscopy)

ENDOSCOPIST

พญ.พัชรียา ปุญสันถาร

ASSISTANTS

N/A

ATTENDENT

PATIENT IN: 13:41:56

OPERATION TIME : 13:41:56 - 13:57:56 (16 Minutes)

WITHDRAWAL TIME :

INSERTION TIME :

PLACE : Station02

ENDOSCOPE USED : medica SN 00000 [medica]

BRIEF HISTORY :

INDICATION : CRC screening

ANESTHESIA : IV sedation

MEDICATION : N/A

BOWEL PREPARATION : Good PEG

TECHNIQUE : None

FINDINGS:

Anal canal:

Normal

Rectum:

Normal

Sigmoid Colon:

polyp 30 cm from AV

Descending Colon:

Normal

Splenic flexure:

Normal

Transverse Colon:

polyp at 50, 70 cm from AV

Hepatic flexure:

Normal

Ascending Colon:

Normal

Appendiceal Orifice:

Normal

Cecum:

Normal

Terminal ileum:

Normal

POST-DIAGNOSTIC

K635 Colonic polyp

PROCEDURE

4542 Polypectomy

Hemoclip 1 pcs hot snare polypectomy with 1 endoclip at 70 cm from AV

forceps polypectomy was done at 50, 30 cm from AV

COMPLICATION : No Immediate Complication

ESTIMATED BLOOD LOSS : N/A

BLOOD TRANSFUSION : N/A

PLAN : N/A



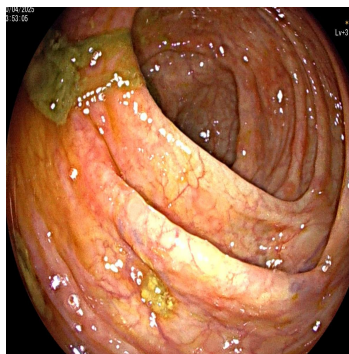

[1]



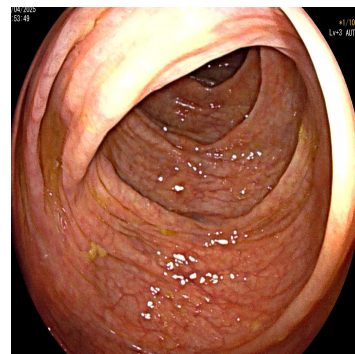

[2]



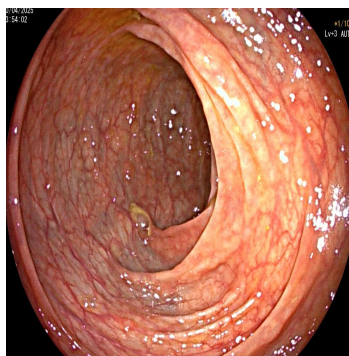

[3]



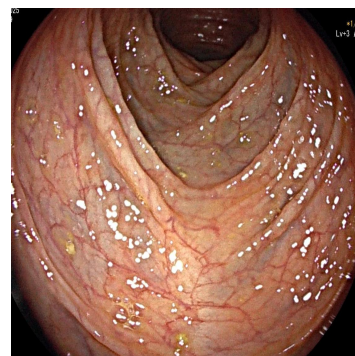

[4]



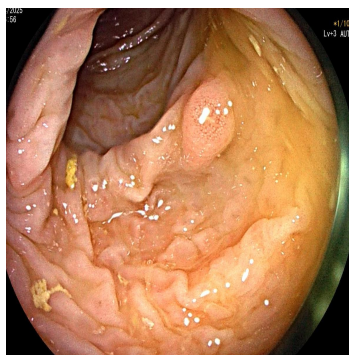

[5] Transverse Colon



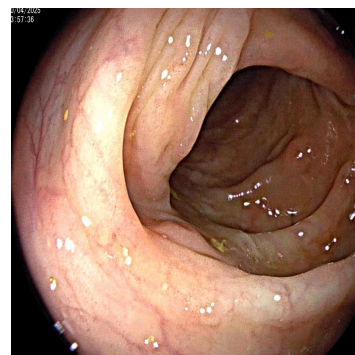

[6]



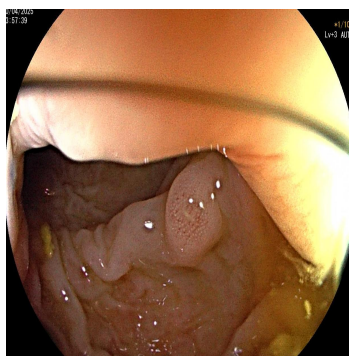

[7] Transverse Colon



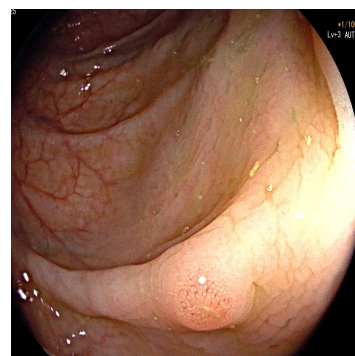

[8] Transverse Colon

Signature

WCT

พญ.พัชรียา ปุญสันถาร

Reported by EndoCAPTURE



โรงพยาบาลสังขะ

700 ถนนสารคาม ตำบลสังขะ อำเภอสังขะ จังหวัดสุรินทร์ 32150

HN : 000037552

Name : นางแตงนภา อินทร์ตา

Gender : หญิง

Age : 64 ปี

Operation Date : 20-04-2568 (13:41:56)

โครงการคัดกรองมะเร็งลำไส้ (Colonoscopy Screening)
Screening Report (Colonoscopy)



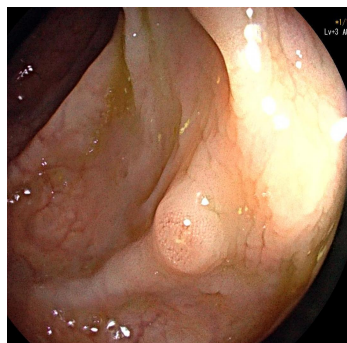

[9]



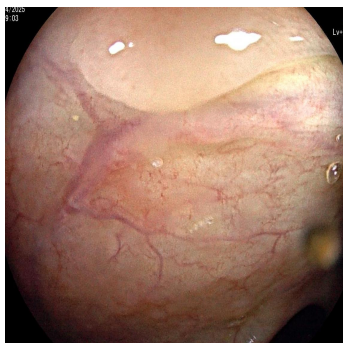

[10]



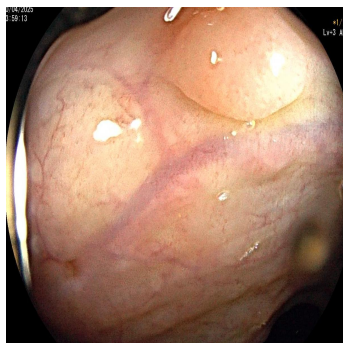

[11] Transverse Colon



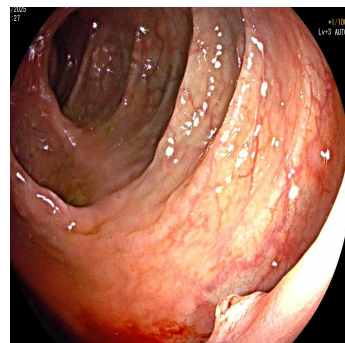

[12] Transverse Colon



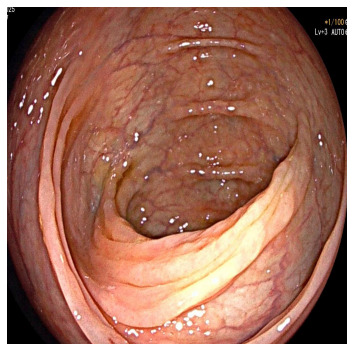

[13]



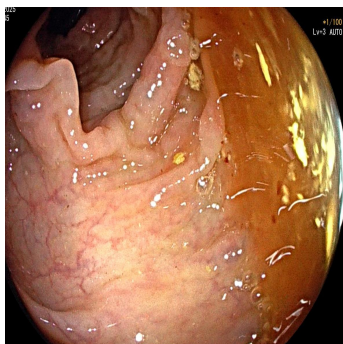

[14]



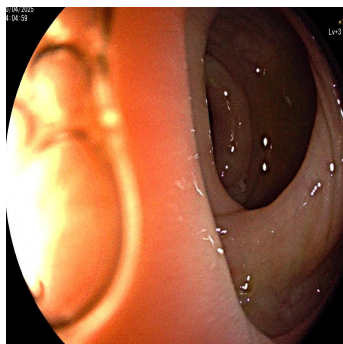

[15]



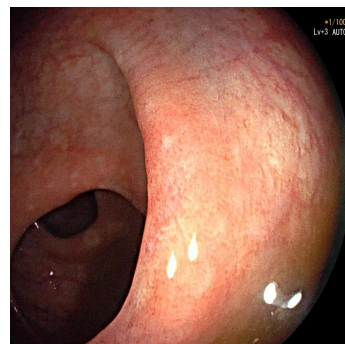

[16]

Signature

WWT

พญ.พัชรียา ปุญสินการ

Reported by EndoCAPTURE