



โรงพยาบาลสังขะ

700 ถนนสารคาม ตำบลสังขะ อำเภอสังขะ จังหวัดสุรินทร์ 32150

HN : 000039785

Name : นายสมชัย ศรีสุวรรณ

Gender : ชาย

Age : 69 ปี

Operation Date : 19-04-2568 (13:11:22)

โครงการคัดกรองมะเร็งลำไส้ (Colonoscopy Screening)

Screening Report (Colonoscopy)

ENDOSCOPIST

พญ.ขวัญชนก จ้อยสำเภา

ASSISTANTS

N/A

ATTENDENT

PATIENT IN: 13:11:22

OPERATION TIME : 13:11:22 - 13:30:37 (19 Minutes)

WITHDRAWAL TIME : 13:30:35 - 13:30:37 (0 Minutes)

INSERTION TIME : 13:11:22 - 13:30:35 (19 Minutes)

PLACE : Station02

ENDOSCOPE USED : medica SN 00000 [medica]

BRIEF HISTORY :

INDICATION : Fit Positive

ANESTHESIA : N/A

MEDICATION : N/A

BOWEL PREPARATION : Good

TECHNIQUE : None

FINDINGS:

Anal canal:

Normal

Rectum:

Normal

Sigmoid Colon:

polyp 0.5 cm at 30 cm from AV -> polypectomy c bx c clip

Descending Colon:

Normal

Splenic flexure:

Normal

Transverse Colon:

Normal

Hepatic flexure:

Normal

Ascending Colon:

Normal

Appendiceal Orifice:

Normal

Cecum:

Normal

Terminal ileum:

N/A

POST-DIAGNOSTIC

K635 Colonic polyp

PROCEDURE

4523 Colonoscopy

4542 Polypectomy

45432 Hemoclip

4525 Biopsy

COMPLICATION : None Complication

ESTIMATED BLOOD LOSS : N/A

BLOOD TRANSFUSION : N/A

PLAN : N/A



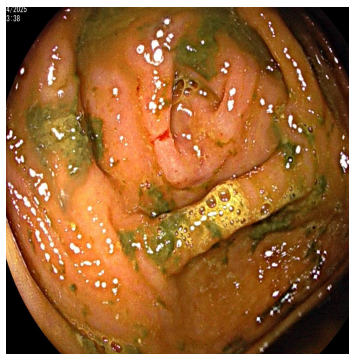

[1]



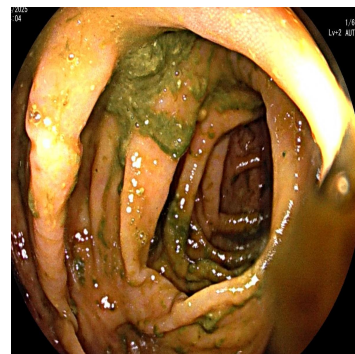

[2]



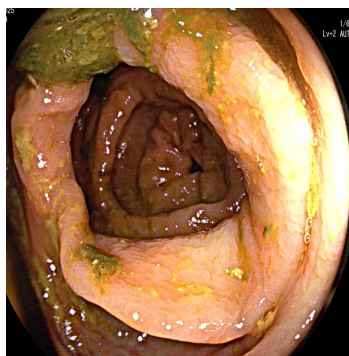

[3]



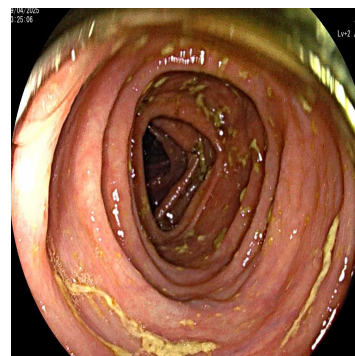

[4]



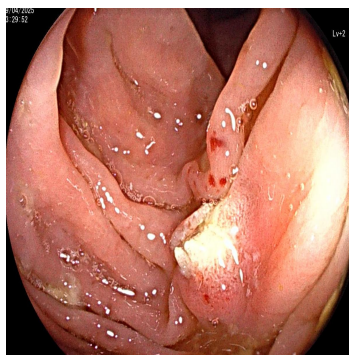

[5]



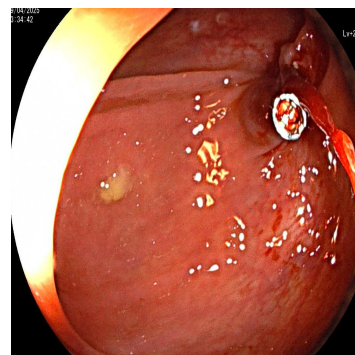

[6]



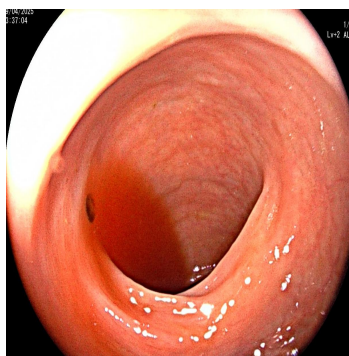

[7]



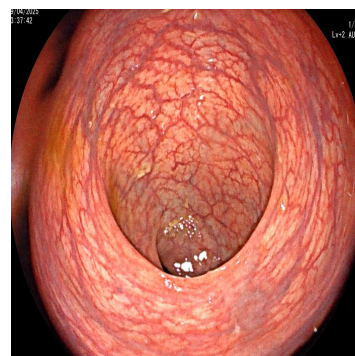

[8]

Signature _____ พญ.ขวัญชนก จ้อยสำเภา

Reported by EndoCAPTURE