



โรงพยาบาลสังขะ

700 ถนนสารคาม ตำบลสังขะ อำเภอสังขะ จังหวัดสุรินทร์ 32150

HN : 000043115

Name : นายสมนุษ ตุ่มนาค

Gender : ชาย

Age : 66 ปี

Operation Date : 19-04-2568 (14:31:12)

โครงการคัดกรองมะเร็งลำไส้ (Colonoscopy Screening)

Screening Report (Colonoscopy)

ENDOSCOPIST

พญ.พัชรียา ปุณฺณสินการ

ASSISTANTS

N/A

ATTENDENT

PATIENT IN: 14:31:12

OPERATION TIME : 14:31:12 - 14:57:39 (26 Minutes)

WITHDRAWAL TIME : 14:57:37 - 14:57:39 (0 Minutes)

INSERTION TIME : 14:31:12 - 14:57:37 (26 Minutes)

PLACE : Station02

ENDOSCOPE USED : medica SN 00000 [medica]

BRIEF HISTORY :

INDICATION : CRC screening

ANESTHESIA : IV sedation

MEDICATION : N/A

BOWEL PREPARATION : Fair PEG

TECHNIQUE : None

FINDINGS:

Anal canal:

Normal

Rectum:

pedunculated polyp at 5 cm from AV

Sigmoid Colon:

diverticulum

Descending Colon:

Normal

Splenic flexure:

Normal

Transverse Colon:

sessile polyp at 60 cm from AV

Hepatic flexure:

Normal

Ascending Colon:

sessile polyp at 90 cm from AV

Appendiceal Orifice:

Normal

Cecum:

Normal

Terminal ileum:

Normal

POST-DIAGNOSTIC

K635 Colonic polyp

K573 Diverticulitis/Diverticulosis/Diverticulum

hot snare polypectomy with 2 endoclips was

done at 5 cm from AV

cold snare polypectomy was done at 60, 90 cm

from AV

PROCEDURE

4542 Polypectomy

Hemoclip 2 pcs.

COMPLICATION : Bleeding

ESTIMATED BLOOD LOSS : N/A

BLOOD TRANSFUSION : N/A

PLAN : N/A



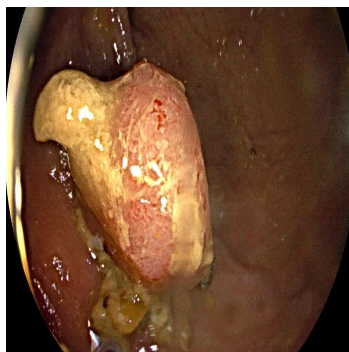

[1]Rectum



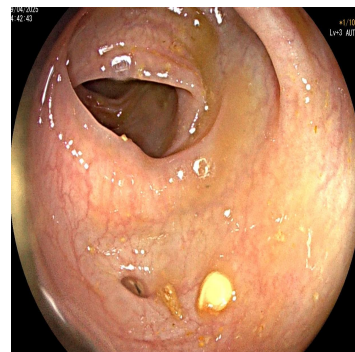

[2]Sigmoid Colon



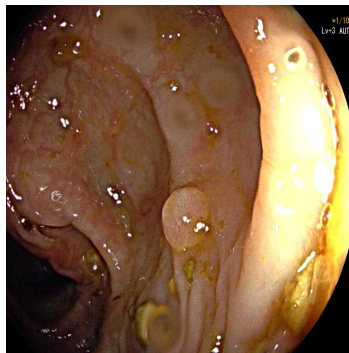

[3]Ascending Colon



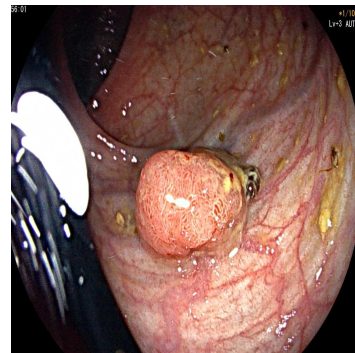

[4]Rectum



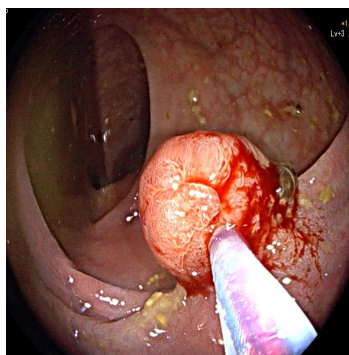

[5]Rectum



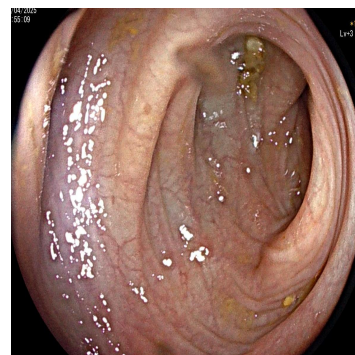

[6]Sigmoid Colon



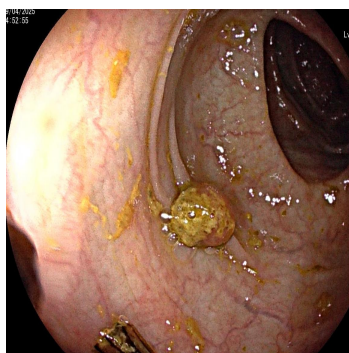

[7]Descending Colon



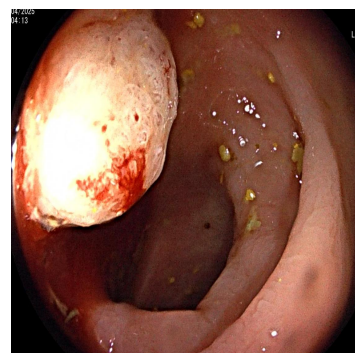

[8]Rectum

Signature

WCT

พญ.พัชรียา ปุณฺณสินการ

Reported by EndoCAPTURE