



โรงพยาบาลสังขะ

700 ถนนสารคาม ตำบลสังขะ อำเภอสังขะ จังหวัดสุรินทร์ 32150

HN : 000048907

Name : นางมวย วัฒนพรมมา

Gender : ชาย

Age : 60 ปี

Operation Date : 20-04-2568 (14:03:14)

โครงการคัดกรองมะเร็งลำไส้ (Colonoscopy Screening)
Screening Report (Colonoscopy)

ENDOSCOPIST

พญ.พัชรียา ปุณฺณสินการ

ASSISTANTS

N/A

ATTENDENT

PATIENT IN: 14:03:14

OPERATION TIME : 14:03:14 - 14:10:11 (6 Minutes)

WITHDRAWAL TIME :

INSERTION TIME :

PLACE : Station02

ENDOSCOPE USED : medica SN 00000 [medica]

BRIEF HISTORY :

INDICATION : CRC screening

ANESTHESIA : IV sedation

MEDICATION : N/A

BOWEL PREPARATION : Good PEG

TECHNIQUE : None

FINDINGS:

Anal canal:	internal hemorrhoid grade 1
Rectum:	Normal
Sigmoid Colon:	Normal
Descending Colon:	Normal
Splenic flexure:	Normal
Transverse Colon:	Normal
Hepatic flexure:	Normal
Ascending Colon:	Normal
Appendiceal Orifice:	Normal
Cecum:	Normal
Terminal ileum:	Normal

POST-DIAGNOSTIC

I842 Internal hemorrhoids without complication

PROCEDURE

4523 Colonoscopy

COMPLICATION : No Immediate Complication

ESTIMATED BLOOD LOSS : N/A

BLOOD TRANSFUSION : N/A

PLAN : N/A



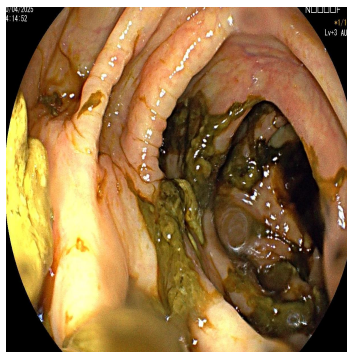

[1]



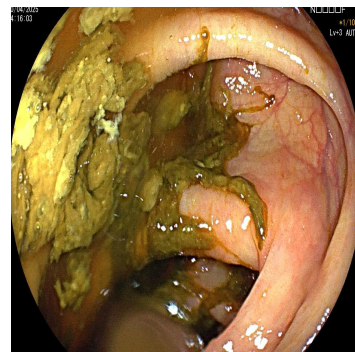

[2]



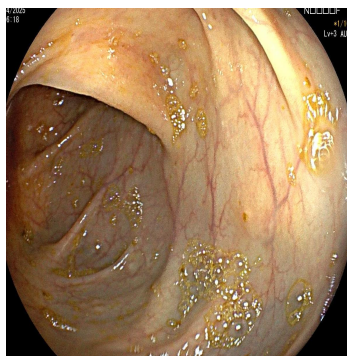

[3]



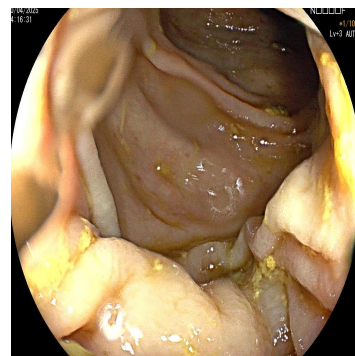

[4]



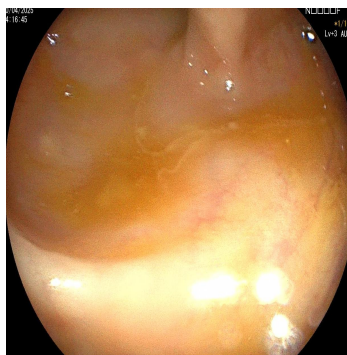

[5]



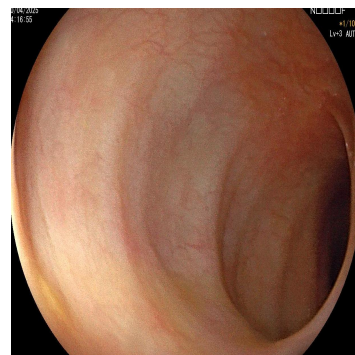

[6]



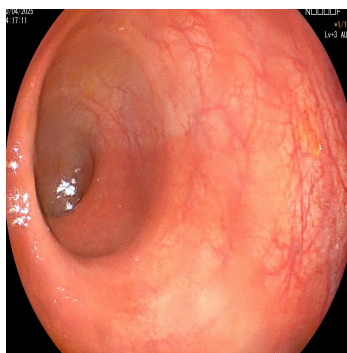

[7]



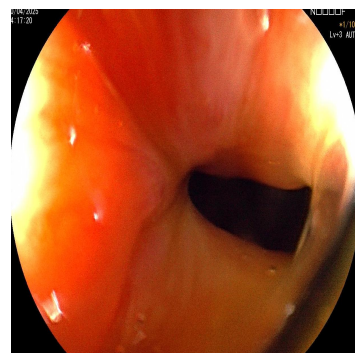

[8]

Signature _____ พญ.พัชรียา ปุณฺณสินการ

Reported by EndoCAPTURE