



โรงพยาบาลสังขะ

700 ถนนสารคาม ตำบลสังขะ อำเภอสังขะ จังหวัดสุรินทร์ 32150

HN : 000061231

Name : นางบุญยืน ชันเงิน

Gender : หญิง

Age : 57 ปี

Operation Date : 19-04-2568 (10:25:38)

โครงการคัดกรองมะเร็งลำไส้ (Colonoscopy Screening) Screening Report (Colonoscopy)

ENDOSCOPIST

พญ.ภูมิรัตน์ คำวิจิตร

ASSISTANTS

N/A

ATTENDENT

PATIENT IN: 10:21:51

OPERATION TIME : 10:25:38 - 10:42:03 (16 Minutes)

WITHDRAWAL TIME : 10:41:43 - 10:42:03 (0 Minutes)

INSERTION TIME : 10:25:38 - 10:41:43 (16 Minutes)

PLACE :

ENDOSCOPE USED : medica SN 00000 [medica]

BRIEF HISTORY :

INDICATION : CRC screening

ANESTHESIA : None Anesthesia

MEDICATION : N/A

BOWEL PREPARATION : Excellent

TECHNIQUE : None

FINDINGS:

Anal canal:	Normal
Rectum:	Normal
Sigmoid Colon:	Normal
Descending Colon:	Normal
Splenic flexure:	Normal
Transverse Colon:	Normal
Hepatic flexure:	Normal
Ascending Colon:	Normal
Appendiceal Orifice:	Normal
Cecum:	Normal
Terminal ileum:	Normal

POST-DIAGNOSTIC

Normal Colonoscopy

PROCEDURE

4523 Colonoscopy

COMPLICATION : None Complication

ESTIMATED BLOOD LOSS : N/A

BLOOD TRANSFUSION : N/A

PLAN : N/A



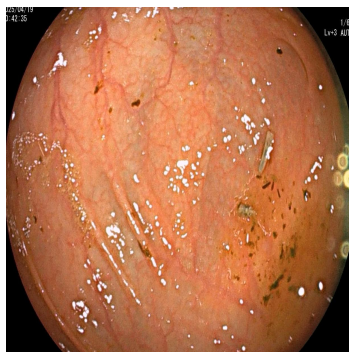

[1]Cecum



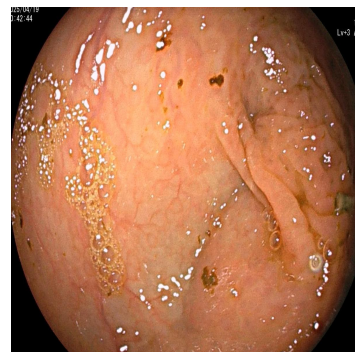

[2]Appendiceal Orifice



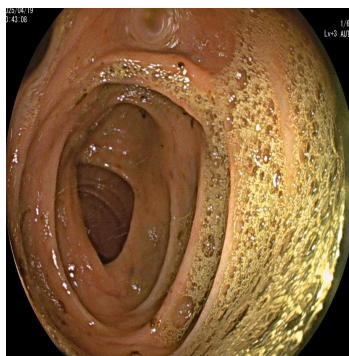

[3]Transverse Colon



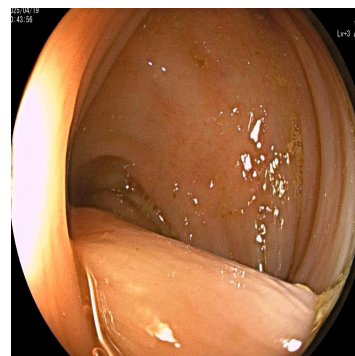

[4]Sigmoid Colon



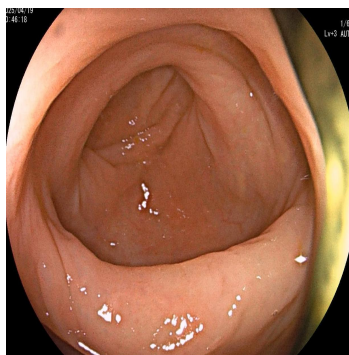

[5]Sigmoid Colon



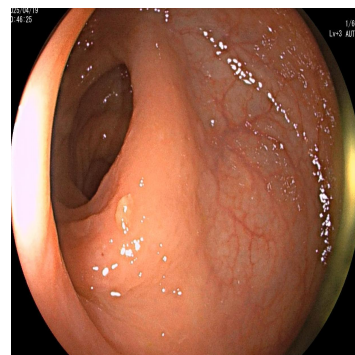

[6]Rectum

Signature _____ พญ.ภูมิรัตน์ คำวิจิตร

Reported by EndoCAPTURE