



โรงพยาบาลสังขะ

700 ถนนสารคาม ตำบลสังขะ อำเภอสังขะ จังหวัดสุรินทร์ 32150

HN : 000063189

Name : น.ส.ปลิว ทองอัม

Gender : หญิง

Age : 59 ปี

Operation Date : 19-04-2568 (10:18:54)

โครงการคัดกรองมะเร็งลำไส้ (Colonoscopy Screening) Screening Report (Colonoscopy)

ENDOSCOPIST

พญ.พัชรียา ปุณฺณสันถาร

ASSISTANTS

N/A

ATTENDENT

PATIENT IN: 10:18:54

OPERATION TIME : 10:18:54 - 10:34:09 (15 Minutes)

WITHDRAWAL TIME : 10:34:06 - 10:34:09 (0 Minutes)

INSERTION TIME : 10:18:54 - 10:34:06 (15 Minutes)

PLACE : Station02

ENDOSCOPE USED : medica SN 00000 [medica]

BRIEF HISTORY :

INDICATION : CRC screening

ANESTHESIA : IV sedation

MEDICATION : N/A

BOWEL PREPARATION : Fair PEG

TECHNIQUE : None

FINDINGS:

Anal canal:	erythematous mucosa
Rectum:	Normal
Sigmoid Colon:	Normal
Descending Colon:	Normal
Splenic flexure:	Normal
Transverse Colon:	erythematous mucosa at transvers colon 5 cm in length
Hepatic flexure:	Normal
Ascending Colon:	Normal
Appendiceal Orifice:	Normal
Cecum:	Normal
Terminal ileum:	Normal

POST-DIAGNOSTIC

K529 Colitis

PROCEDURE

4525 Biopsy

biopsy was done at 50 cm from AV

COMPLICATION : No Immediate Complication

ESTIMATED BLOOD LOSS : N/A

BLOOD TRANSFUSION : N/A

PLAN : N/A



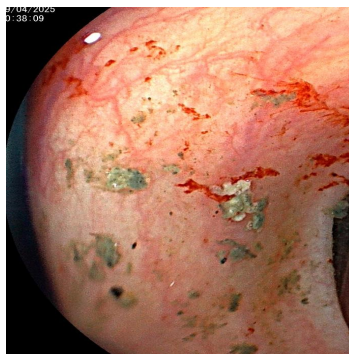

[1]



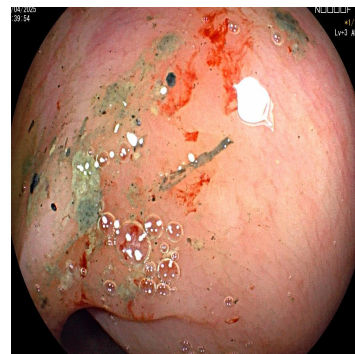

[2]



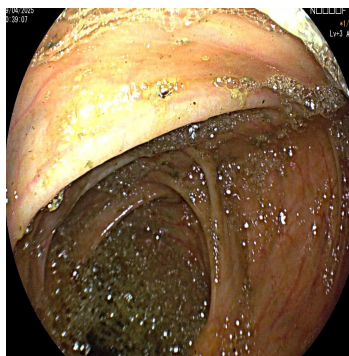

[3]



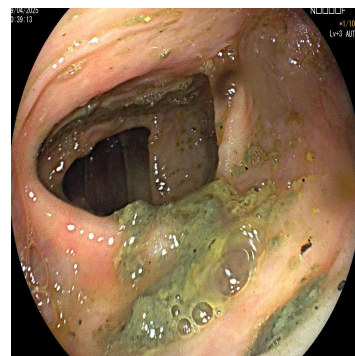

[4]



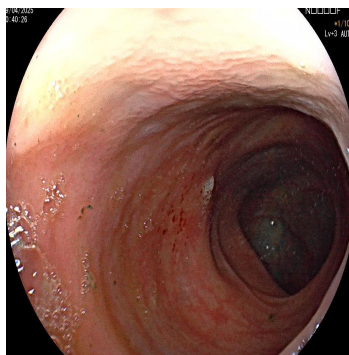

[5]



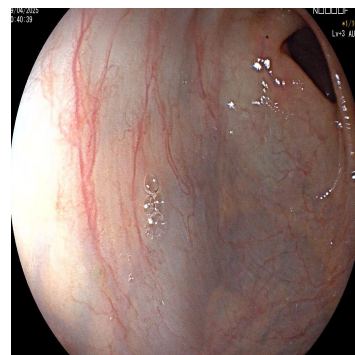

[6]



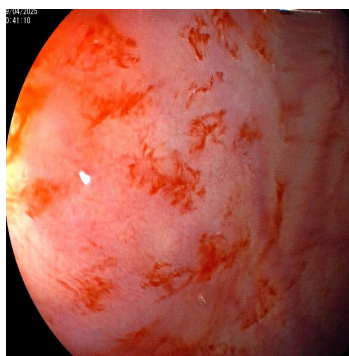

[7]



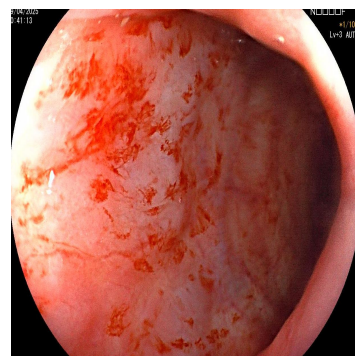

[8]

Signature

WST

พญ.พัชรียา ปุณฺณสันถาร

Reported by EndoCAPTURE