



โรงพยาบาลสังขะ

700 ถนนสารณ ตำบลสังขะ อำเภอสังขะ จังหวัดสุรินทร์ 32150

HN : 000065296

Name : นายประสิทธิ์ โพธิ์หอม

Gender : ชาย

Age : 63 ปี

Operation Date : 19-04-2568 (14:03:16)

โครงการคัดกรองมะเร็งลำไส้ (Colonoscopy Screening) Screening Report (Colonoscopy)

ENDOSCOPIST

พญ.ขวัญชนก จ้อยสำเภา

ASSISTANTS

N/A

ATTENDENT

PATIENT IN: 14:03:16

OPERATION TIME : 14:03:16 - 14:19:20 (16 Minutes)

WITHDRAWAL TIME :

INSERTION TIME :

PLACE : Station 1

ENDOSCOPE USED : medica SN 00000 [medica]

BRIEF HISTORY :

INDICATION : Fit Positive

ANESTHESIA : N/A

MEDICATION : N/A

BOWEL PREPARATION : Good

TECHNIQUE : None

FINDINGS:

Anal canal:	Normal
Rectum:	Normal
Sigmoid Colon:	Normal
Descending Colon:	Normal
Splenic flexure:	Normal
Transverse Colon:	polyp 0.3 cm -> polypectomy
Hepatic flexure:	Normal
Ascending Colon:	diverticulosis
Appendiceal Orifice:	Normal
Cecum:	diverticulosis
Terminal ileum:	N/A

POST-DIAGNOSTIC

K635 Colonic polyp

PROCEDURE

4523 Colonoscopy

4542 Polypectomy

COMPLICATION : No Immediate Complication

ESTIMATED BLOOD LOSS : N/A

BLOOD TRANSFUSION : N/A

PLAN : N/A



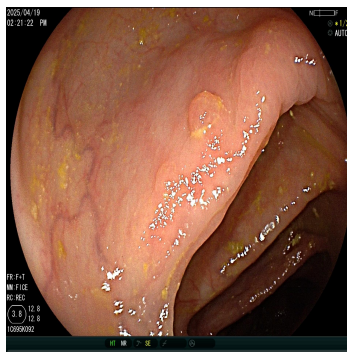

[1]



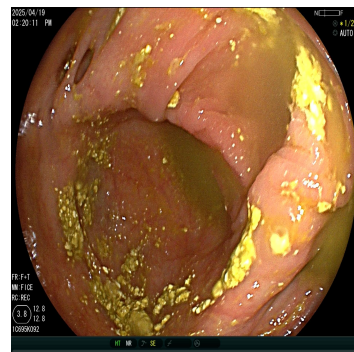

[2]



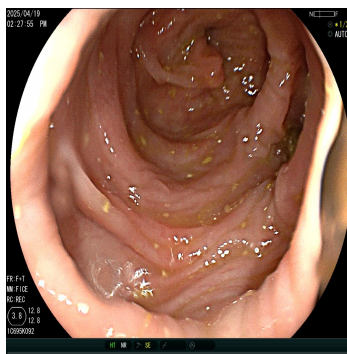

[3]



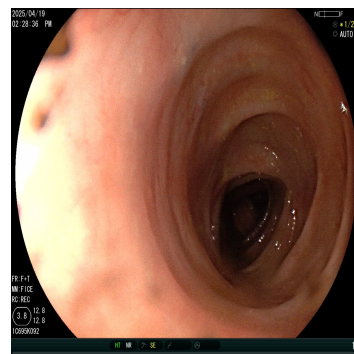

[4]



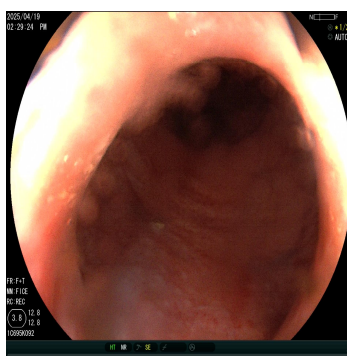

[5]

Signature _____ พญ.ขวัญชนก จ้อยสำเภา

Reported by EndoCAPTURE