



โรงพยาบาลสังขะ

700 ถนนสารณ ตำบลสังขะ อำเภอสังขะ จังหวัดสุรินทร์ 32150

HN : 000065296

Name : นายประสิทธิ์ โพธิ์หอม

Gender : ชาย

Age : 63 ปี

Operation Date : 19-04-2568 (14:03:16)

โครงการคัดกรองมะเร็งลำไส้ (Colonoscopy Screening)
Screening Report (Colonoscopy)

ENDOSCOPIST

พญ.ขวัญชนก จ้อยสำเภา

ASSISTANTS

N/A

ATTENDENT

PATIENT IN: 14:03:16

OPERATION TIME : 14:03:16 - 14:19:20 (16 Minutes)

WITHDRAWAL TIME :

INSERTION TIME :

PLACE : Station 1

ENDOSCOPE USED : medica SN 00000 [medica]

BRIEF HISTORY :

INDICATION : Fit Positive

ANESTHESIA : N/A

MEDICATION : N/A

BOWEL PREPARATION : Good

TECHNIQUE : None

FINDINGS:

Anal canal:

Normal

Rectum:

Normal

Sigmoid Colon:

Normal

Descending Colon:

Normal

Splenic flexure:

Normal

Transverse Colon:

polyp 0.3 cm ->
polypectomy

Hepatic flexure:

Normal

Ascending Colon:

diverticulosis

Appendiceal Orifice:

Normal

Cecum:

diverticulosis

Terminal ileum:

N/A

POST-DIAGNOSTIC

K635 Colonic polyp

PROCEDURE

4523 Colonoscopy

4542 Polypectomy

COMPLICATION : No Immediate Complication

ESTIMATED BLOOD LOSS : N/A

BLOOD TRANSFUSION : N/A

PLAN : N/A



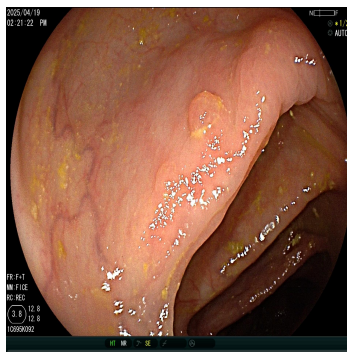

[1]



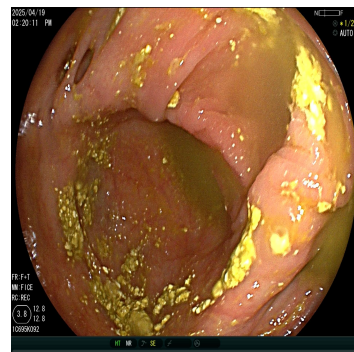

[2]



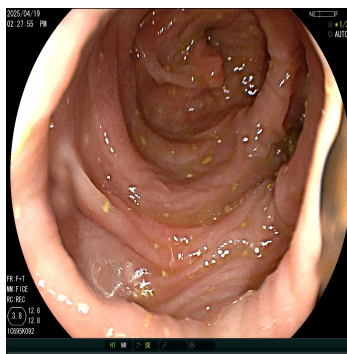

[3]



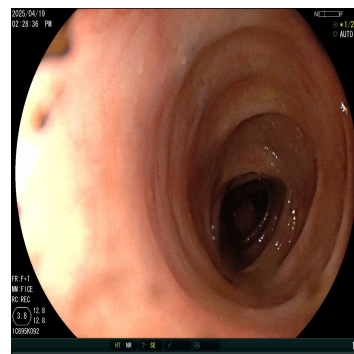

[4]



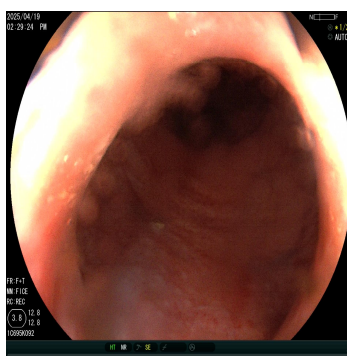

[5]

Signature

พญ.ขวัญชนก

พญ.ขวัญชนก จ้อยสำเภา

Reported by EndoCAPTURE