



โรงพยาบาลสังขะ

700 ถนนสารคาม ตำบลสังขะ อำเภอสังขะ จังหวัดสุรินทร์ 32150

HN : 000075159

Name : นางสาวสุนย์ ไข่มุกข์

Gender : หญิง

Age : 67 ปี

Operation Date : 19-04-2568 (15:03:18)

โครงการคัดกรองมะเร็งลำไส้ (Colonoscopy Screening)

Screening Report (Colonoscopy)

ENDOSCOPIST

พญ.ขวัญชนก จ้อยสำเภา

ASSISTANTS

N/A

ATTENDENT

PATIENT IN: 15:03:18

OPERATION TIME : 15:03:18 - 15:39:13 (35 Minutes)

WITHDRAWAL TIME : 15:39:11 - 15:39:13 (0 Minutes)

INSERTION TIME : 15:03:18 - 15:39:11 (35 Minutes)

PLACE : Station02

ENDOSCOPE USED : medica SN 00000 [medica]

BRIEF HISTORY :

INDICATION : Fit Positive

ANESTHESIA : N/A

MEDICATION : N/A

BOWEL PREPARATION : Good

TECHNIQUE : None

FINDINGS:

Anal canal:

Normal

Rectum:

multiple small polyp bx

Sigmoid Colon:

polyp0.3 cm -> polypectomy

Descending Colon:

Normal

Splenic flexure:

Normal

Transverse Colon:

Normal

Hepatic flexure:

small polyp -> polypectomy

Ascending Colon:

Normal

Appendiceal Orifice:

Normal

Cecum:

Normal

Terminal ileum:

N/A

POST-DIAGNOSTIC

K621 Rectal polyp

K635 Colonic polyp

PROCEDURE

4523 Colonoscopy

4542 Polypectomy

4525 Biopsy

COMPLICATION : No Immediate Complication

ESTIMATED BLOOD LOSS : N/A

BLOOD TRANSFUSION : N/A

PLAN : N/A



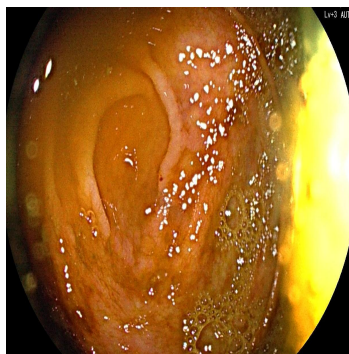

[1]



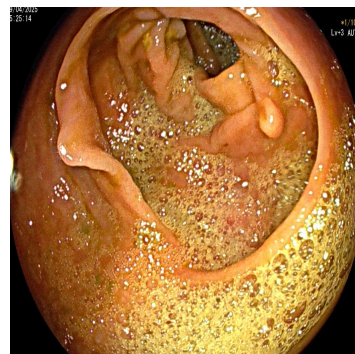

[2]



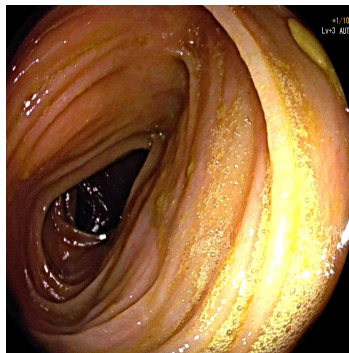

[3]



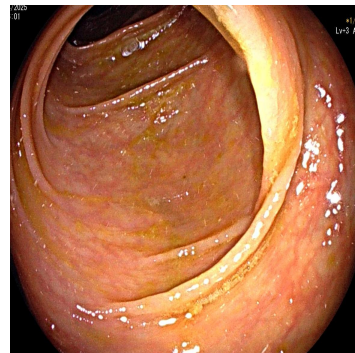

[4]



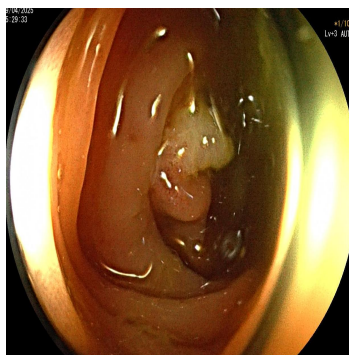

[5]Sigmoid Colon polyp0.3 cm at 30 cm from AV



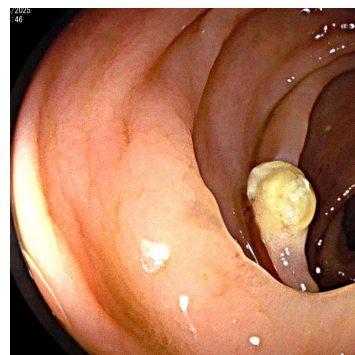

[6]



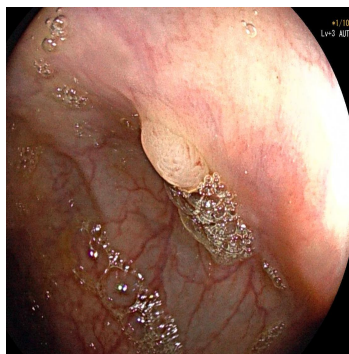

[7]Sigmoid Colon polyp at 20 cm from AV



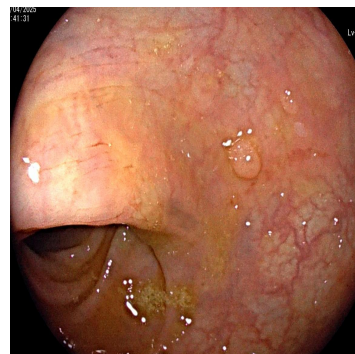

[8]polyp at 15 cm from AV

Signature

พญ.ขวัญชนก จ้อยสำเภา

Reported by EndoCAPTURE