



โรงพยาบาลสังขะ

700 ถนนสารน ตำบลสังขะ อำเภอสังขะ จังหวัดสุรินทร์ 32150

HN : 000091168

Name : นางจันทร์เพ็ญ มีศรี

Gender : หญิง

Age : 56 ปี

Operation Date : 20-04-2568 (10:26:35)

โครงการคัดกรองมะเร็งลำไส้ (Colonoscopy Screening)

Screening Report (Colonoscopy)

ENDOSCOPIST

พญ.เขมิสร ฤกษ์สุดแสน

ASSISTANTS

N/A

ATTENDENT

PATIENT IN: 10:21:42

OPERATION TIME : 10:26:35 - 10:54:27 (27 Minutes)

WITHDRAWAL TIME :

INSERTION TIME :

PLACE : Station 1

ENDOSCOPE USED : medica SN 00000 [medica]

BRIEF HISTORY : FIT test +

INDICATION : Fit Positive

ANESTHESIA : TIVA

MEDICATION : N/A

PRE-DIAGNOSTIC :

BOWEL PREPARATION : Good

TECHNIQUE : None

FINDINGS:

Anal canal:

Normal

Rectum:

sessile polyp 0.3cm at 20cm from AV s/p polypectomy with cold snare

Sigmoid Colon:

sessile polyp 0.5cm at 50cm from AV s/p polypectomy with hot snare with hemoclip*2

Descending Colon:

Normal

Splenic flexure:

Normal

Transverse Colon:

Normal

Hepatic flexure:

Normal

Ascending Colon:

sessile polyp 0.3cm at ascending colon s/p polypectomy with cold snare

Appendiceal Orifice:

Normal

Cecum:

Normal

Terminal ileum:

N/A

POST-DIAGNOSTIC

K635 Colonic polyp

PROCEDURE

4523 Colonoscopy

4542 Polypectomy

Hemoclip 2 pcs.

SPECIMEN : polyp 2 Bottle

COMPLICATION : No Immediate Complication

ESTIMATED BLOOD LOSS : N/A

BLOOD FUSION : N/A

PLAN : N/A



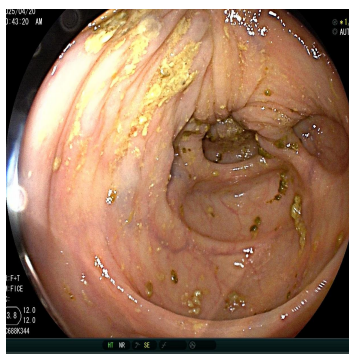

[1]Cecum



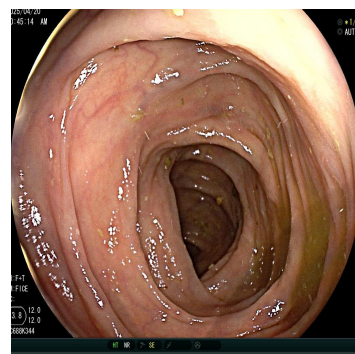

[2]



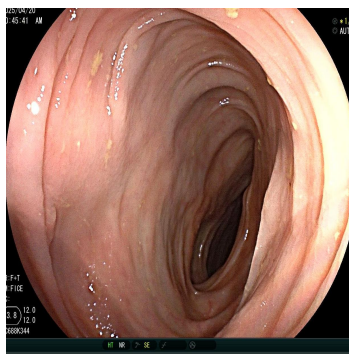

[3]



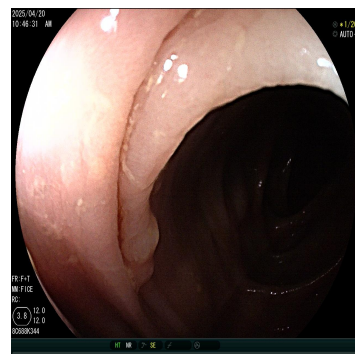

[4]sessile polyp 0.3cm at ascending colon



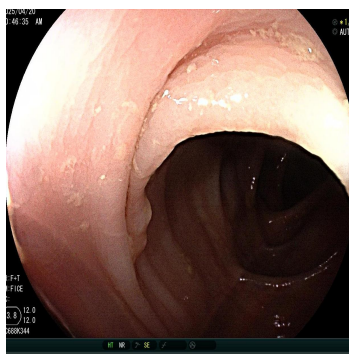

[5]



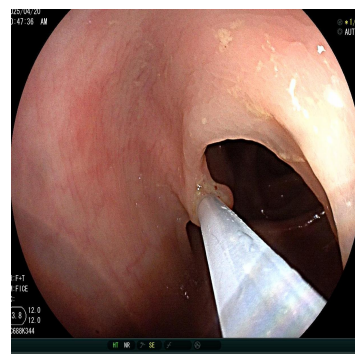

[6]



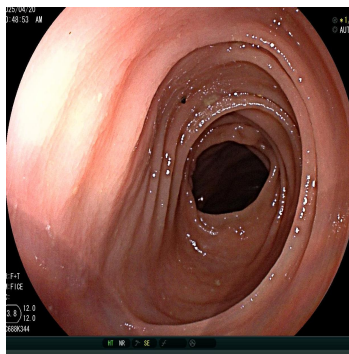

[7]



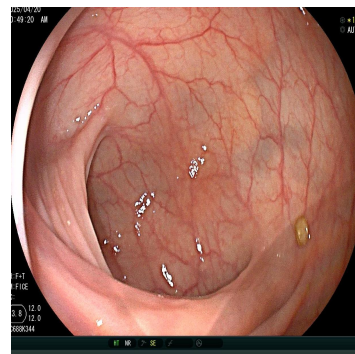

[8]

Signature

พญ.เขมิสร ฤกษ์สุดแสน

Reported by EndoCAPTURE



โรงพยาบาลสังขะ

700 ถนนสารคาม ตำบลสังขะ อำเภอสังขะ จังหวัดสุรินทร์ 32150

HN : 000091168

Name : นางจันทร์เพ็ญ มีศรี

Gender : หญิง

Age : 56 ปี

Operation Date : 20-04-2568 (10:26:35)

โครงการคัดกรองมะเร็งลำไส้ (Colonoscopy Screening)
Screening Report (Colonoscopy)



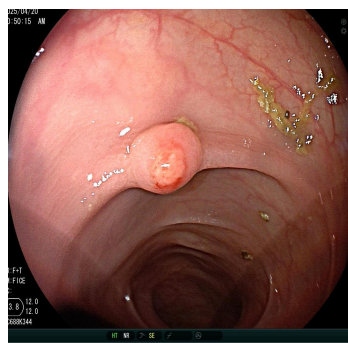

[9] sessile polyp 0.5cm at 50cm from AV



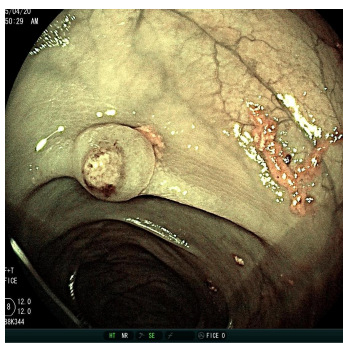

[10]



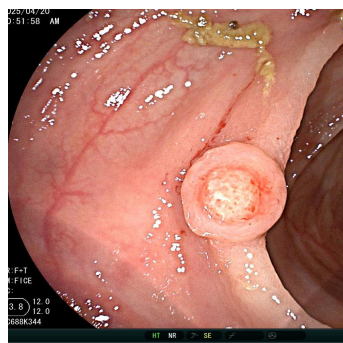

[11]



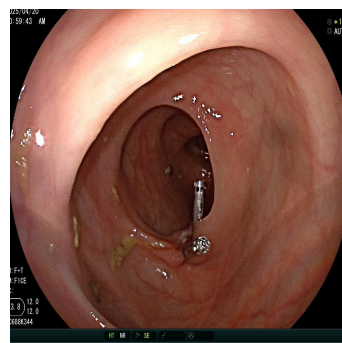

[12]



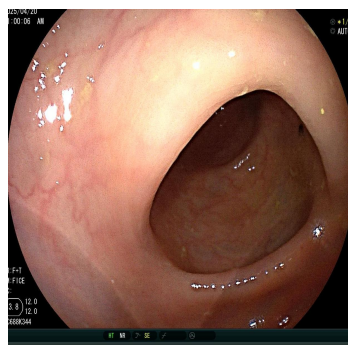

[13]



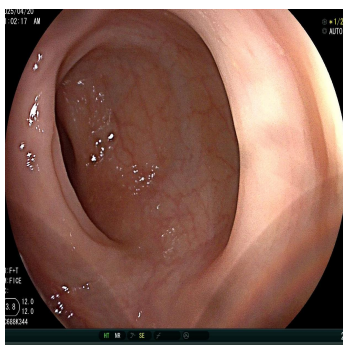

[14]



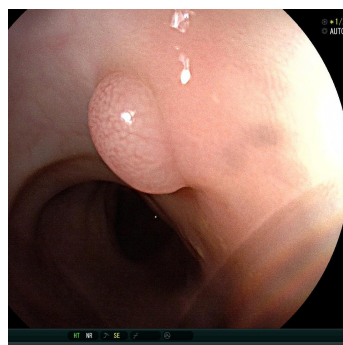

[15] sessile polyp 0.3cm at 20cm from AV



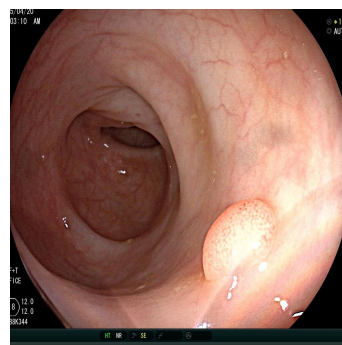

[16]



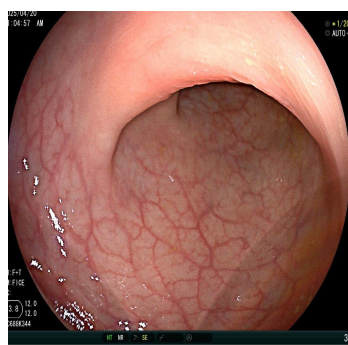

[17]

Signature

พญ.เขมิสร ฤกษ์สุแดน

Reported by EndoCAPTURE