



โรงพยาบาลสังขะ

700 ถนนสารคาม ตำบลสังขะ อำเภอสังขะ จังหวัดสุรินทร์ 32150

HN : 000098307

Name : นางนิง บุญเอก

Gender : หญิง

Age : 51 ปี

Operation Date : 20-04-2568 (11:31:06)

โครงการคัดกรองมะเร็งลำไส้ (Colonoscopy Screening)

Screening Report (Colonoscopy)

ENDOSCOPIST

นพ.ภาพพงษ์ ประดับสุข

ASSISTANTS

N/A

ATTENDENT

PATIENT IN: 11:28:28

OPERATION TIME : 11:31:06 - 11:40:36 (9 Minutes)

WITHDRAWAL TIME :

INSERTION TIME :

PLACE :

ENDOSCOPE USED : medica SN 00000 [medica]

BRIEF HISTORY : fit test +ve

INDICATION : Fit Positive

ANESTHESIA : N/A

MEDICATION : N/A

PRE-DIAGNOSTIC :

BOWEL PREPARATION : None

TECHNIQUE : None

FINDINGS:

Anal canal:

Normal

Rectum:

Normal

Sigmoid Colon:

Normal

Descending Colon:

Normal

Splenic flexure:

Normal

Transverse Colon:

Normal

Hepatic flexure:

Normal

Ascending Colon:

Normal

Appendiceal Orifice:

Normal

Cecum:

colitis

Terminal ileum:

Normal

POST-DIAGNOSTIC

K529 Colitis

PROCEDURE

4523 Colonoscopy

oral ATB x 10 day

COMPLICATION : None Complication

ESTIMATED BLOOD LOSS : N/A

BLOOD TRANSFUSION : N/A

PLAN : N/A



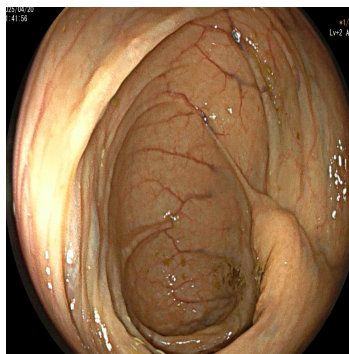

[1]



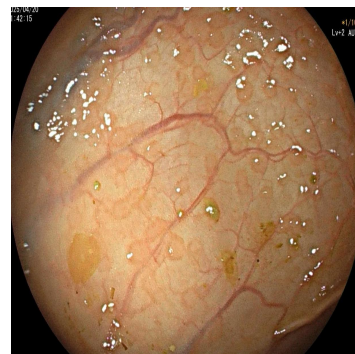

[2]



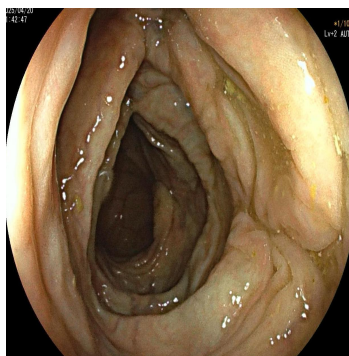

[3]



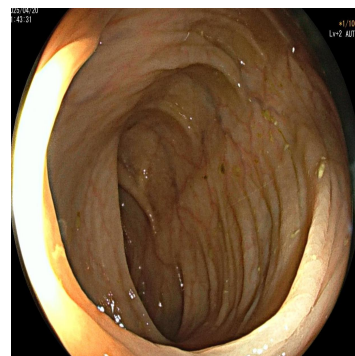

[4]



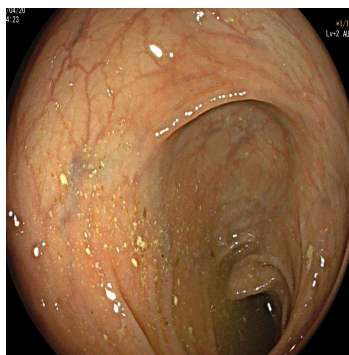

[5]



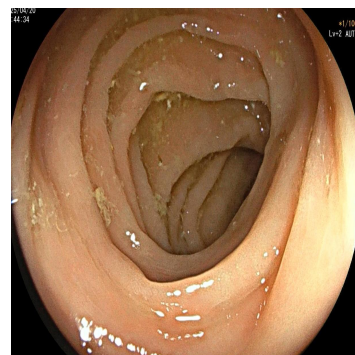

[6]



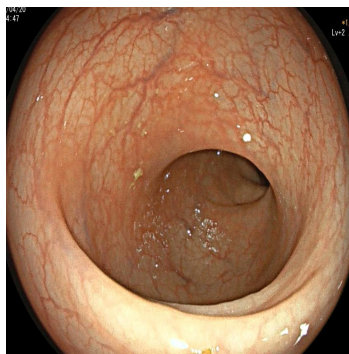

[7]



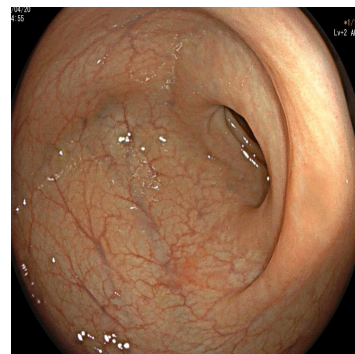

[8]

Signature _____ นพ.ภาพพงษ์ ประดับสุข

Reported by EndoCAPTURE