



โรงพยาบาลสังขะ

700 ถนนสารคาม ตำบลสังขะ อำเภอสังขะ จังหวัดสุรินทร์ 32150

HN : 000108786

Name : น.ส.อัจฉรา วิเศษชาติ

Gender : หญิง

Age : 50 ปี

Operation Date : 19-04-2568 (15:56:41)

โครงการคัดกรองมะเร็งลำไส้ (Colonoscopy Screening)

Screening Report (Colonoscopy)

ENDOSCOPIST

พญ.พัชรียา ปุญสันถาร

ASSISTANTS

N/A

ATTENDENT

PATIENT IN: 15:56:41

OPERATION TIME : 15:56:41 - 16:03:37 (6 Minutes)

WITHDRAWAL TIME : 16:03:35 - 16:03:37 (0 Minutes)

INSERTION TIME : 15:56:41 - 16:03:35 (6 Minutes)

PLACE : Station02

ENDOSCOPE USED : medica SN 00000 [medica]

BRIEF HISTORY :

INDICATION : CRC screening

ANESTHESIA : IV sedation

MEDICATION : N/A

BOWEL PREPARATION : Fair PEG

TECHNIQUE : None

FINDINGS:

Anal canal: Internal hemorrhoid grade 1
Rectum: Normal
Sigmoid Colon: Normal
Descending Colon: Normal
Splenic flexure: Normal
Transverse Colon: Normal
Hepatic flexure: Normal
Ascending Colon: Normal
Appendiceal Orifice: Normal
Cecum: Normal
Terminal ileum: Normal

POST-DIAGNOSTIC

Internal hemorrhoids without complication grade 1

PROCEDURE

4523 Colonoscopy

COMPLICATION : No Immediate Complication

ESTIMATED BLOOD LOSS : N/A

BLOOD TRANSFUSION : N/A

PLAN : N/A



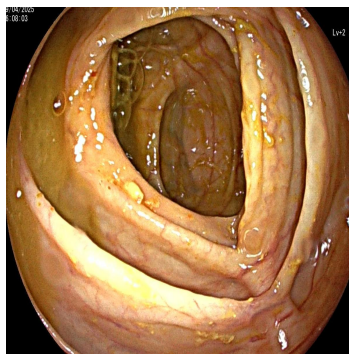

[1]



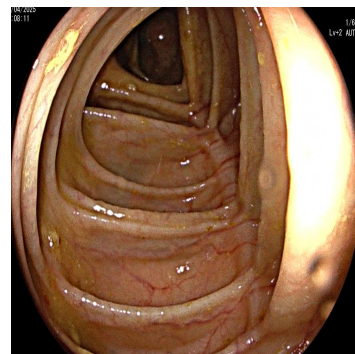

[2]



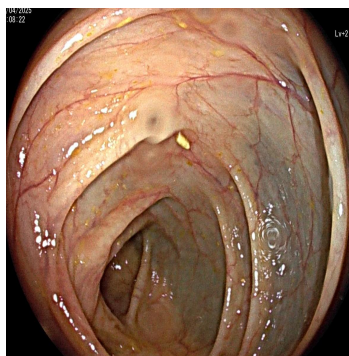

[3]



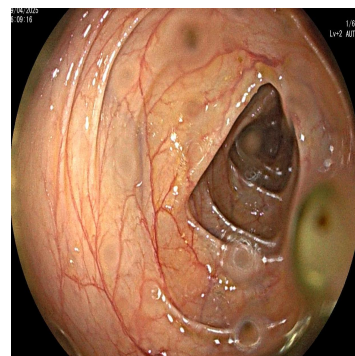

[4]



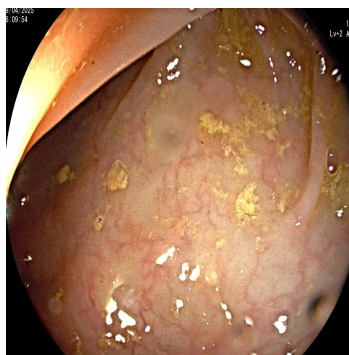

[5]



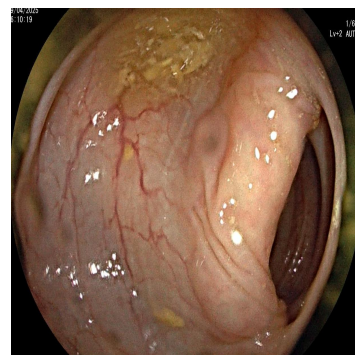

[6]



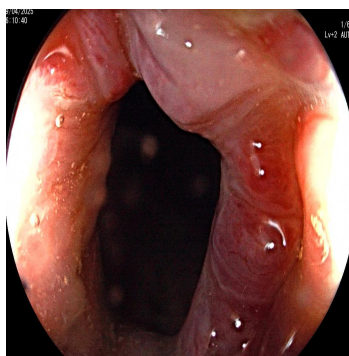

[7]

Signature

WRT

พญ.พัชรียา ปุญสันถาร

Reported by EndoCAPTURE