



โรงพยาบาลสังขะ

700 ถนนสารคาม ตำบลสังขะ อำเภอสังขะ จังหวัดสุรินทร์ 32150

HN : 000112018

Name : นางสาววาฬ พุ่มพวง

Gender : หญิง

Age : 57 ปี

Operation Date : 20-04-2568 (09:53:18)

โครงการคัดกรองมะเร็งลำไส้ (Colonoscopy Screening)

Screening Report (Colonoscopy)

ENDOSCOPIST

พญ.พัชรียา บุญสันถาร

ASSISTANTS

N/A

ATTENDENT

PATIENT IN: 09:53:18

OPERATION TIME : 09:53:18 - 10:22:20 (29 Minutes)

WITHDRAWAL TIME : 10:22:18 - 10:22:20 (0 Minutes)

INSERTION TIME : 09:53:18 - 10:22:18 (29 Minutes)

PLACE : Station02

ENDOSCOPE USED : medica SN 00000 [medica]

BRIEF HISTORY :

INDICATION : CRC screening

ANESTHESIA : IV sedation

MEDICATION : N/A

BOWEL PREPARATION : Good PEG

TECHNIQUE : None

FINDINGS:

Anal canal: Normal

Rectum: Normal

Sigmoid Colon: 1 pedunculated polyp at 40 cm , 1 sessile polyp at 30 cm from AV

Descending Colon: Normal

Splenic flexure: Normal

Transverse Colon: Normal

Hepatic flexure: Normal

Ascending Colon: Normal

Appendiceal Orifice: Normal

Cecum: Normal

Terminal ileum: Normal

POST-DIAGNOSTIC

K635 Colonic polyp

PROCEDURE

4542 Polypectomy

Hemoclip 1 pcs.hop hot snare polypectomy with 1 endoclip

COMPLICATION : None Complication

ESTIMATED BLOOD LOSS : N/A

BLOOD TRANSFUSION : N/A

PLAN : N/A



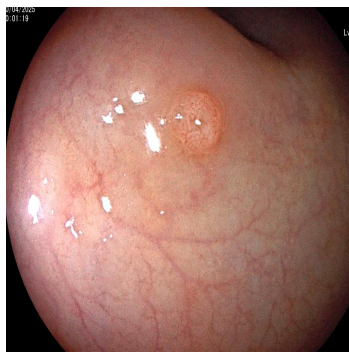

[1] Sigmoid Colon
30 cm from Av



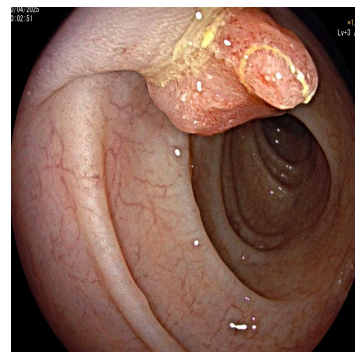

[2] Sigmoid Colon
40 cm from AV



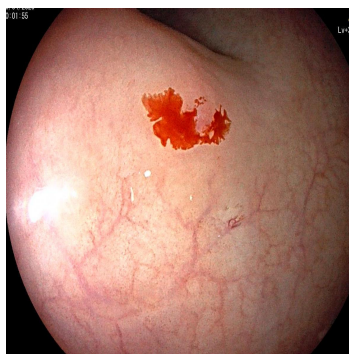

[3]



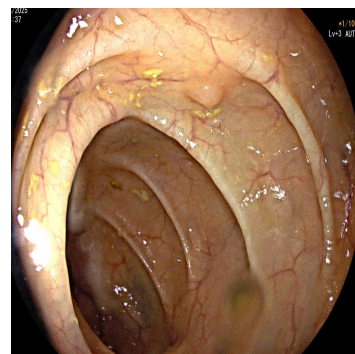

[4]



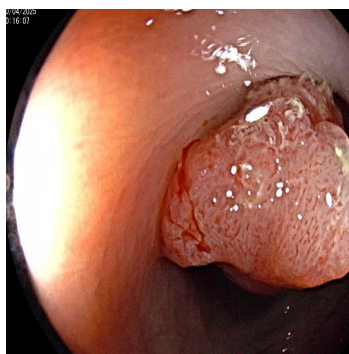

[5]



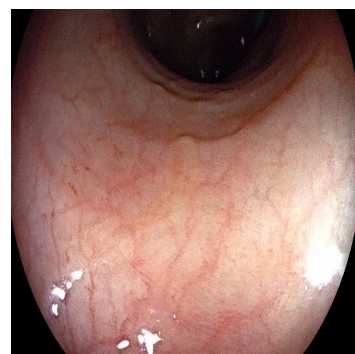

[6]

Signature

WST

พญ.พัชรียา บุญสันถาร

Reported by EndoCAPTURE