



โรงพยาบาลสังขะ

700 ถนนสารณ ตำบลสังขะ อำเภอสังขะ จังหวัดสุรินทร์ 32150

HN : 000113107

Name : นายถวิล ศรีวิลาศ

Gender : ชาย

Age : 60 ปี

Operation Date : 19-04-2568 (10:47:46)

โครงการคัดกรองมะเร็งลำไส้ (Colonoscopy Screening) Screening Report (Colonoscopy)

ENDOSCOPIST

พญ.ภูมิรัตน์ คำวิจิตร

ASSISTANTS

N/A

ATTENDENT

PATIENT IN: 10:47:38

OPERATION TIME : 10:47:46 - 10:55:56 (8 Minutes)

WITHDRAWAL TIME : 10:55:44 - 10:55:56 (0 Minutes)

INSERTION TIME : 10:47:46 - 10:55:44 (7 Minutes)

PLACE :

ENDOSCOPE USED : medica SN 00000 [medica]

BRIEF HISTORY :

INDICATION : CRC screening

ANESTHESIA : IV sedation

MEDICATION : N/A

BOWEL PREPARATION : Fair

TECHNIQUE : None

FINDINGS:

Anal canal:	Normal
Rectum:	Normal
Sigmoid Colon:	Normal
Descending Colon:	Normal
Splenic flexure:	Normal
Transverse Colon:	Normal
Hepatic flexure:	Normal
Ascending Colon:	Normal
Appendiceal Orifice:	Normal
Cecum:	Normal
Terminal ileum:	Normal

POST-DIAGNOSTIC

Normal Colonoscopy

PROCEDURE

4523 Colonoscopy

COMPLICATION : None Complication

ESTIMATED BLOOD LOSS : N/A

BLOOD TRANSFUSION : N/A

PLAN : N/A



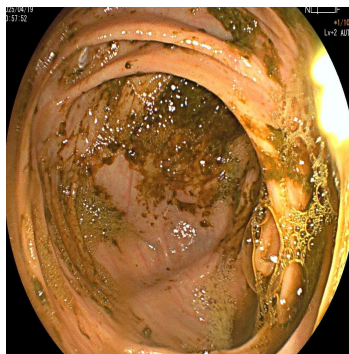

[1]Cecum



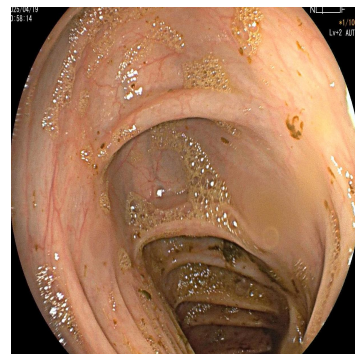

[2]Hepatic flexure



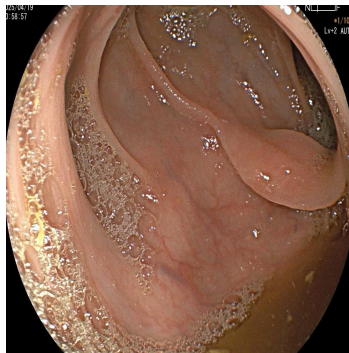

[3]Transverse Colon



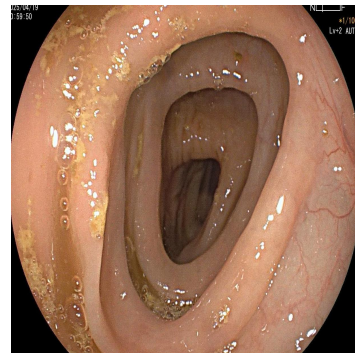

[4]Splenic flexure



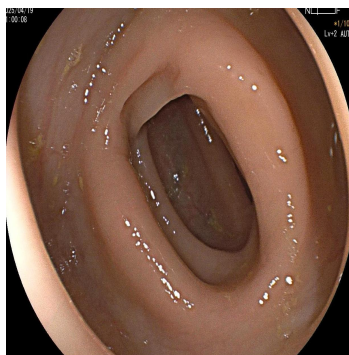

[5]Sigmoid Colon



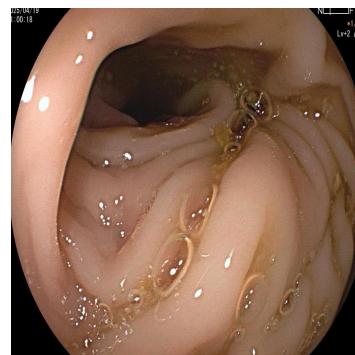

[6]Rectum



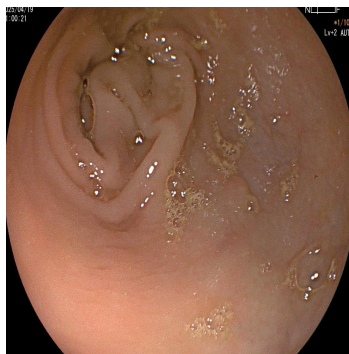

[7]Rectum

Signature

พญ.ภูมิรัตน์ คำวิจิตร

Reported by EndoCAPTURE