



โรงพยาบาลสังขะ

700 ถนนสารคาม ตำบลสังขะ อำเภอสังขะ จังหวัดสุรินทร์ 32150

HN : 000122720

Name : นางแดง แสงหาญ

Gender : ชาย

Age : 51 ปี

Operation Date : 19-04-2568 (14:18:32)

## โครงการคัดกรองมะเร็งลำไส้ (Colonoscopy Screening)

### Screening Report (Colonoscopy)

#### ENDOSCOPIST

พญ.พัชรียา ปุญฺณสินการ

#### ASSISTANTS

N/A

#### ATTENDENT

PATIENT IN: 14:18:32

OPERATION TIME : 14:18:32 - 14:27:32 ( 9 Minutes )

WITHDRAWAL TIME : 14:27:30 - 14:27:32 ( 0 Minutes )

INSERTION TIME : 14:18:32 - 14:27:30 ( 8 Minutes )

PLACE : Station02

ENDOSCOPE USED : medica SN 00000 [medica]

BRIEF HISTORY :

INDICATION : CRC screening

ANESTHESIA : IV sedation

MEDICATION : N/A

BOWEL PREPARATION : Fair PEG

TECHNIQUE : None

FINDINGS:

**Anal canal:** Internal hemorrhoid grade 1  
**Rectum:** Normal  
**Sigmoid Colon:** Normal  
**Descending Colon:** Normal  
**Splenic flexure:** Normal  
**Transverse Colon:** Normal  
**Hepatic flexure:** Normal  
**Ascending Colon:** Normal  
**Appendiceal Orifice:** Normal  
**Cecum:** Normal  
**Terminal ileum:** Normal

POST-DIAGNOSTIC

Internal hemorrhoid grade 1

PROCEDURE

4523 Colonoscopy

COMPLICATION : No Immediate Complication

ESTIMATED BLOOD LOSS : N/A

BLOOD TRANSFUSION : N/A

PLAN : N/A



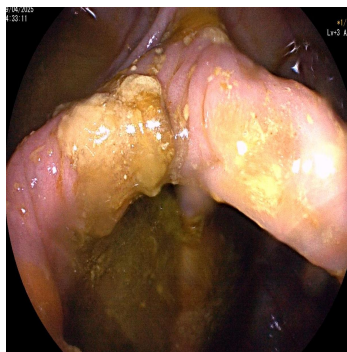

[1]



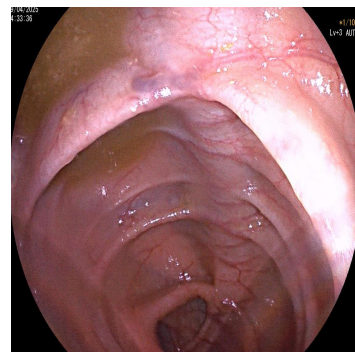

[2]



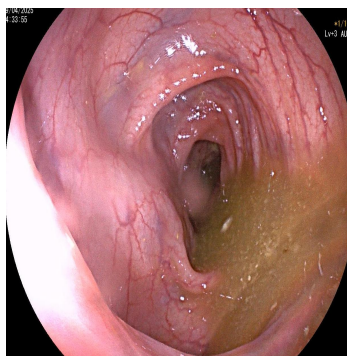

[3]



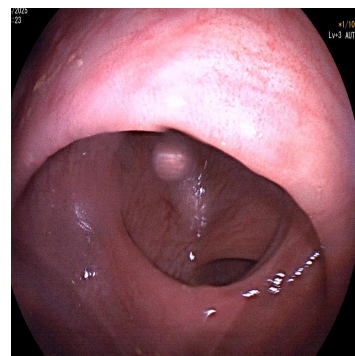

[4]



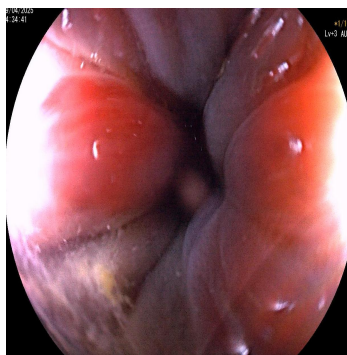

[5]

Signature

WST

พญ.พัชรียา ปุญฺณสินการ

Reported by EndoCAPTURE