



โรงพยาบาลสังขะ

700 ถนนสารณ ตำบลสังขะ อำเภอสังขะ จังหวัดสุรินทร์ 32150

HN : 000146914

Name : นางมงคล อีสา

Gender : หญิง

Age : 57 ปี

Operation Date : 19-04-2568 (11:11:37)

## โครงการคัดกรองมะเร็งลำไส้ (Colonoscopy Screening)

### Screening Report (Colonoscopy)

#### ENDOSCOPIST

พญ.ขวัญชนก จ้อยสำเภา

#### ASSISTANTS

N/A

#### ATTENDENT

PATIENT IN: 11:11:37

OPERATION TIME : 11:11:37 - 11:39:06 ( 27 Minutes )

WITHDRAWAL TIME :

INSERTION TIME :

PLACE : Station 1

ENDOSCOPE USED : medica SN 00000 [medica]

BRIEF HISTORY :

INDICATION : Fit Positive

ANESTHESIA : N/A

MEDICATION : N/A

BOWEL PREPARATION : Good

TECHNIQUE : None

FINDINGS:

|                      |                                    |
|----------------------|------------------------------------|
| Anal canal:          | Normal                             |
| Rectum:              | Normal                             |
| Sigmoid Colon:       | polyp 0.3 cm -> polypectomy c clip |
| Descending Colon:    | Normal                             |
| Splenic flexure:     | Normal                             |
| Transverse Colon:    | Normal                             |
| Hepatic flexure:     | Normal                             |
| Ascending Colon:     | Normal                             |
| Appendiceal Orifice: | Normal                             |
| Cecum:               | Normal                             |
| Terminal ileum:      | N/A                                |

POST-DIAGNOSTIC

K635 Colonic polyp

PROCEDURE

4523 Colonoscopy

4542 Polypectomy

Hemoclip 1 pcs.

COMPLICATION : No Immediate Complication

ESTIMATED BLOOD LOSS : N/A

BLOOD TRANSFUSION : N/A

PLAN : N/A



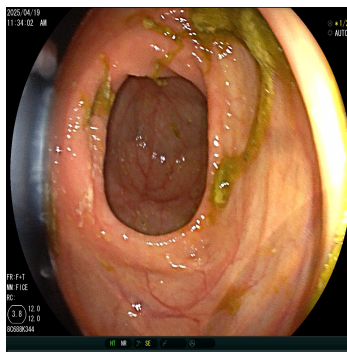

[1]



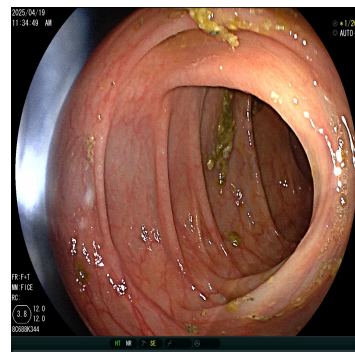

[2]



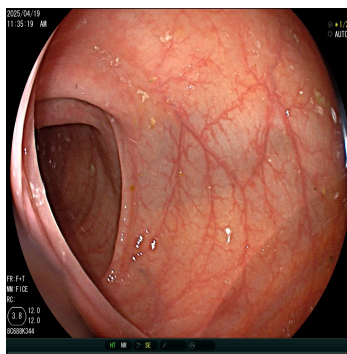

[3]



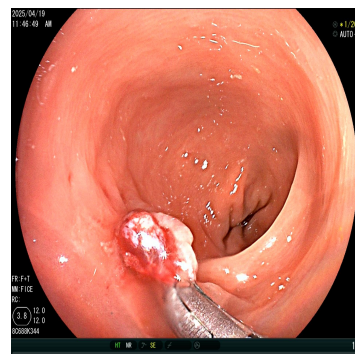

[4]



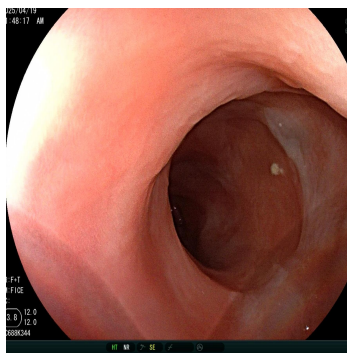

[5]



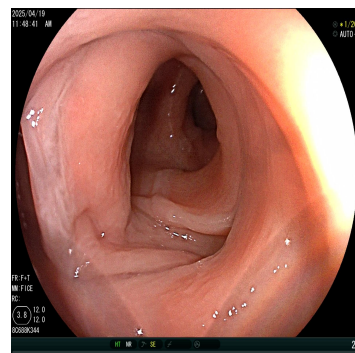

[6]



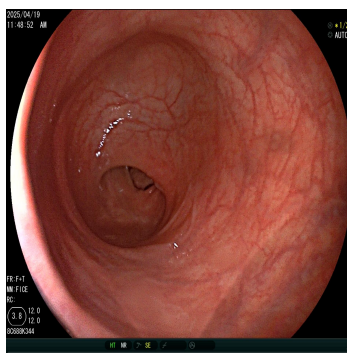

[7]

Signature \_\_\_\_\_ พญ.ขวัญชนก จ้อยสำเภา

Reported by EndoCAPTURE