



โรงพยาบาลสังขะ

700 ถนนสารร ตำบลสังขะ อำเภอสังขะ จังหวัดสุรินทร์ 32150

HN : 000162319

Name : นางสนอง ทองอัม

Gender : หญิง

Age : 58 ปี

Operation Date : 20-04-2568 (11:24:39)

โครงการคัดกรองมะเร็งลำไส้ (Colonoscopy Screening)

Screening Report (Colonoscopy)

ENDOSCOPIST

พญ.เขมิสร ฤกษ์สุดแสน

ASSISTANTS

N/A

ATTENDENT

PATIENT IN: 11:24:39

OPERATION TIME : 11:24:39 - 11:39:12 (14 Minutes)

WITHDRAWAL TIME :

INSERTION TIME :

PLACE : Station02

ENDOSCOPE USED : medica SN 00000 [medica]

BRIEF HISTORY : FIT positive

INDICATION : Fit Positive

ANESTHESIA : TIVA

MEDICATION : N/A

PRE-DIAGNOSTIC :

BOWEL PREPARATION : Good

TECHNIQUE : None

FINDINGS:

Anal canal:	Normal
Rectum:	Normal
Sigmoid Colon:	Normal
Descending Colon:	Normal
Splenic flexure:	Normal
Transverse Colon:	Normal
Hepatic flexure:	Normal
Ascending Colon:	Normal
Appendiceal Orifice:	Normal
Cecum:	Normal
Terminal ileum:	N/A

no mass/polyp seen

POST-DIAGNOSTIC

Normal Colonoscopy

PROCEDURE

4523 Colonoscopy

COMPLICATION : No Immediate Complication

ESTIMATED BLOOD LOSS : N/A

BLOOD TRANSFUSION : N/A

PLAN : N/A



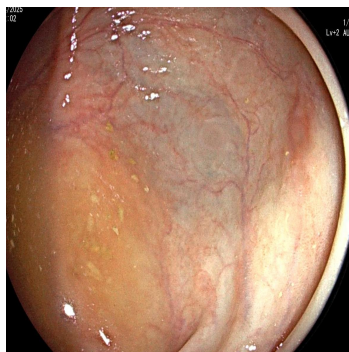

[1]



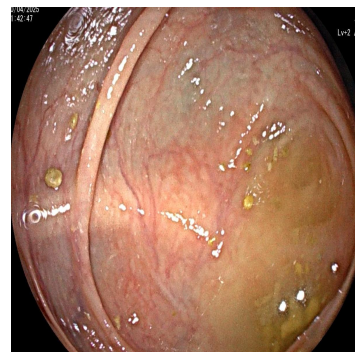

[2]



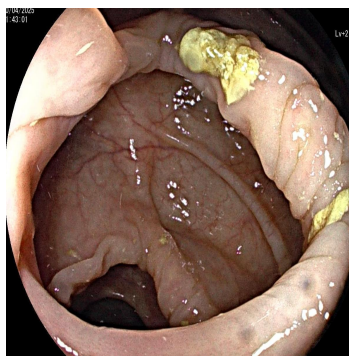

[3]



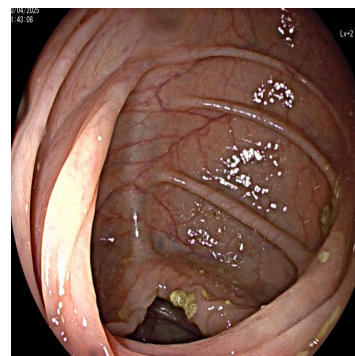

[4]



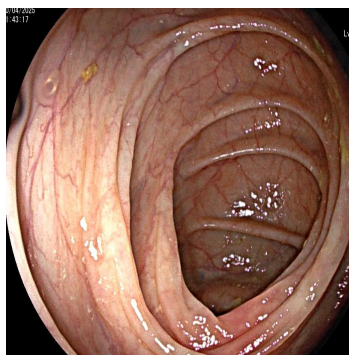

[5]



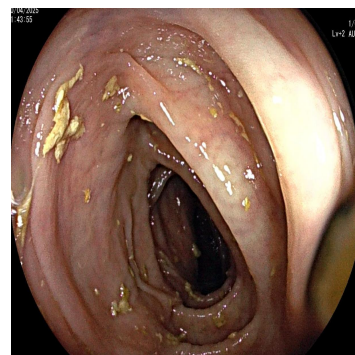

[6]



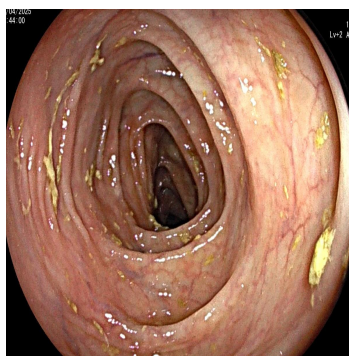

[7]



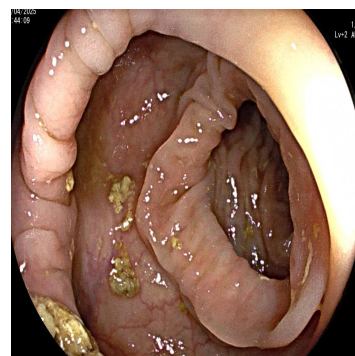

[8]

Signature

[Signature]

พญ.เขมิสร ฤกษ์สุดแสน

Reported by EndoCAPTURE



โรงพยาบาลสังขะ

700 ถนนสารร ตำบลสังขะ อำเภอสังขะ จังหวัดสุรินทร์ 32150

HN : 000162319

Name : นางสาวทองอ้อม

Gender : หญิง

Age : 58 ปี

Operation Date : 20-04-2568 (11:24:39)

โครงการคัดกรองมะเร็งลำไส้ (Colonoscopy Screening)
Screening Report (Colonoscopy)



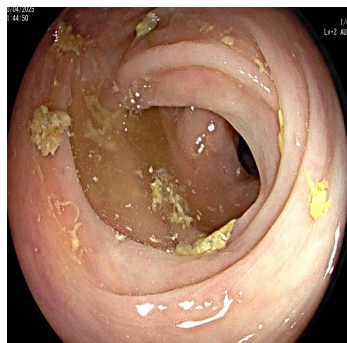

[9]



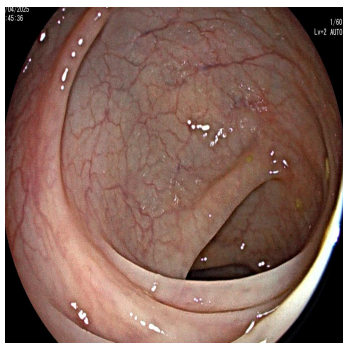

[10]



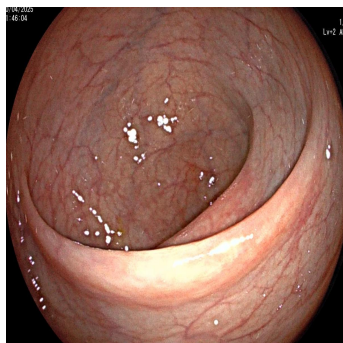

[11]



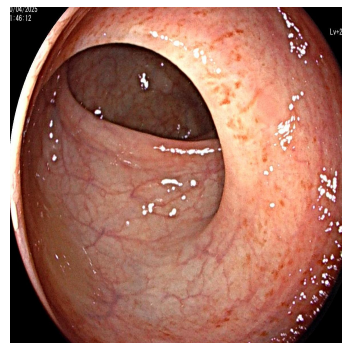

[12]

Signature

พญ.เขมิสร ฤกษ์สุดแสน

Reported by EndoCAPTURE