



โรงพยาบาลสังขะ

700 ถนนสารคาม ตำบลสังขะ อำเภอสังขะ จังหวัดสุรินทร์ 32150

HN : 000170038

Name : น.ส.สุกัญญา พุฒศรี

Gender : หญิง

Age : 52 ปี

Operation Date : 20-04-2568 (09:16:35)

โครงการคัดกรองมะเร็งลำไส้ (Colonoscopy Screening)

Screening Report (Colonoscopy)

ENDOSCOPIST

นพ.พัชร ฮอห์รินทร์

ASSISTANTS

N/A

ATTENDENT

PATIENT IN: 09:16:35

OPERATION TIME : 09:16:35 - 09:24:21 (7 Minutes)

WITHDRAWAL TIME : 09:24:19 - 09:24:21 (0 Minutes)

INSERTION TIME : 09:16:35 - 09:24:19 (7 Minutes)

PLACE : Station02

ENDOSCOPE USED : medica SN 00000 [medica]

BRIEF HISTORY :

INDICATION : CRC screening

Fit Positive

ANESTHESIA : N/A

MEDICATION : N/A

BOWEL PREPARATION : None

TECHNIQUE : None

FINDINGS:

Anal canal:	Normal
Rectum:	Normal
Sigmoid Colon:	Normal
Descending Colon:	Normal
Splenic flexure:	Normal
Transverse Colon:	Normal
Hepatic flexure:	Normal
Ascending Colon:	polyp 0.3 cm
Appendiceal Orifice:	Normal
Cecum:	Normal
Terminal ileum:	N/A

POST-DIAGNOSTIC

K635 Colonic polyp

PROCEDURE

4523 Colonoscopy

4542 Polypectomy

COMPLICATION : None Complication

ESTIMATED BLOOD LOSS : N/A

BLOOD TRANSFUSION : N/A

PLAN : N/A



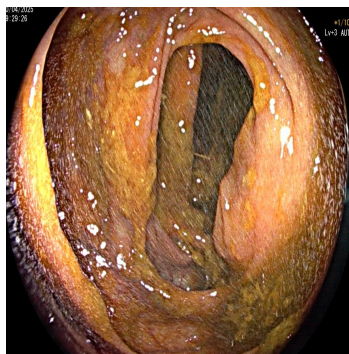

[1]



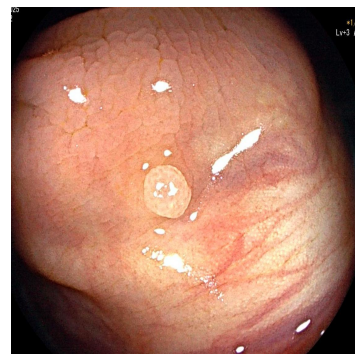

[2]



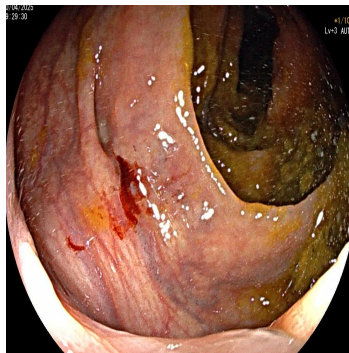

[3]



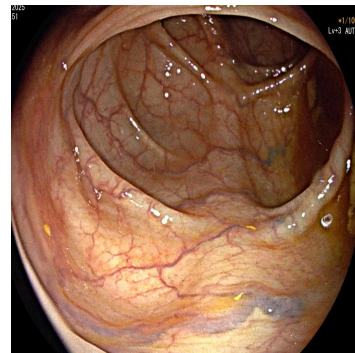

[4]



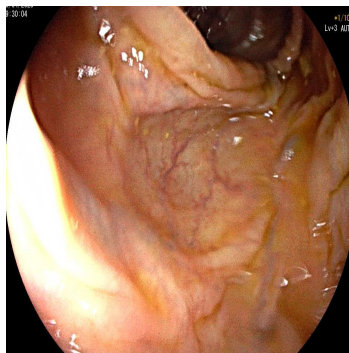

[5]



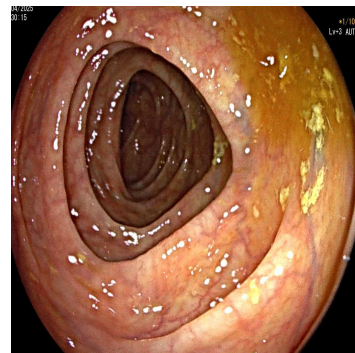

[6]



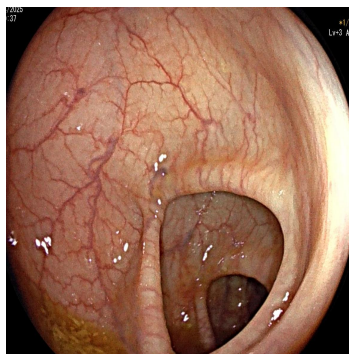

[7]



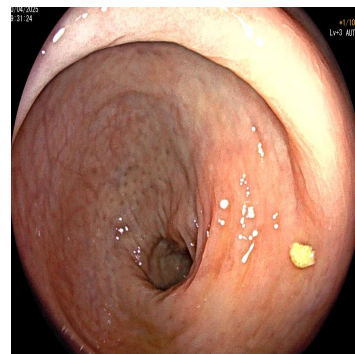

[8]

Signature

นพ.พัชร ฮอห์รินทร์

Reported by EndoCAPTURE