



โรงพยาบาลสังขะ

700 ถนนสารคาม ตำบลสังขะ อำเภอสังขะ จังหวัดสุรินทร์ 32150

HN : 000182589

Name : นายสุพน พิศเพ็ง

Gender : ชาย

Age : 65 ปี

Operation Date : 20-04-2568 (11:14:27)

โครงการคัดกรองมะเร็งลำไส้ (Colonoscopy Screening)

Screening Report (Colonoscopy)

ENDOSCOPIST

พญ.เขมิสร ฤกษ์สุดแสน

ASSISTANTS

N/A

ATTENDENT

PATIENT IN: 11:14:27

OPERATION TIME : 11:14:27 - 11:18:54 (4 Minutes)

WITHDRAWAL TIME :

INSERTION TIME :

PLACE : Station02

ENDOSCOPE USED : medica SN 00000 [medica]

BRIEF HISTORY : FIT+

INDICATION : Fit Positive

ANESTHESIA : TIVA

MEDICATION : N/A

PRE-DIAGNOSTIC :

BOWEL PREPARATION : Poor

TECHNIQUE : None

FINDINGS:

Anal canal:

Normal

Rectum:

Normal

Sigmoid Colon:

can pass scope to 30cm from AV, limit due to poor bowel preparation

Descending Colon:

N/A

Splenic flexure:

N/A

Transverse Colon:

N/A

Hepatic flexure:

N/A

Ascending Colon:

N/A

Appendiceal Orifice:

N/A

Cecum:

N/A

Terminal ileum:

N/A

POST-DIAGNOSTIC

poor bowel preparation

PROCEDURE

4523 Colonoscopy

COMPLICATION : No Immediate Complication

ESTIMATED BLOOD LOSS : N/A

BLOOD TRANSFUSION : N/A

PLAN : N/A



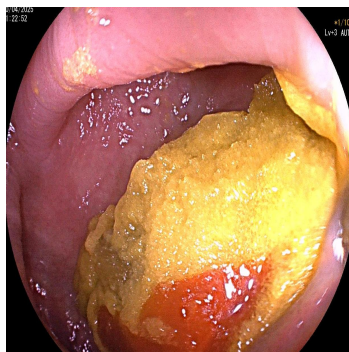

[1]



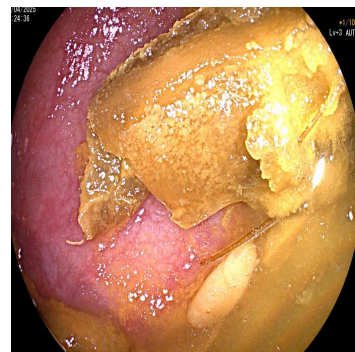

[2]



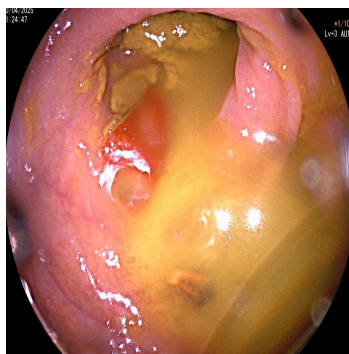

[3]



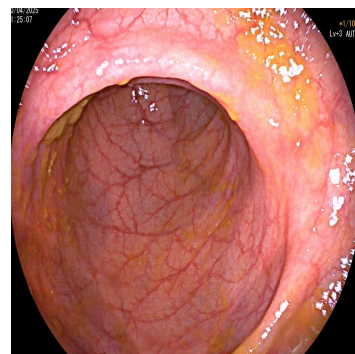

[4]



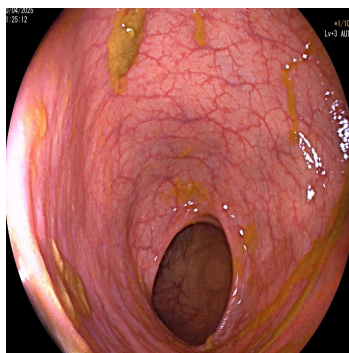

[5]



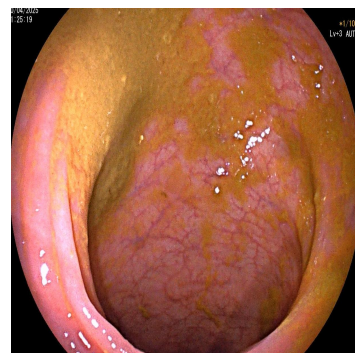

[6]



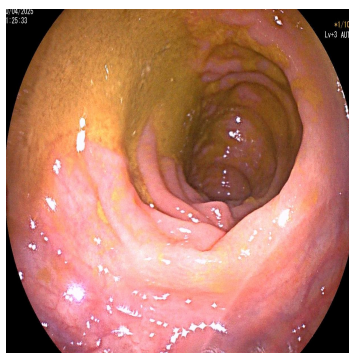

[7]



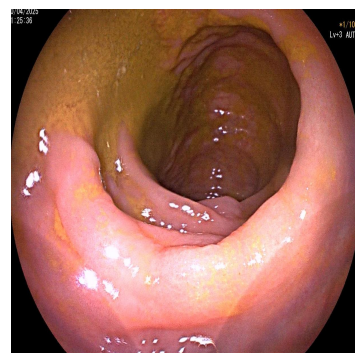

[8]

Signature

พญ.เขมิสร ฤกษ์สุดแสน

Reported by EndoCAPTURE