



โรงพยาบาลสังขะ

700 ถนนสารคาม ตำบลสังขะ อำเภอสังขะ จังหวัดสุรินทร์ 32150

HN : 000301891

Name : นายสุรัตน์ พันธุ์ศรี

Gender : ชาย

Age : 53 ปี

Operation Date : 20-04-2568 (10:49:11)

โครงการคัดกรองมะเร็งลำไส้ (Colonoscopy Screening)

Screening Report (Colonoscopy)

ENDOSCOPIST

พญ.พัชรียา ปุณณสินการ

ASSISTANTS

N/A

ATTENDENT

PATIENT IN: 10:49:11

OPERATION TIME : 10:49:11 - 11:01:53 (12 Minutes)

WITHDRAWAL TIME :

INSERTION TIME :

PLACE : Station02

ENDOSCOPE USED : medica SN 00000 [medica]

BRIEF HISTORY :

INDICATION : CRC screening

ANESTHESIA : IV sedation

MEDICATION : N/A

BOWEL PREPARATION : Good PEG

TECHNIQUE : None

FINDINGS:

POST-DIAGNOSTIC

K573 Diverticulitis/Diverticulosis/Diverticulum

K635 Colonic polyp

I842 Internal hemorrhoids without complication

cold snare polypectomy

PROCEDURE

4542 Polypectomy

COMPLICATION : No Immediate Complication

ESTIMATED BLOOD LOSS : N/A

BLOOD TRANSFUSION : N/A

PLAN : N/A



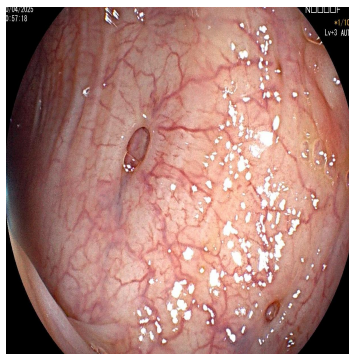

[1]



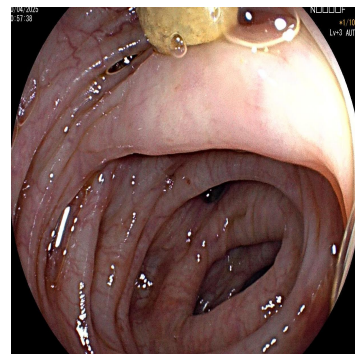

[2]



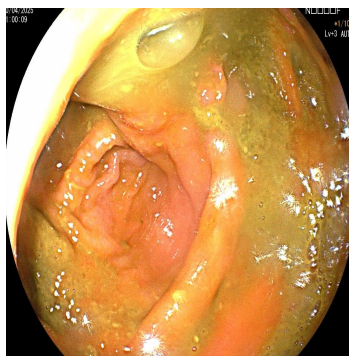

[3]



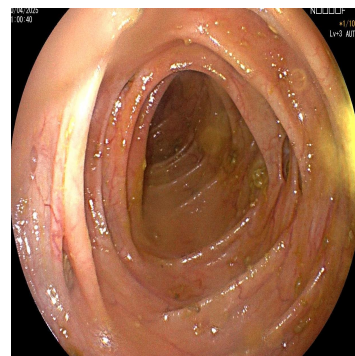

[4]



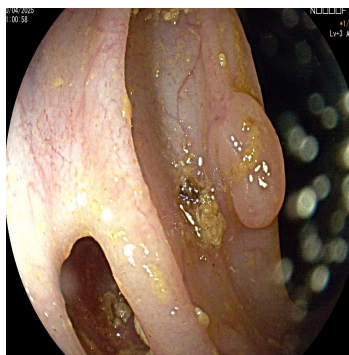

[5] Descending Colon polyp at 60 cm from AV



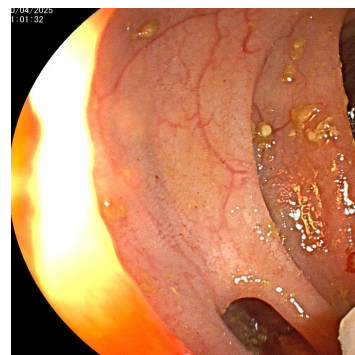

[6]



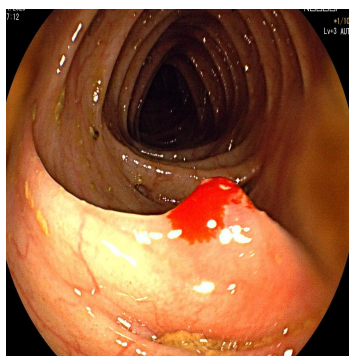

[7]



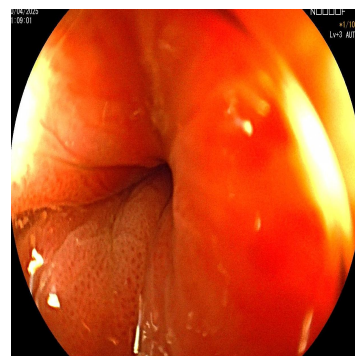

[8]

Signature _____ พญ.พัชรียา ปุณณสินการ

Reported by EndoCAPTURE