



โรงพยาบาลสังขะ

700 ถนนสารณ ตำบลสังขะ อำเภอสังขะ จังหวัดสุรินทร์ 32150

HN : 000304776

Name : น.ส.สมาน พระงาม

Gender : หญิง

Age : 54 ปี

Operation Date : 20-04-2568 (10:47:07)

โครงการคัดกรองมะเร็งลำไส้ (Colonoscopy Screening)
Screening Report (Colonoscopy)

ENDOSCOPIST

นพ.พัชร สอหรินทร์

ASSISTANTS

N/A

ATTENDENT

PATIENT IN: 10:46:32

OPERATION TIME : 10:47:07 - 11:05:40 (18 Minutes)

WITHDRAWAL TIME : 11:04:40 - 11:05:40 (1 Minutes)

INSERTION TIME : 10:47:07 - 11:04:40 (17 Minutes)

PLACE :

ENDOSCOPE USED : medica SN 00000 [medica]

BRIEF HISTORY :

INDICATION :

ANESTHESIA : N/A

MEDICATION : N/A

BOWEL PREPARATION : None

TECHNIQUE : None

FINDINGS:

Anal canal:	Normal
Rectum:	Normal
Sigmoid Colon:	Normal
Descending Colon:	Normal
Splenic flexure:	Normal
Transverse Colon:	Normal
Hepatic flexure:	Normal
Ascending Colon:	sessile polyp 2 cm
Appendiceal Orifice:	Normal
Cecum:	Normal
Terminal ileum:	Normal

POST-DIAGNOSTIC

K635 Colonic polyp

PROCEDURE

4523 Colonoscopy

tissue from polyp

plan refer for ESD

COMPLICATION : None Complication

ESTIMATED BLOOD LOSS : N/A

BLOOD TRANSFUSION : N/A

PLAN : N/A



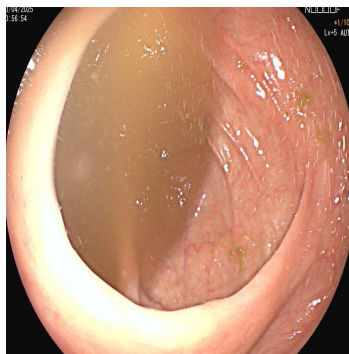

[1]



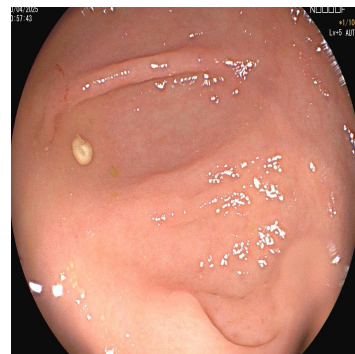

[2]



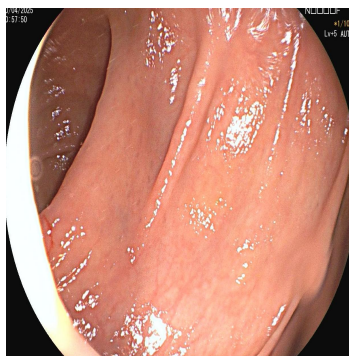

[3]



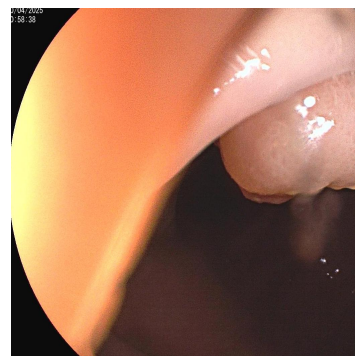

[4]



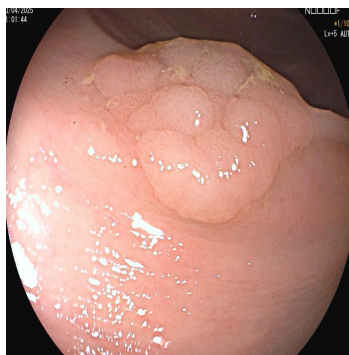

[5]



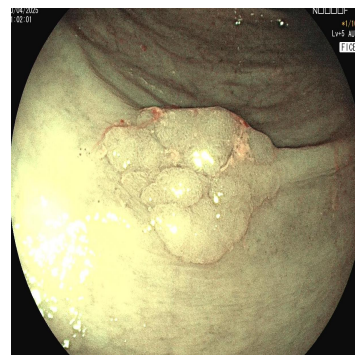

[6]



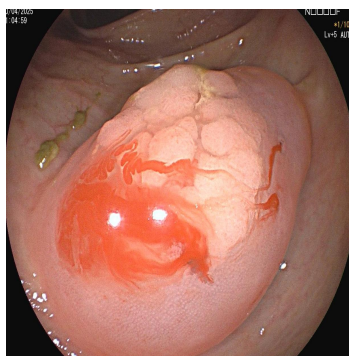

[7]



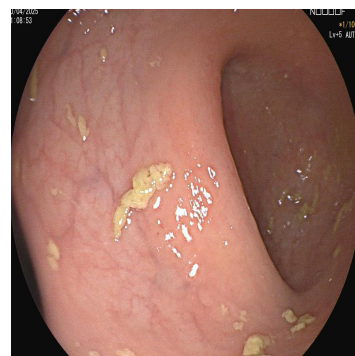

[8]

Signature _____ นพ.พัชร สอหรินทร์

Reported by EndoCAPTURE