



โรงพยาบาลสังขะ

700 ถนนสารคาม ตำบลสังขะ อำเภอสังขะ จังหวัดสุรินทร์ 32150

HN : 000304914

Name : น.ส.สุพรรณ สาระบุรณ์

Gender : หญิง

Age : 54 ปี

Operation Date : 19-04-2568 (10:05:01)

โครงการคัดกรองมะเร็งลำไส้ (Colonoscopy Screening)

Screening Report (Colonoscopy)

ENDOSCOPIST

พญ.ภูมิรัตน์ คำวิจิตร

ASSISTANTS

N/A

ATTENDENT

PATIENT IN: 10:02:40

OPERATION TIME : 10:05:01 - 10:18:49 (13 Minutes)

WITHDRAWAL TIME : 10:18:34 - 10:18:49 (0 Minutes)

INSERTION TIME : 10:05:01 - 10:18:34 (13 Minutes)

PLACE :

ENDOSCOPE USED : medica SN 00000 [medica]

BRIEF HISTORY :

INDICATION : CRC screening

ANESTHESIA : None Anesthesia

MEDICATION : N/A

BOWEL PREPARATION : Excellent

TECHNIQUE : None

FINDINGS:

Anal canal:	Normal
Rectum:	Normal
Sigmoid Colon:	Normal
Descending Colon:	Normal
Splenic flexure:	Normal
Transverse Colon:	Normal
Hepatic flexure:	Normal
Ascending Colon:	Normal
Appendiceal Orifice:	Normal
Cecum:	Normal
Terminal ileum:	Normal

POST-DIAGNOSTIC

Normal Colonoscopy

PROCEDURE

4523 Colonoscopy

COMPLICATION : None Complication

ESTIMATED BLOOD LOSS : N/A

BLOOD TRANSFUSION : N/A

PLAN : N/A



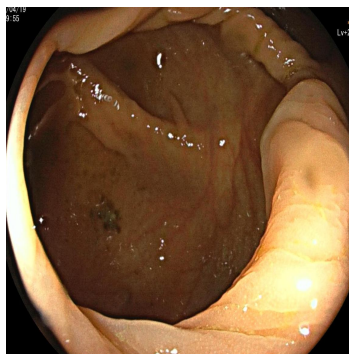

[1]Cecum



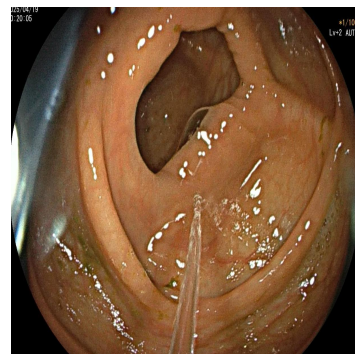

[2]Ascending Colon



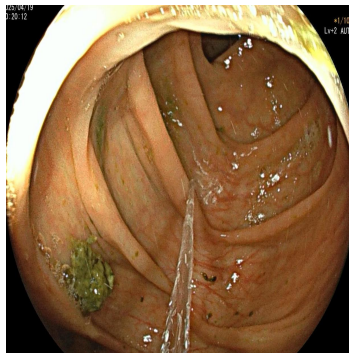

[3]Transverse Colon



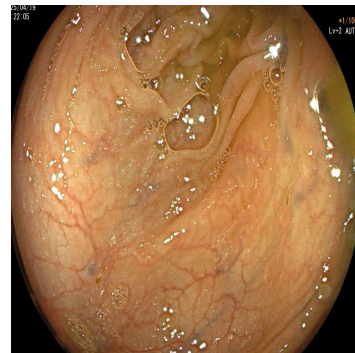

[4]Splenic flexure



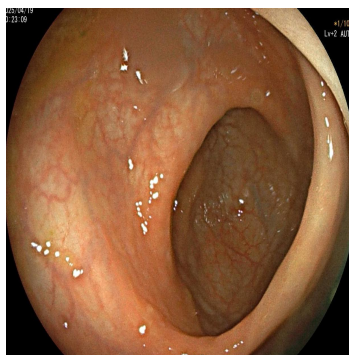

[5]Sigmoid Colon

Signature _____ พญ.ภูมิรัตน์ คำวิจิตร

Reported by EndoCAPTURE