



โรงพยาบาลสังขะ

700 ถนนสารน ตำบลสังขะ อำเภอสังขะ จังหวัดสุรินทร์ 32150

HN : 000304921

Name : นางโหล รุ่งรักษา

Gender : หญิง

Age : 70 ปี

Operation Date : 19-04-2568 (10:01:24)

โครงการคัดกรองมะเร็งลำไส้ (Colonoscopy Screening)

Screening Report (Colonoscopy)

ENDOSCOPIST

นพ.พัชร สอหรินทร์

ASSISTANTS

N/A

ATTENDENT

PATIENT IN: 09:59:29

OPERATION TIME : 10:01:24 - 10:15:40 (14 Minutes)

WITHDRAWAL TIME : 10:15:31 - 10:15:40 (0 Minutes)

INSERTION TIME : 10:01:24 - 10:15:31 (14 Minutes)

PLACE :

ENDOSCOPE USED : medica SN 00000 [medica]

BRIEF HISTORY :

INDICATION : CRC screening

Fit Positive

ANESTHESIA : N/A

MEDICATION : N/A

BOWEL PREPARATION : None

TECHNIQUE : None

FINDINGS:

Anal canal: internal hemorrhoid

Rectum: Normal

Sigmoid Colon: Normal

Descending Colon: Normal

Splenic flexure: Normal

Transverse Colon: Normal

Hepatic flexure: Normal

Ascending Colon: Normal

Appendiceal Orifice: Normal

Cecum: Normal

Terminal ileum: N/A

POST-DIAGNOSTIC

I842 Internal hemorrhoids without complication

PROCEDURE

4523 Colonoscopy

COMPLICATION : None Complication

ESTIMATED BLOOD LOSS : N/A

BLOOD TRANSFUSION : N/A

PLAN : N/A



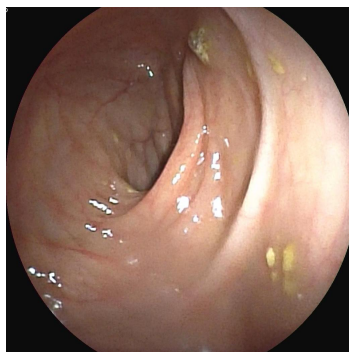

[1]



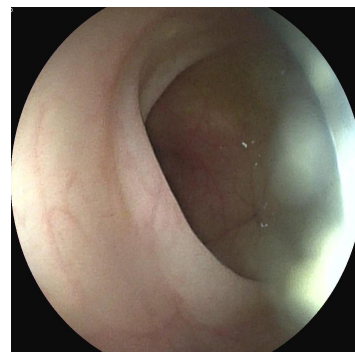

[2]



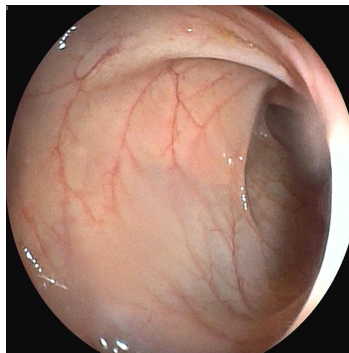

[3]



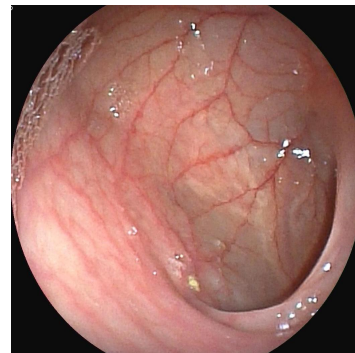

[4]



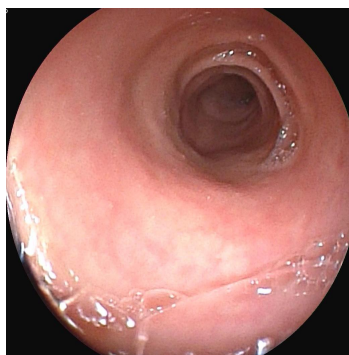

[5]



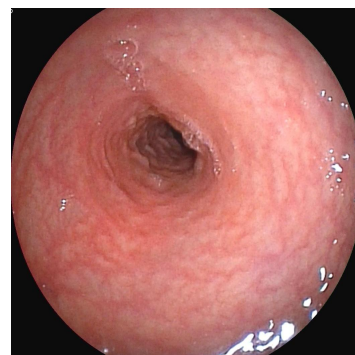

[6]



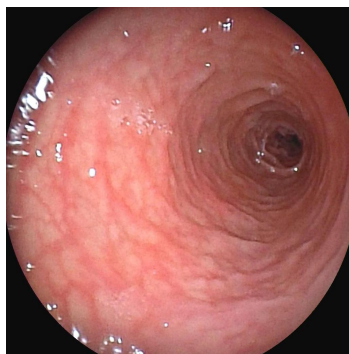

[7]



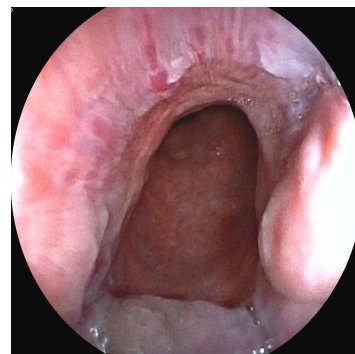

[8]

Signature _____ นพ.พัชร สอหรินทร์

Reported by EndoCAPTURE