



โรงพยาบาลสังขะ

700 ถนนสารณ ตำบลสังขะ อำเภอสังขะ จังหวัดสุรินทร์ 32150

HN : 000304924

Name : นายดำรงค์ สุระคนธ์

Gender : ชาย

Age : 64 ปี

Operation Date : 19-04-2568 (11:00:54)

โครงการคัดกรองมะเร็งลำไส้ (Colonoscopy Screening)

Screening Report (Colonoscopy)

ENDOSCOPIST

พญ.ภูมิรัตน์ คำวิจิตร

ASSISTANTS

N/A

ATTENDENT

PATIENT IN: 10:59:44

OPERATION TIME : 11:00:54 - 11:24:30 (23 Minutes)

WITHDRAWAL TIME :

INSERTION TIME :

PLACE :

ENDOSCOPE USED : medica SN 00000 [medica]

BRIEF HISTORY :

INDICATION : CRC screening

ANESTHESIA : IV sedation

MEDICATION : N/A

BOWEL PREPARATION : Good

TECHNIQUE : None

FINDINGS:

Anal canal:

Normal

Rectum:

polyp NICE II size 0.5 and 0.6 cm at 10 cm from AV

Sigmoid Colon:

polyp NICE II size 0.5 cm at 30 cm from AV

Descending Colon:

Normal

Splenic flexure:

Normal

Transverse Colon:

small polyp size 0.5 cm NICEI

Hepatic flexure:

Normal

Ascending Colon:

Normal

Appendiceal Orifice:

Normal

Cecum:

Normal

Terminal ileum:

Normal

POST-DIAGNOSTIC

K635 Colonic polyp

PROCEDURE

4523 Colonoscopy

4542 Polypectomy

Hemoclip 4 pcs.

COMPLICATION : None Complication

ESTIMATED BLOOD LOSS : N/A

BLOOD TRANSFUSION : N/A

PLAN : N/A



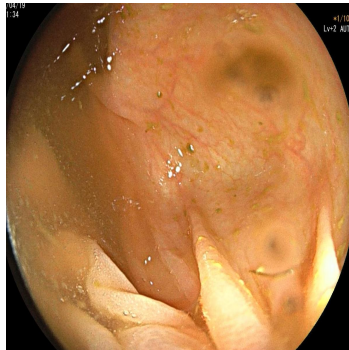

[1]Appendiceal Orifice



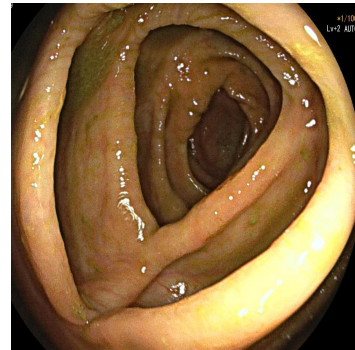

[2]Cecum



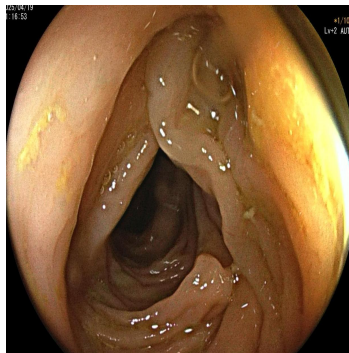

[3]Transverse Colon



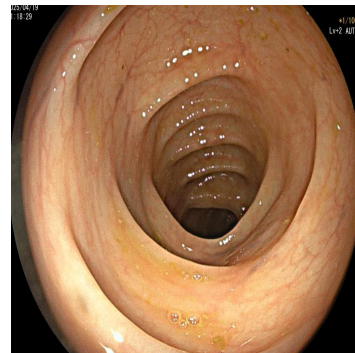

[4]Descending Colon



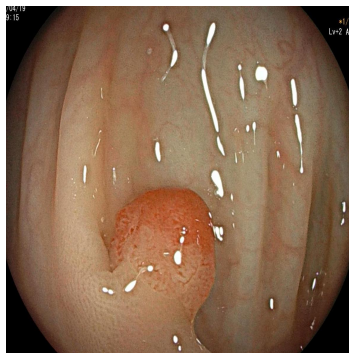

[5]Sigmoid Colon
30 cm



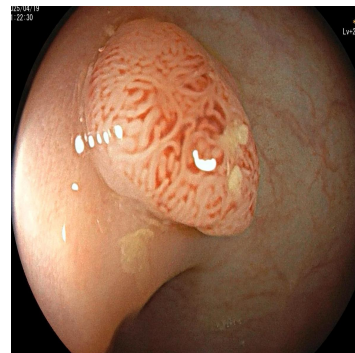

[6]Rectum
10



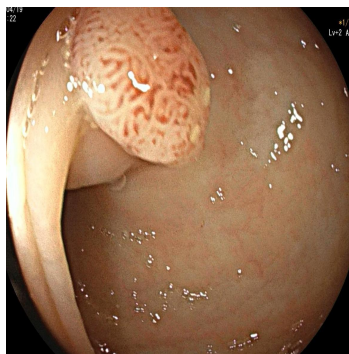

[7]Rectum
10 cm



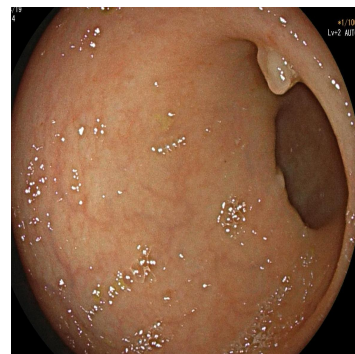

[8]Rectum
10 cm

Signature

พญ.ภูมิรัตน์ คำวิจิตร

Reported by EndoCAPTURE