



โรงพยาบาลสังขะ

700 ถนนสารคาม ตำบลสังขะ อำเภอสังขะ จังหวัดสุรินทร์ 32150

HN : 000304940

Name : นางจำเนียง ทองไหม

Gender : หญิง

Age : 66 ปี

Operation Date : 19-04-2568 (10:58:38)

โครงการคัดกรองมะเร็งลำไส้ (Colonoscopy Screening)

Screening Report (Colonoscopy)

ENDOSCOPIST

นพ.พิรพงษ์ อินทร์เภา

ASSISTANTS

N/A

ATTENDENT

PATIENT IN: 10:58:38

OPERATION TIME : 10:58:38 - 11:06:57 (8 Minutes)

WITHDRAWAL TIME : 11:06:55 - 11:06:57 (0 Minutes)

INSERTION TIME : 10:58:38 - 11:06:55 (8 Minutes)

PLACE : Station 1

ENDOSCOPE USED : medica SN 00000 [medica]

BRIEF HISTORY : fit +

INDICATION :

ANESTHESIA : N/A

MEDICATION : N/A

PRE-DIAGNOSTIC : fit+

BOWEL PREPARATION : Good

TECHNIQUE : None

FINDINGS:

Anal canal:

Normal

Rectum:

Normal

Sigmoid Colon:

Normal

Descending Colon:

Normal

Splenic flexure:

Normal

Transverse Colon:

diverticulosis

Hepatic flexure:

Normal

Ascending Colon:

Normal

Appendiceal Orifice:

Normal

Cecum:

Normal

Terminal ileum:

N/A

POST-DIAGNOSTIC

Diverticulosis

PROCEDURE

COMPLICATION : None Complication

ESTIMATED BLOOD LOSS : N/A

BLOOD TRANSFUSION : N/A

PLAN : N/A



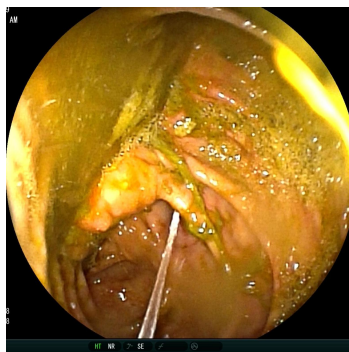

[1]Cecum



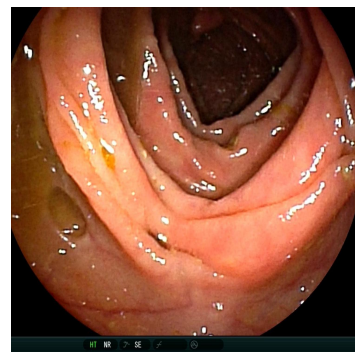

[2]Appendiceal Orifice



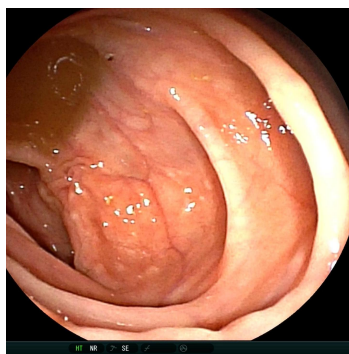

[3]Hepatic flexure



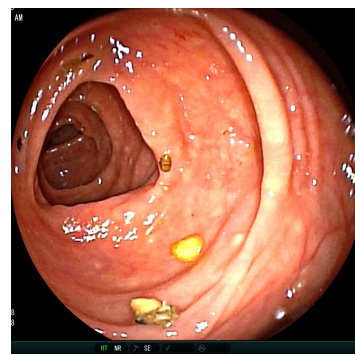

[4]Transverse Colon



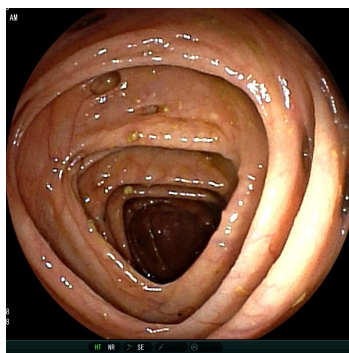

[5]Transverse Colon



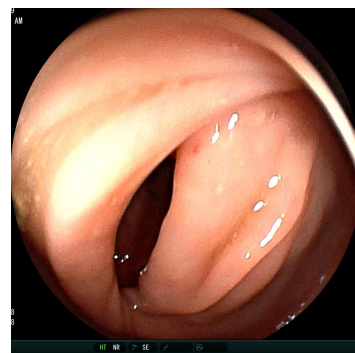

[6]Descending Colon



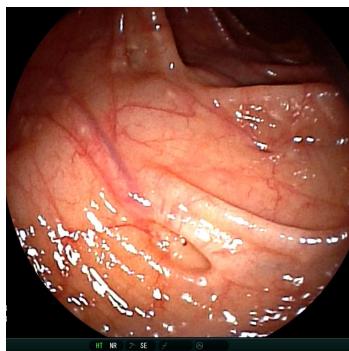

[7]Sigmoid Colon



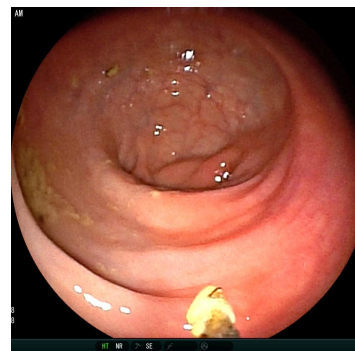

[8]Rectum

Signature

นพ.พิรพงษ์ อินทร์เภา

Reported by EndoCAPTURE