



โรงพยาบาลสังขะ

700 ถนนสารคาม ตำบลสังขะ อำเภอสังขะ จังหวัดสุรินทร์ 32150

HN : 000304953

Name : นายเสริ่ง ฤทธิกล้า

Gender : ชาย

Age : 66 ปี

Operation Date : 20-04-2568 (09:48:03)

โครงการคัดกรองมะเร็งลำไส้ (Colonoscopy Screening)

Screening Report (Colonoscopy)

ENDOSCOPIST

พญ.ขวัญชนก จ้อยสำเภา

ASSISTANTS

N/A

ATTENDENT

PATIENT IN: 09:46:33

OPERATION TIME : 09:48:03 - 10:39:24 (51 Minutes)

WITHDRAWAL TIME : 10:39:04 - 10:39:24 (0 Minutes)

INSERTION TIME : 09:48:03 - 10:39:04 (51 Minutes)

PLACE :

ENDOSCOPE USED : medica SN 00000 [medica]

BRIEF HISTORY :

INDICATION : Fit Positive

ANESTHESIA : N/A

MEDICATION : N/A

BOWEL PREPARATION : Fair

TECHNIQUE : None

FINDINGS:

Anal canal:

Normal

Rectum:

pedunculate polyp at 10 cm from AV -> polypectomy c clip, polyp 0.5 cm -> polypectomy c clip

Sigmoid Colon:

Normal

Descending Colon:

Normal

Splenic flexure:

Normal

Transverse Colon:

Normal

Hepatic flexure:

Normal

Ascending Colon:

Normal

Appendiceal Orifice:

Normal

Cecum:

Normal

Terminal ileum:

N/A

POST-DIAGNOSTIC

K621 Rectal polyp

PROCEDURE

4523 Colonoscopy

4542 Polypectomy

Hemoclip 3 pcs.

COMPLICATION : No Immediate Complication

ESTIMATED BLOOD LOSS : N/A

BLOOD TRANSFUSION : N/A

PLAN : N/A



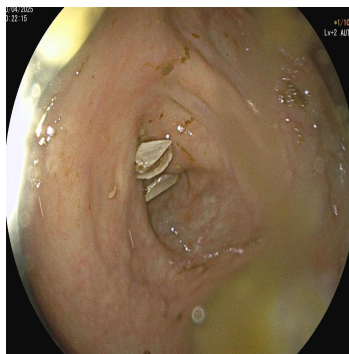

[1]



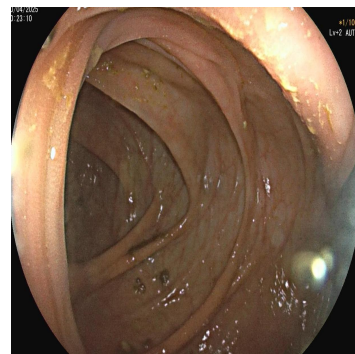

[2]



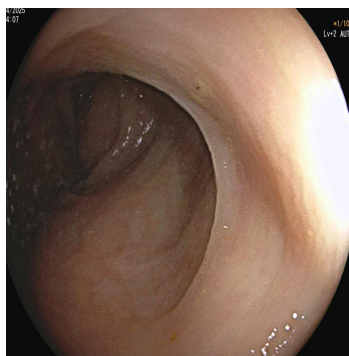

[3]



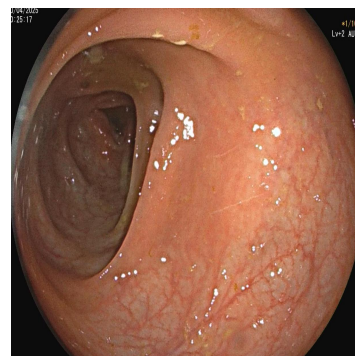

[4]



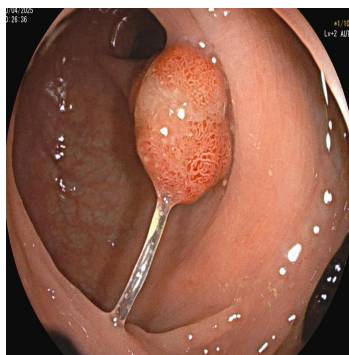

[5]



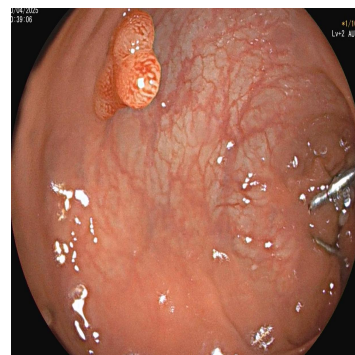

[6]



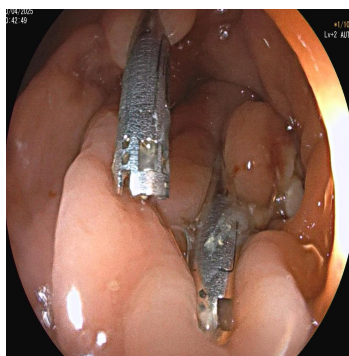

[7]



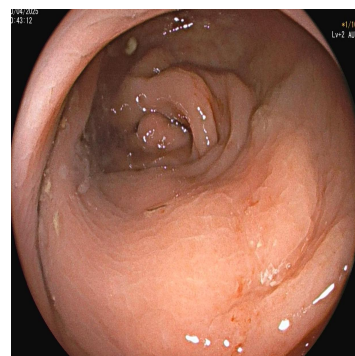

[8]

Signature _____ พญ.ขวัญชนก จ้อยสำเภา

Reported by EndoCAPTURE