



โรงพยาบาลสังขะ

700 ถนนสารณ ตำบลสังขะ อำเภอสังขะ จังหวัดสุรินทร์ 32150

HN : 000304956

Name : นายเสริต สมทอง

Gender : ชาย

Age : 57 ปี

Operation Date : 20-04-2568 (09:33:16)

โครงการคัดกรองมะเร็งลำไส้ (Colonoscopy Screening)

Screening Report (Colonoscopy)

ENDOSCOPIST

นพ.นภาพงษ์ ประดับสุข

ASSISTANTS

N/A

ATTENDENT

PATIENT IN: 09:32:24

OPERATION TIME : 09:33:16 - 10:29:41 (56 Minutes)

WITHDRAWAL TIME : 10:28:42 - 10:29:41 (0 Minutes)

INSERTION TIME : 09:33:16 - 10:28:42 (55 Minutes)

PLACE :

ENDOSCOPE USED : medica SN 00000 [medica]

BRIEF HISTORY : Fit test ++ve

INDICATION : Fit Positive

ANESTHESIA : N/A

MEDICATION : N/A

PRE-DIAGNOSTIC :

BOWEL PREPARATION : None

TECHNIQUE : None

FINDINGS:

Anal canal: Normal

Rectum: Normal

Sigmoid Colon: Normal

Descending Colon: Normal

Splenic flexure: Normal

Transverse Colon: Normal

Hepatic flexure: Normal

Ascending Colon: polyp 0.5 cm at 60 cm from AV

Appendiceal Orifice: Normal

Cecum: Normal

Terminal ileum: Normal

POST-DIAGNOSTIC

K635 Colonic polyp

PROCEDURE

4523 Colonoscopy

4542 Polypectomy

waiting for patho 2 wk

COMPLICATION : None Complication

ESTIMATED BLOOD LOSS : N/A

BLOOD TRANSFUSION : N/A

PLAN : N/A



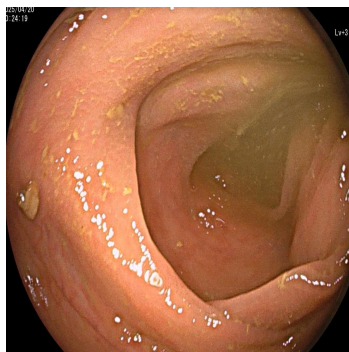

[1]



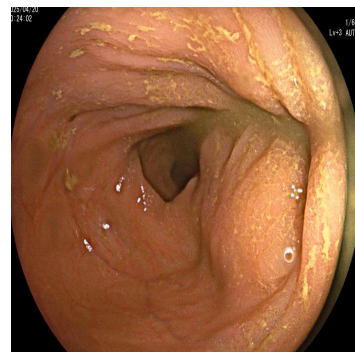

[2]



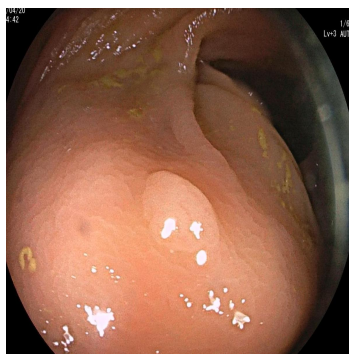

[3]



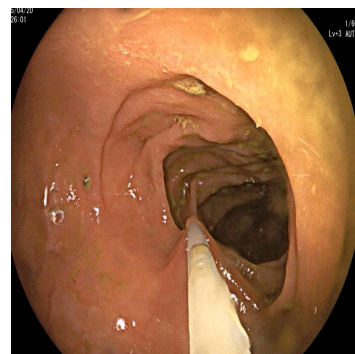

[4]



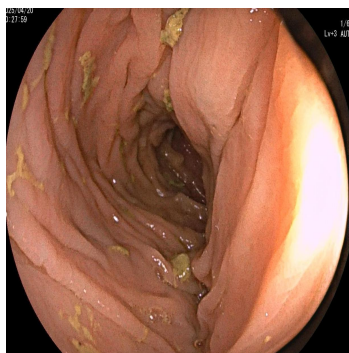

[5]



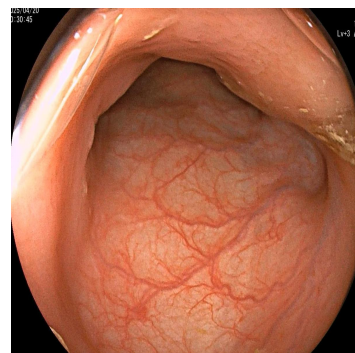

[6]



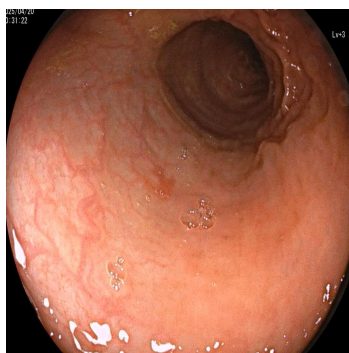

[7]



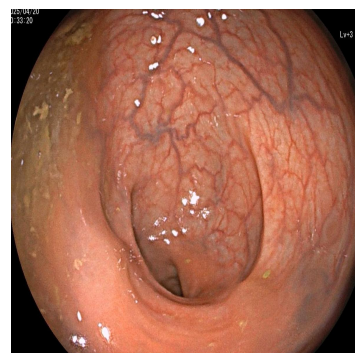

[8]

Signature

นพ.นภาพงษ์ ประดับสุข

Reported by EndoCAPTURE