



โรงพยาบาลสังขะ

700 ถนนสารคาม ตำบลสังขะ อำเภอสังขะ จังหวัดสุรินทร์ 32150

HN : 000304958

Name : นายชัย แก้มศิริ

Gender : ชาย

Age : 51 ปี

Operation Date : 20-04-2568 (11:09:16)

โครงการคัดกรองมะเร็งลำไส้ (Colonoscopy Screening)

Screening Report (Colonoscopy)

ENDOSCOPIST

นพ.พัชร สอหรินทร์

ASSISTANTS

N/A

ATTENDENT

PATIENT IN: 11:09:22

OPERATION TIME : 11:09:16 - 11:19:05 (9 Minutes)

WITHDRAWAL TIME : 11:19:01 - 11:19:05 (0 Minutes)

INSERTION TIME : 11:09:16 - 11:19:01 (9 Minutes)

PLACE :

ENDOSCOPE USED : medica SN 00000 [medica]

BRIEF HISTORY :

INDICATION : CRC screening

Fit Positive

ANESTHESIA : N/A

MEDICATION : N/A

BOWEL PREPARATION : None

TECHNIQUE : None

FINDINGS:

Anal canal:	Normal
Rectum:	Normal
Sigmoid Colon:	Normal
Descending Colon:	Normal
Splenic flexure:	Normal
Transverse Colon:	Normal
Hepatic flexure:	Normal
Ascending Colon:	Normal
Appendiceal Orifice:	Normal
Cecum:	Normal
Terminal ileum:	N/A

POST-DIAGNOSTIC

Normal Colonoscopy

PROCEDURE

COMPLICATION : None Complication

ESTIMATED BLOOD LOSS : N/A

BLOOD TRANSFUSION : N/A

PLAN : N/A



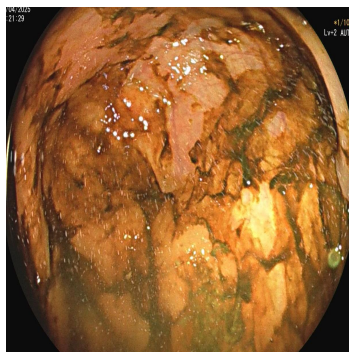

[1]



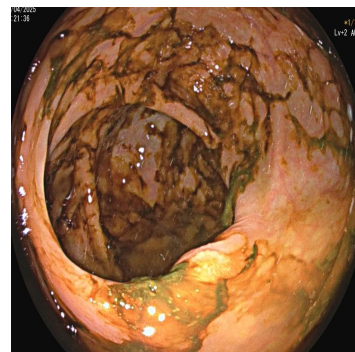

[2]



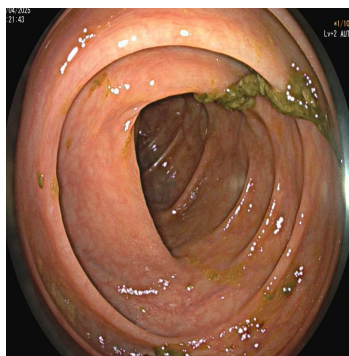

[3]



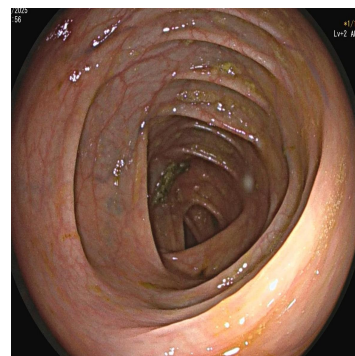

[4]



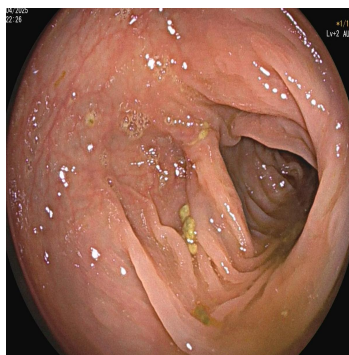

[5]



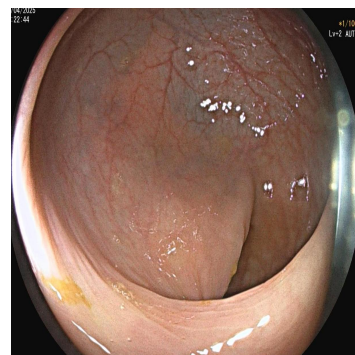

[6]



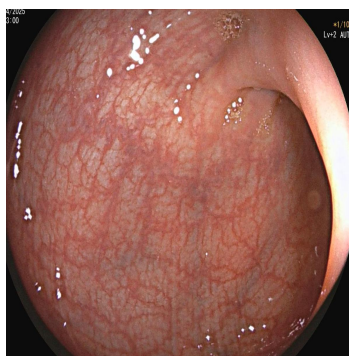

[7]



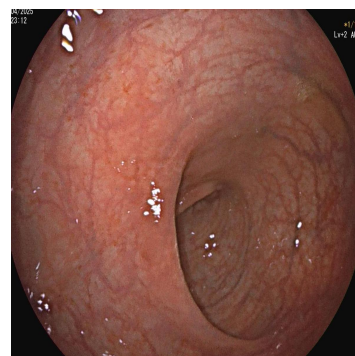

[8]

Signature _____ นพ.พัชร สอหรินทร์

Reported by EndoCAPTURE