



โรงพยาบาลสังขะ

700 ถนนสารคาม ตำบลสังขะ อำเภอสังขะ จังหวัดสุรินทร์ 32150

HN : 110425

Name : นายบุญส่ง แดงมา

Gender : ชาย

Age : 57 ปี

Operation Date : 19-04-2568 (09:44:50)

โครงการคัดกรองมะเร็งลำไส้ (Colonoscopy Screening) Screening Report (Colonoscopy)

ENDOSCOPIST

นพ.ภาพนธ์ ประดับสุข

ASSISTANTS

N/A

ATTENDENT

PATIENT IN: 09:43:54

OPERATION TIME : 09:44:50 - 10:02:31 (17 Minutes)

WITHDRAWAL TIME :

INSERTION TIME :

PLACE :

ENDOSCOPE USED : medica SN 00000 [medica]

BRIEF HISTORY : fit test +ve

INDICATION : Fit Positive

ANESTHESIA : N/A

MEDICATION : N/A

PRE-DIAGNOSTIC :

BOWEL PREPARATION : None

TECHNIQUE : None

FINDINGS:

Anal canal:

Normal

Rectum:

polyp 0.3 cm 10 cm from AV

Sigmoid Colon:

Normal

Descending Colon:

Normal

Splenic flexure:

Normal

Transverse Colon:

Normal

Hepatic flexure:

Normal

Ascending Colon:

Normal

Appendiceal Orifice:

Normal

Cecum:

Normal

Terminal ileum:

Normal

POST-DIAGNOSTIC

K621 Rectal polyp

PROCEDURE

4523 Colonoscopy

4542 Polypectomy

COMPLICATION : None Complication

ESTIMATED BLOOD LOSS : N/A

BLOOD TRANSFUSION : N/A

PLAN : N/A



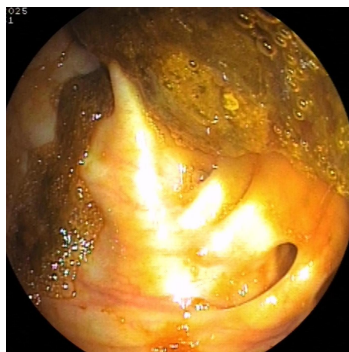

[1]Cecum



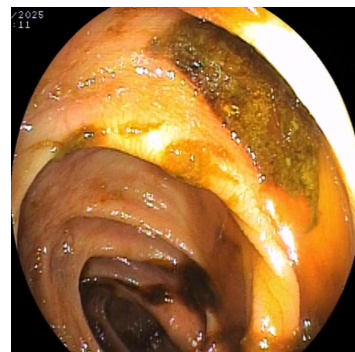

[2]Ascending Colon



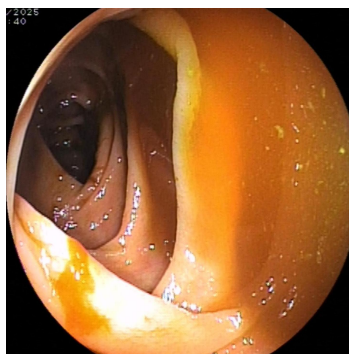

[3]Transverse Colon



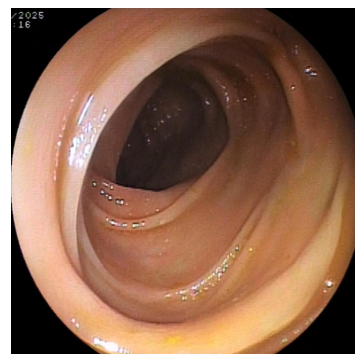

[4]Descending Colon



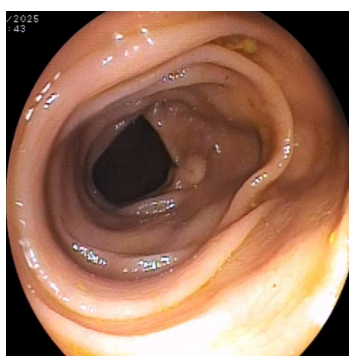

[5]Descending Colon



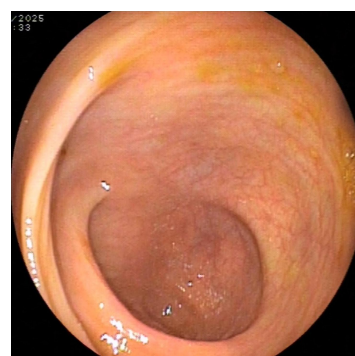

[6]Sigmoid Colon



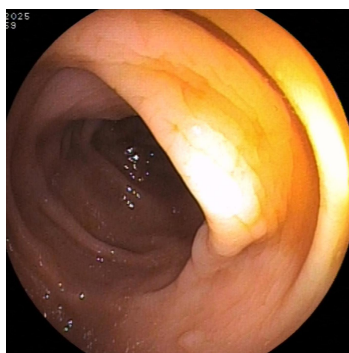

[7]Rectum



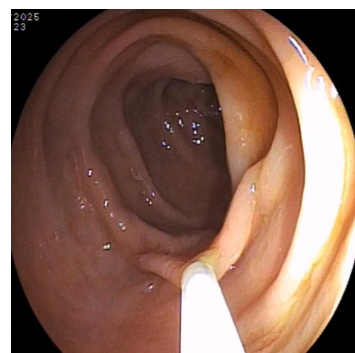

[8]Rectum

Signature

นพ.ภาพนธ์ ประดับสุข

Reported by EndoCAPTURE