



โรงพยาบาลเชียงใหม่

427 หมู่ 2 ตำบล เชียงคน อำเภอ
เชียงคน เลข 42110

HN : 0004314

Name : ด.ต.พรชัย กรมแสง

Age : 01-01-1960 (65 ปี)

Operation Date : 22-03-2568 10:24:02

Treatment Coverage :

AN :

Gender: Male

Location :

โครงการคัดกรองมะเร็งลำไส้

(Colonoscopy Screening)

Screening Report (Colonoscopy)

ENDOSCOPIST

นพ.ชอศักดิ์ เสาโสร

ASSISTANTS

N/A

ATTENDENT

PATIENT IN: 10:24:02

OPERATION TIME : 10:24:02 - 10:25:34 (1 Minutes)

WITHDRAWAL TIME : - 10:25:34 (625 Minutes)

INSERTION TIME : 10:24:02 - 00000000 (624 Minutes)

PLACE : Station 1

ENDOSCOPE USED : medica SN 00000 [medica]

BRIEF HISTORY : Fit test positive

INDICATION : CRC screening

ANESTHESIA : IV sedation

MEDICATION : N/A

PRE-DIAGNOSTIC : Fit test positive

BOWEL PREPARATION : Good

TECHNIQUE : None

FINDINGS:

Anal canal:

Normal

Rectum:

Normal

Sigmoid Colon:

Normal

Descending Colon:

Normal

Splenic flexure:

Normal

Transverse Colon:

Sessile polyp 50 cm from AV, size 5 mm, NICE2 > polypectomy

Hepatic flexure:

Normal

Ascending Colon:

Sessile polyp 70 cm from AV, size 3 cm, NICE2 > polypectomy

Appendiceal Orifice:

Normal

Cecum:

Normal

Terminal ileum:

Normal

POST-DIAGNOSTIC

K635 Colonic polyp

PROCEDURE

4523 Colonoscopy

4542 Polypectomy

Hemoclip 3 pcs.

COMPLICATION : None Complication

ESTIMATED BLOOD LOSS : N/A

BLOOD TRANSFUSION : N/A

PLAN : N/A



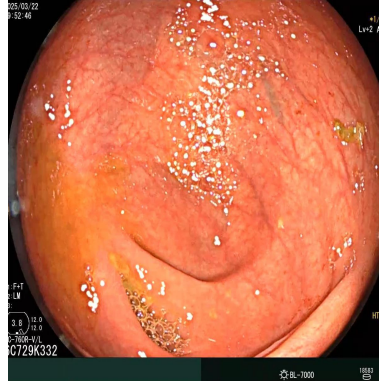

[1]



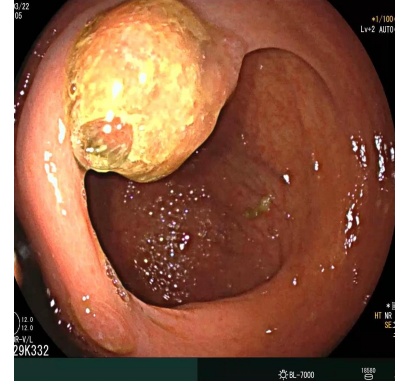

[2]



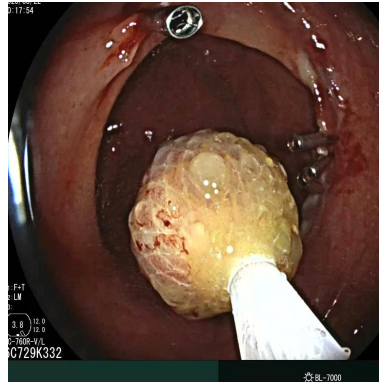

[3]



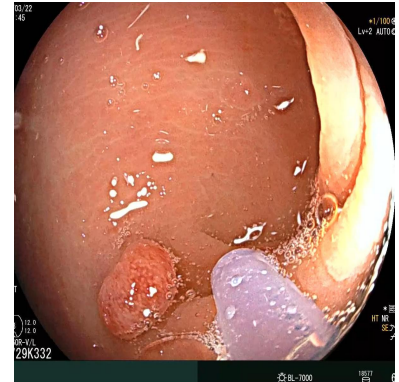

[4]



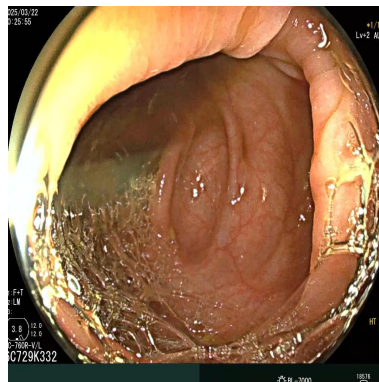

[5]



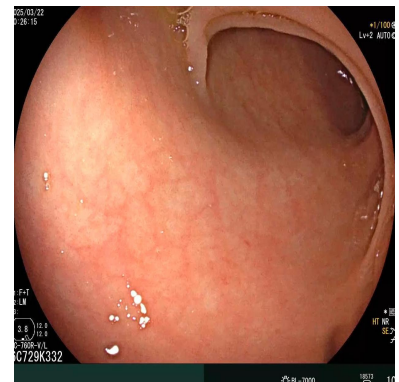

[6]



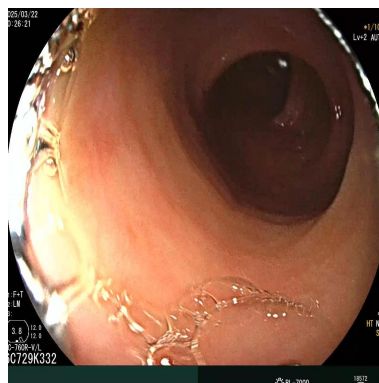

[7]



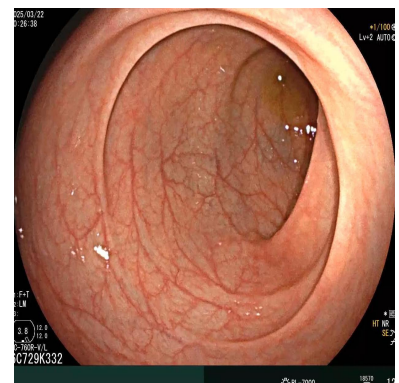

[8]

Signature

นพ.ชอศักดิ์ เสาโสร

Reported by EndoCAPTURE