



โรงพยาบาลเชียงใหม่

427 หมู่ 2 ตำบล เชียงคน อำเภอ
เชียงใหม่ เลข 42110

HN : 0004384

Name : นางกนิษฐา พรหมฤทธิ์

Age : 01-01-1964 (61 ปี)

Operation Date : 21-03-2568 09:44:51

Treatment Coverage :

AN :

Gender: Female

Location :

โครงการคัดกรองมะเร็งลำไส้

(Colonoscopy Screening)

Screening Report (Colonoscopy)

ENDOSCOPIST

นพ.ชอศักดิ์ เสาร์โส

ASSISTANTS

N/A

ATTENDENT

PATIENT IN: 09:44:51

OPERATION TIME : 09:44:51 - 09:46:07 (1 Minutes)

WITHDRAWAL TIME : - 09:46:07 (586 Minutes)

INSERTION TIME : 09:44:51 - 00000000 (584 Minutes)

PLACE :

ENDOSCOPE USED : medica SN 00000 [medica]

BRIEF HISTORY :

INDICATION : CRC screening

ANESTHESIA : IV sedation

MEDICATION : N/A

BOWEL PREPARATION : Good

TECHNIQUE : None

FINDINGS:

Anal canal:

Normal

Rectum:

Normal

Sigmoid Colon:

Normal

Descending Colon:

Normal

Splenic flexure:

Normal

Transverse Colon:

Normal

Hepatic flexure:

Normal

Ascending Colon:

Normal

Appendiceal Orifice:

Normal

Cecum:

Normal

Terminal ileum:

Normal

POST-DIAGNOSTIC

Normal Colonoscopy

PROCEDURE

4523 Colonoscopy

COMPLICATION : None Complication

ESTIMATED BLOOD LOSS : N/A

BLOOD TRANSFUSION : N/A

PLAN : N/A



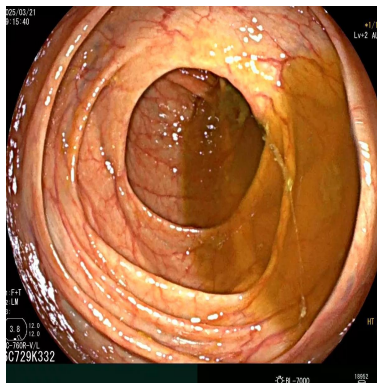

[1]



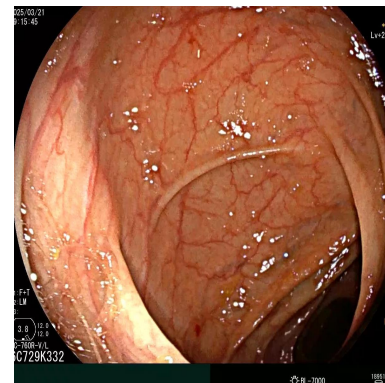

[2]



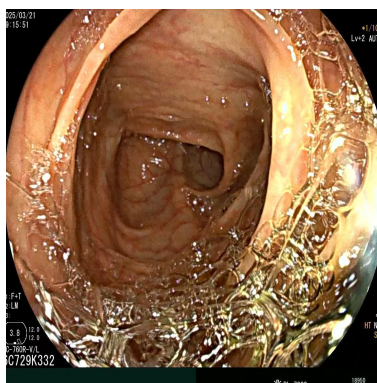

[3]



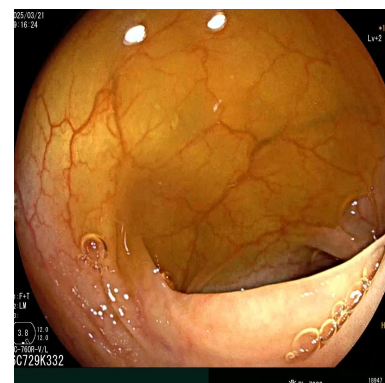

[4]



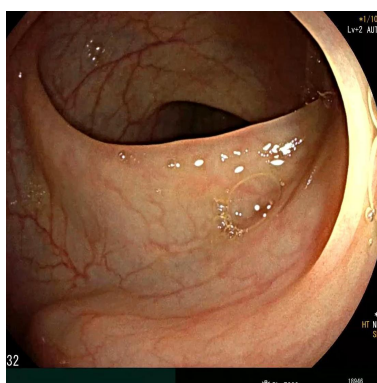

[5]



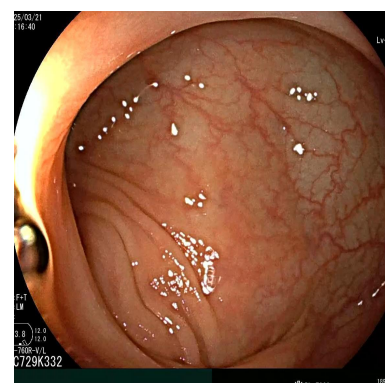

[6]



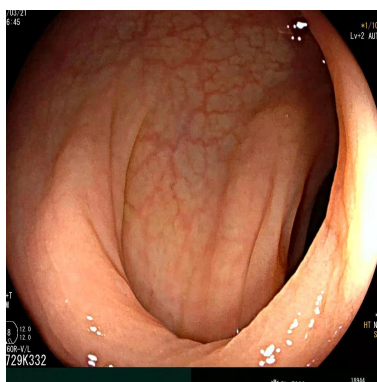

[7]



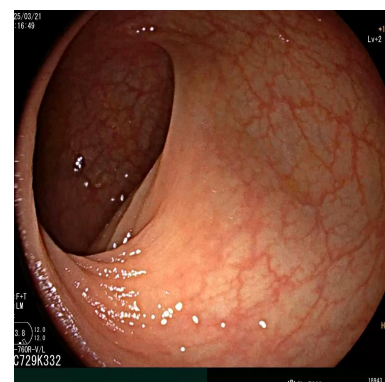

[8]

Signature

นพ.ชอศักดิ์ เสาร์โส

Reported by EndoCAPTURE