



โรงพยาบาลเชียงใหม่

427 หมู่ 2 ตำบล เชียงคาน อำเภอ
เชียงคาน เลข 42110

HN : 0005383

Name : นางพรสวรรค์ แสนชัย

Age : 01-01-1974 (51 ปี)

Operation Date : 22-03-2568 12:25:26

Treatment Coverage :

AN :

Gender: Female

Location :

โครงการคัดกรองมะเร็งลำไส้

(Colonoscopy Screening)

Screening Report (Colonoscopy)

ENDOSCOPIST

พว.จักรวาล วิชาจารย์

ASSISTANTS

N/A

ATTENDENT

PATIENT IN: 12:25:26

OPERATION TIME : 12:25:26 - 12:34:18 (8 Minutes)

WITHDRAWAL TIME : - 12:34:18 (754 Minutes)

INSERTION TIME : 12:25:26 - 00000000 (745 Minutes)

PLACE : Station02

ENDOSCOPE USED : medica SN 00000 [medica]

BRIEF HISTORY : FIT +

INDICATION : CRC screening

ANESTHESIA : IV sedation

MEDICATION : N/A

PRE-DIAGNOSTIC :

BOWEL PREPARATION : Excellent

TECHNIQUE : None

FINDINGS:

Anal canal:	Normal
Rectum:	Normal
Sigmoid Colon:	pedunculated polyp 5 mm NICE 2
Descending Colon:	Normal
Splenic flexure:	Normal
Transverse Colon:	Normal
Hepatic flexure:	Normal
Ascending Colon:	Normal
Appendiceal Orifice:	Normal
Cecum:	Normal
Terminal ileum:	Normal

POST-DIAGNOSTIC

K635 Colonic polyp

PROCEDURE

4542 Polypectomy

COMPLICATION : None Complication

ESTIMATED BLOOD LOSS : N/A

BLOOD TRANSFUSION : N/A

PLAN : N/A



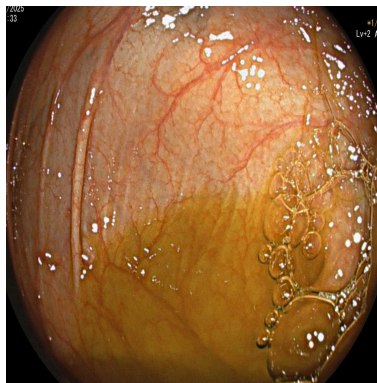

[1]



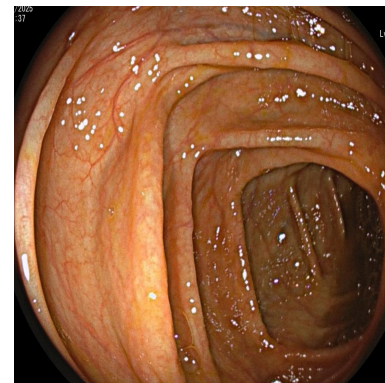

[2]



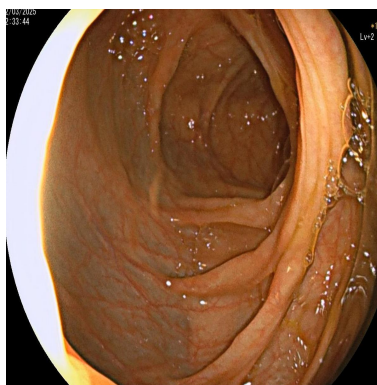

[3]



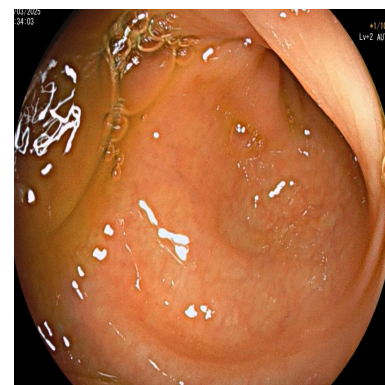

[4]



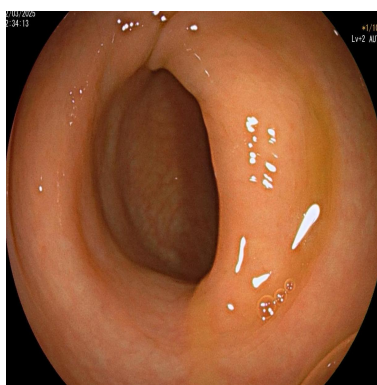

[5]



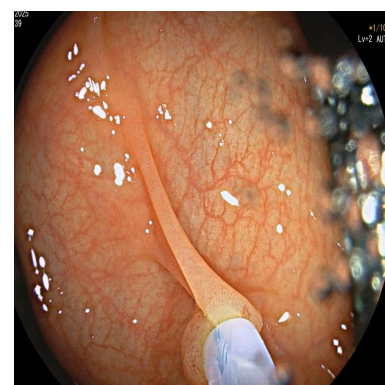

[6]



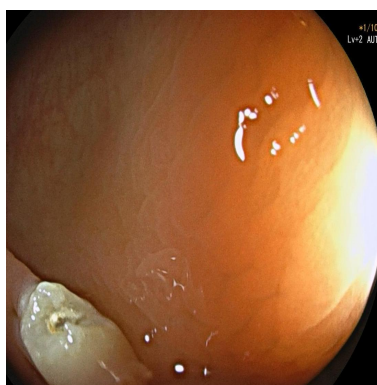

[7]



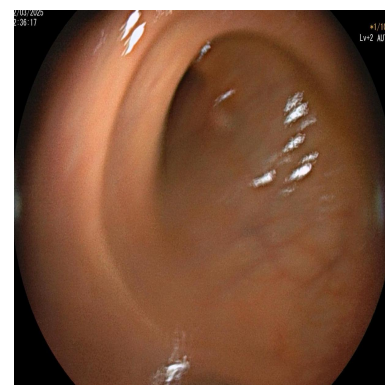

[8]

Signature

จักรวาล

พว.จักรวาล วิชาจารย์

Reported by EndoCAPTURE