



โรงพยาบาลเชียงใหม่

427 หมู่ 2 ตำบล เชียงคาน อำเภอ
เชียงคาน เลข 42110

HN : 0012128

Name : นางคำเบียง พิมพันธ์

Age : 01-01-1958 (67 ปี)

Operation Date : 22-03-2568 11:26:15

Treatment Coverage :

AN :

Gender: Female

Location :

โครงการคัดกรองมะเร็งลำไส้
(Colonoscopy Screening)

Screening Report (Colonoscopy)

ENDOSCOPIST

พญ.อุมพร สีหะวงษ์

ASSISTANTS

N/A

ATTENDENT

พญ.อุมพร สีหะวงษ์

PATIENT IN: 11:26:15

OPERATION TIME : 11:26:15 - 11:28:37 (2 Minutes)

WITHDRAWAL TIME : - 11:28:37 (688 Minutes)

INSERTION TIME : 11:26:15 - 00000000 (686 Minutes)

PLACE : Station 1

ENDOSCOPE USED : medica SN 00000 [medica]

BRIEF HISTORY :

INDICATION : CRC screening

ANESTHESIA : IV sedation

MEDICATION : N/A

BOWEL PREPARATION : Excellent

TECHNIQUE : None

FINDINGS:

Anal canal:	Normal
Rectum:	Normal
Sigmoid Colon:	Normal
Diverticulum	
Descending Colon:	Normal
Splenic flexure:	Normal
Transverse Colon:	Normal
Hepatic flexure:	Normal
diverticulum	
Ascending Colon:	Normal
Appendiceal Orifice:	Normal
Cecum:	Normal
diverticulum	
Terminal ileum:	N/A

POST-DIAGNOSTIC

K573 Diverticulitis/Diverticulosis/Diverticulum

PROCEDURE

4523 Colonoscopy

COMPLICATION : None Complication

ESTIMATED BLOOD LOSS : N/A

BLOOD TRANSFUSION : N/A

PLAN : N/A



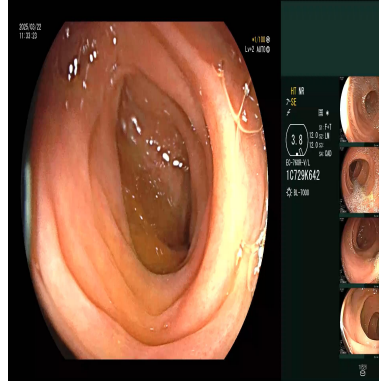

[1]



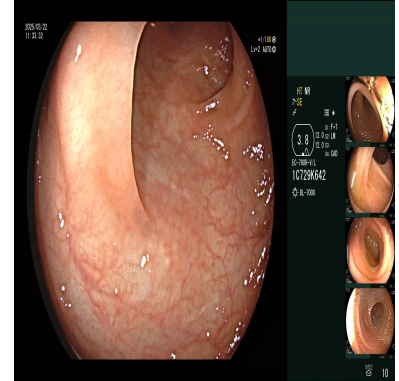

[2]



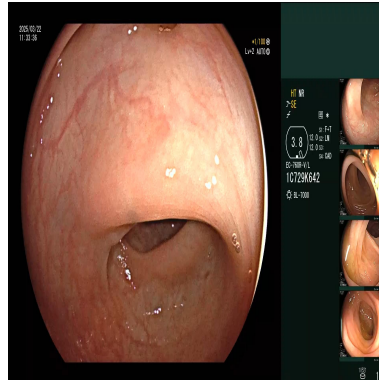

[3]



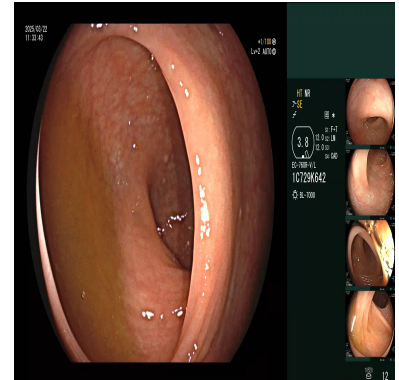

[4]



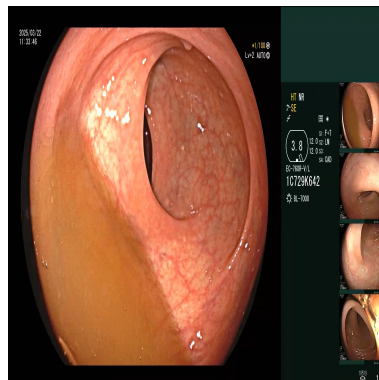

[5]

Signature

พญ.อุมพร สีหะวงษ์

Reported by EndoCAPTURE