



โรงพยาบาลเชียงใหม่

427 หมู่ 2 ตำบล เชียงคาน อำเภอ
เชียงคาน เลข 42110

HN : 0012159

Name : นางปวีดา บ้าง
Age : 01-01-1958 (67 ปี)

AN :

Gender: Female
Location :

โครงการคัดกรองมะเร็งลำไส้
(Colonoscopy Screening)

Operation Date : 22-03-2568 11:37:30
Treatment Coverage :

Screening Report (Colonoscopy)

ENDOSCOPIST

นพ.กิตติธิ์ เต็มรัมย์

ASSISTANTS

N/A

ATTENDENT

PATIENT IN: 11:37:30

OPERATION TIME : 11:37:30 - 11:51:00 (13
Minutes)

WITHDRAWAL TIME : - 11:51:00 (711 Minutes)

INSERTION TIME : 11:37:30 - 00000000 (697
Minutes)

PLACE :

ENDOSCOPE USED : medica SN 00000 [medica]

BRIEF HISTORY : FIT: +

INDICATION : CRC screening

ANESTHESIA : IV sedation

MEDICATION : N/A

PRE-DIAGNOSTIC : FIT: +

BOWEL PREPARATION : Good

TECHNIQUE : None

FINDINGS:

Anal canal:	Normal
Rectum:	Normal
Sigmoid Colon:	Normal
Descending Colon:	Normal
Splenic flexure:	Normal
Transverse Colon:	few diverticular
Hepatic flexure:	Normal
Ascending Colon:	Normal
Appendiceal Orifice:	N/A
Cecum:	N/A
Terminal ileum:	N/A

POST-DIAGNOSTIC

Colonic Diverticulosis

PROCEDURE

4523 Colonoscopy

COMPLICATION : No Immediate Complication

ESTIMATED BLOOD LOSS : N/A

BLOOD TRANSFUSION : N/A

PLAN : N/A



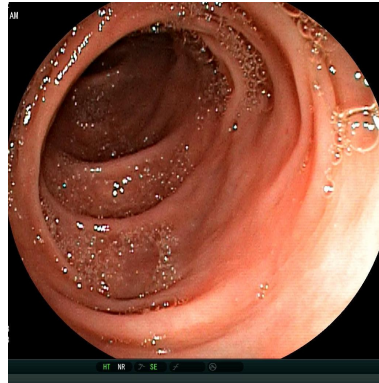

[1]



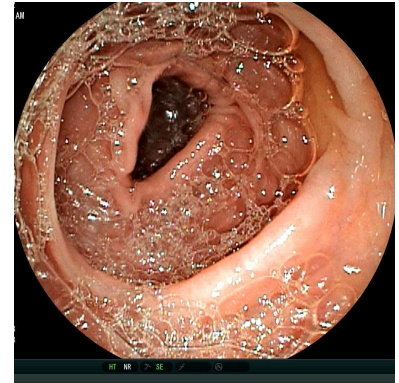

[2]



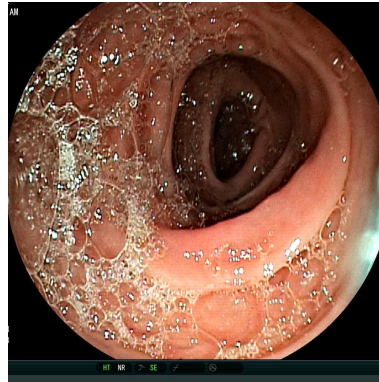

[3]



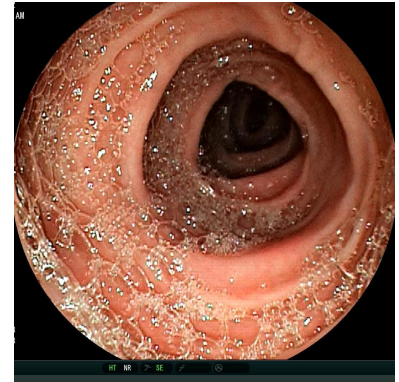

[4]



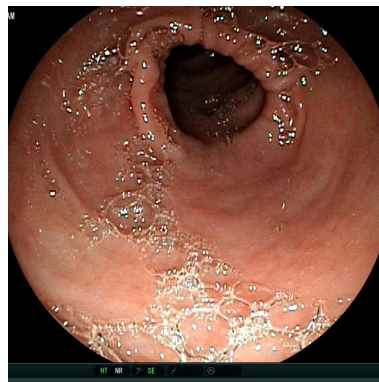

[5]



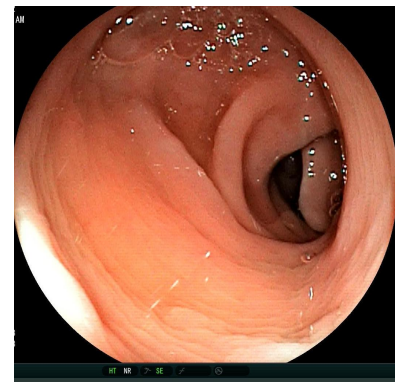

[6]



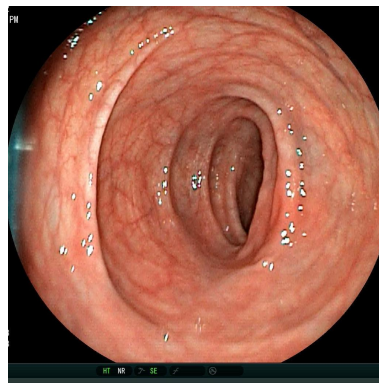

[7]



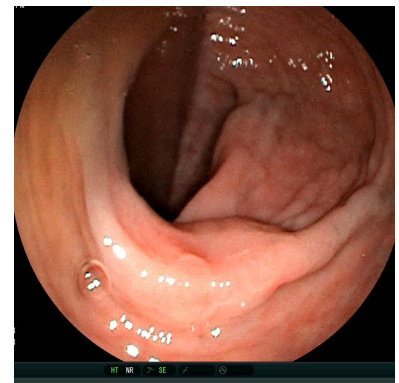

[8]

Signature _____ นพ.กิตติธิ์ เต็มรัมย์

Reported by EndoCAPTURE