



โรงพยาบาลเชียงใหม่

427 หมู่ 2 ตำบล เชียงคาน อำเภอ  
เชียงคาน เลข 42110

HN : 0012159

Name : นางปวีดา บึง  
Age : 01-01-1958 ( 67 ปี )

AN :

Gender: Female  
Location :

โครงการคัดกรองมะเร็งลำไส้  
(Colonoscopy Screening)

Operation Date : 22-03-2568 11:37:30  
Treatment Coverage :

Screening Report (Colonoscopy)

#### ENDOSCOPIST

นพ.กิตติธัช เต็มรัมย์

#### ASSISTANTS

N/A

#### ATTENDENT

PATIENT IN: 11:37:30

OPERATION TIME : 11:37:30 - 11:51:00 ( 13  
Minutes )

WITHDRAWAL TIME : - 11:51:00 (711 Minutes)

INSERTION TIME : 11:37:30 - 00000000 ( 697  
Minutes )

PLACE :

ENDOSCOPE USED : medica SN 00000 [medica]

BRIEF HISTORY : FIT: +

INDICATION : CRC screening

ANESTHESIA : IV sedation

MEDICATION : N/A

PRE-DIAGNOSTIC : FIT: +

BOWEL PREPARATION : Good

TECHNIQUE : None

#### FINDINGS:

|                      |                  |
|----------------------|------------------|
| Anal canal:          | Normal           |
| Rectum:              | Normal           |
| Sigmoid Colon:       | Normal           |
| Descending Colon:    | Normal           |
| Splenic flexure:     | Normal           |
| Transverse Colon:    | few diverticular |
| Hepatic flexure:     | Normal           |
| Ascending Colon:     | Normal           |
| Appendiceal Orifice: | N/A              |
| Cecum:               | N/A              |
| Terminal ileum:      | N/A              |

#### POST-DIAGNOSTIC

Colonic Diverticulosis

#### PROCEDURE

4523 Colonoscopy

COMPLICATION : No Immediate Complication

ESTIMATED BLOOD LOSS : N/A

BLOOD TRANSFUSION : N/A

PLAN : N/A



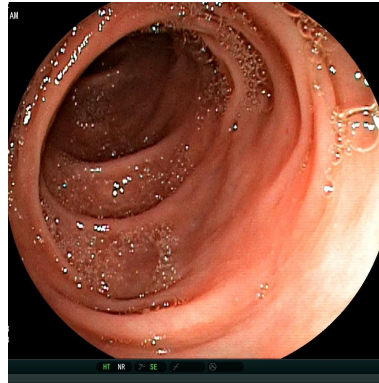

[1]



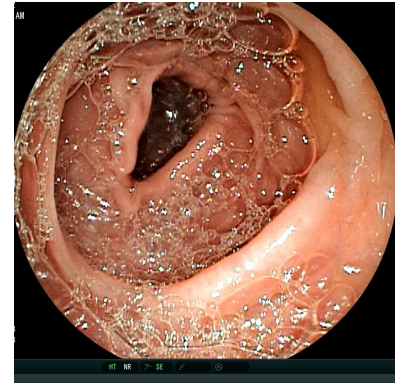

[2]



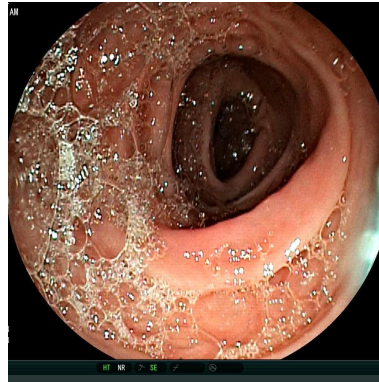

[3]



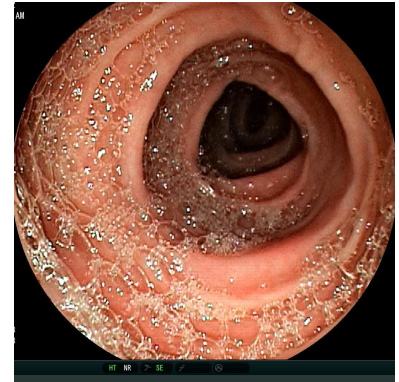

[4]



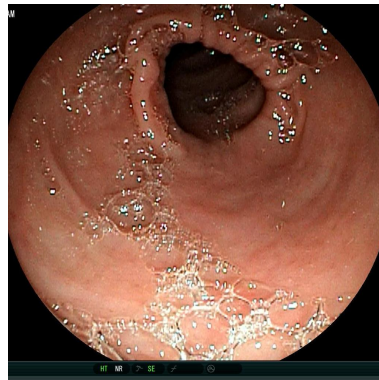

[5]



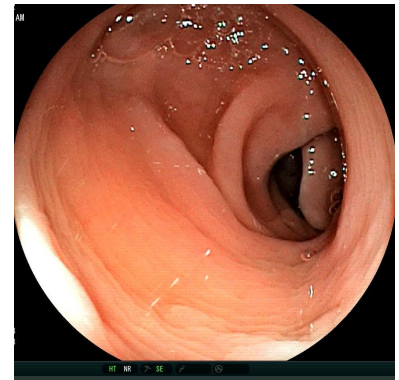

[6]



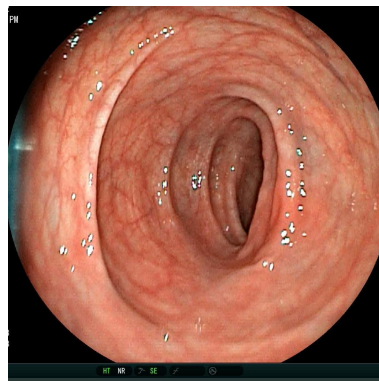

[7]



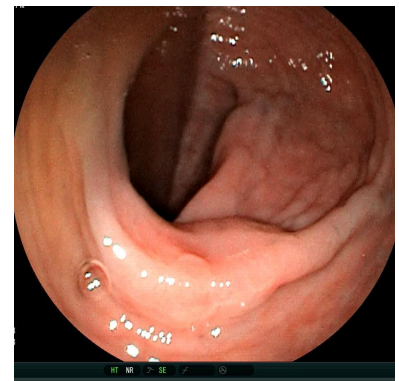

[8]

Signature

กิตติธัช เต็มรัมย์

นพ.กิตติธัช เต็มรัมย์

Reported by EndoCAPTURE