



โรงพยาบาลเชียงใหม่

427 หมู่ 2 ตำบล เชียงคาน อำเภอ  
เชียงคาน เลย 42110

HN : 0018038

Name : นายวรรณศรี คำแสน

Age : 01-01-1958 ( 67 ปี )

Operation Date : 21-03-2568 16:19:53

Treatment Coverage :

AN :

Gender: Male

Location :

โครงการคัดกรองมะเร็งลำไส้  
(Colonoscopy Screening)

Screening Report (Colonoscopy)

#### ENDOSCOPIST

นพ.กิตติรัช เต็มรัมย์

#### ASSISTANTS

N/A

#### ATTENDENT

PATIENT IN: 16:19:53

OPERATION TIME : 16:19:53 - 16:41:14 ( 21  
Minutes )

WITHDRAWAL TIME : - 16:41:14 (1001 Minutes)

INSERTION TIME : 16:19:53 - 00000000 ( 979  
Minutes )

PLACE :

ENDOSCOPE USED : medica SN 00000 [medica]

BRIEF HISTORY : FIT: +

INDICATION : CRC screening

ANESTHESIA : IV sedation

MEDICATION : N/A

PRE-DIAGNOSTIC : FIT: +

BOWEL PREPARATION : Good

TECHNIQUE : None

#### FINDINGS:

|                      |        |
|----------------------|--------|
| Anal canal:          | Normal |
| Rectum:              | Normal |
| Sigmoid Colon:       | Normal |
| Descending Colon:    | Normal |
| Splenic flexure:     | Normal |
| Transverse Colon:    | Normal |
| Hepatic flexure:     | Normal |
| Ascending Colon:     | Normal |
| Appendiceal Orifice: | Normal |
| Cecum:               | Normal |
| Terminal ileum:      | N/A    |

#### POST-DIAGNOSTIC

Normal Colonoscopy

#### PROCEDURE

4523 Colonoscopy

COMPLICATION : No Immediate Complication

ESTIMATED BLOOD LOSS : N/A

BLOOD TRANSFUSION : N/A

PLAN : N/A



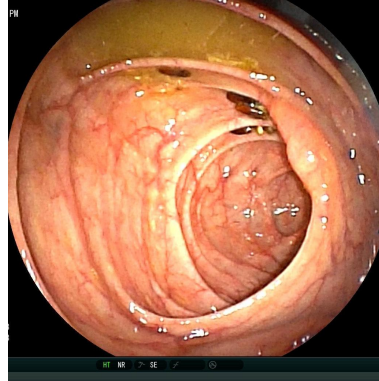

[1]



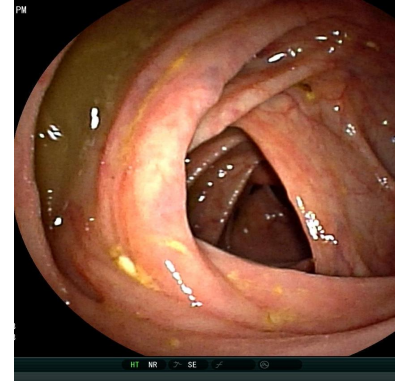

[2]



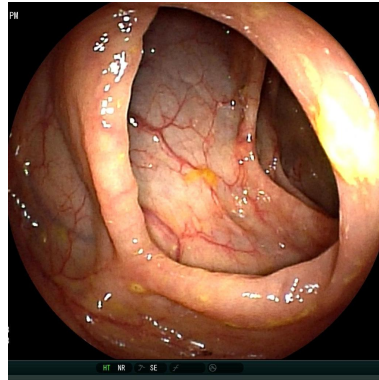

[3]



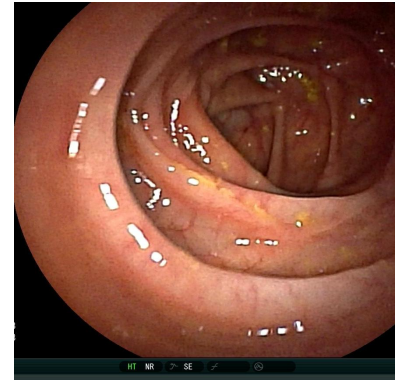

[4]



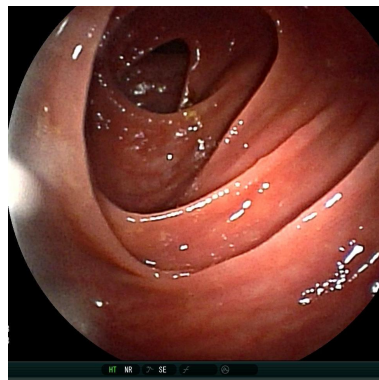

[5]



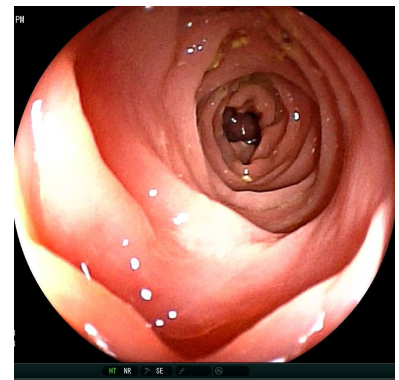

[6]



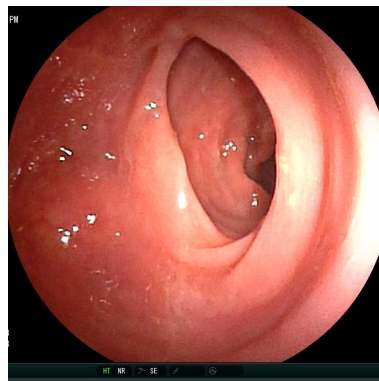

[7]



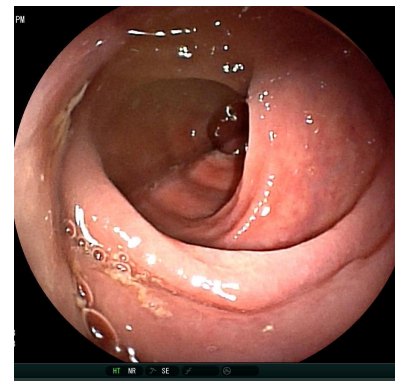

[8]

Signature \_\_\_\_\_ นพ.กิตติรัช เต็มรัมย์

Reported by EndoCAPTURE