



โรงพยาบาลเชียงใหม่

427 หมู่ 2 ตำบล เชียงคน อำเภอ
เชียงคน เลข 42110

HN : 0022820

Name : นายวิวัฒน์ แสงขาว

Age : 01-01-1967 (58 ปี)

Operation Date : 22-03-2568 09:16:05

Treatment Coverage :

AN :

Gender: Male

Location :

โครงการคัดกรองมะเร็งลำไส้

(Colonoscopy Screening)

Screening Report (Colonoscopy)

ENDOSCOPIST

พญ.อุมาพร สีหะวงษ์

ASSISTANTS

N/A

ATTENDENT

PATIENT IN: 09:16:05

OPERATION TIME : 09:16:05 - 09:19:25 (3 Minutes)

WITHDRAWAL TIME : 09:19:26 - 09:19:25 (0 Minutes)

INSERTION TIME : 09:16:05 - 09:19:26 (3 Minutes)

PLACE :

ENDOSCOPE USED : medica SN 00000 [medica]

BRIEF HISTORY : FIT+

INDICATION : CRC screening

ANESTHESIA : IV sedation

MEDICATION : N/A

PRE-DIAGNOSTIC : FIT+

BOWEL PREPARATION : Excellent

TECHNIQUE : None

FINDINGS:

Anal canal:	Normal
Rectum:	Normal
Sigmoid Colon:	Normal
Descending Colon:	Normal
Splenic flexure:	Normal
Transverse Colon:	Normal
Hepatic flexure:	Normal
Ascending Colon:	Normal
Appendiceal Orifice:	Normal
Cecum:	Normal
Terminal ileum:	Normal

POST-DIAGNOSTIC

Normal Colonoscopy

PROCEDURE

4523 Colonoscopy

COMPLICATION : None Complication

ESTIMATED BLOOD LOSS : N/A

BLOOD TRANSFUSION : N/A

PLAN : N/A



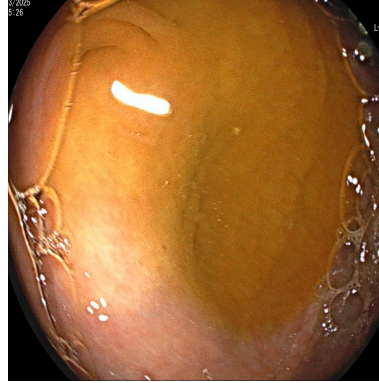

[1]



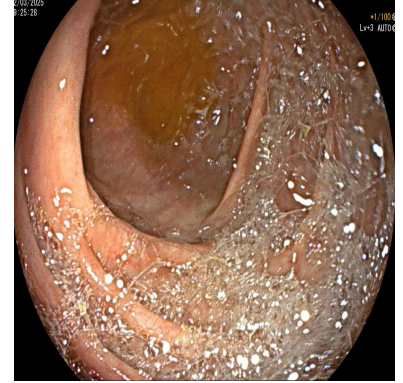

[2]



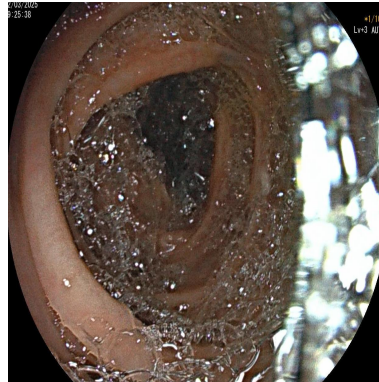

[3]



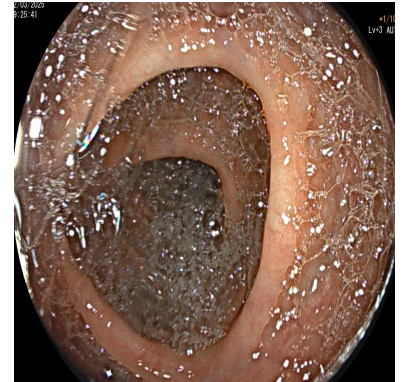

[4]



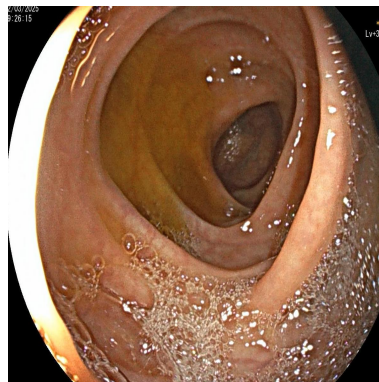

[5]



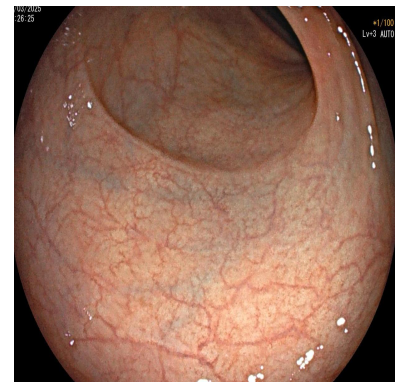

[6]



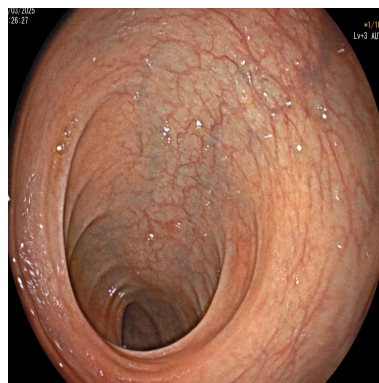

[7]



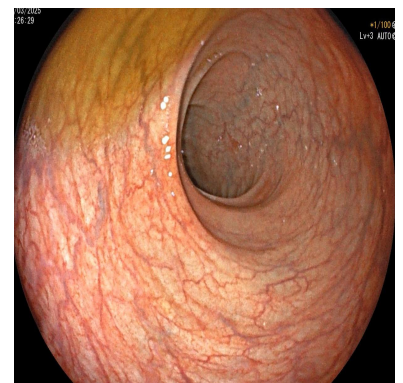

[8]

Signature

พญ.อุมาพร สีหะวงษ์

Reported by EndoCAPTURE