



โรงพยาบาลเชียงใหม่

427 หมู่ 2 ตำบล เชียงคาน อำเภอ
เชียงคาน เลย 42110

HN : 0023280

Name : นายสุรศักดิ์ เมษศรี

Age : 01-01-1967 (58 ปี)

Operation Date : 21-03-2568 16:18:54

Treatment Coverage :

AN :

Gender: Male

Location :

โครงการคัดกรองมะเร็งลำไส้

(Colonoscopy Screening)

Screening Report (Colonoscopy)

ENDOSCOPIST

พญ.อุมพร สีหะวงษ์

ASSISTANTS

N/A

ATTENDENT

พญ.อุมพร สีหะวงษ์

PATIENT IN: 16:18:54

OPERATION TIME : 16:18:54 - 16:33:10 (14
Minutes)

WITHDRAWAL TIME : - 16:33:10 (993 Minutes)

INSERTION TIME : 16:18:54 - 00000000 (978
Minutes)

PLACE :

ENDOSCOPE USED : medica SN 00000 [medica]

BRIEF HISTORY :

INDICATION : CRC screening

ANESTHESIA : IV sedation

MEDICATION : N/A

BOWEL PREPARATION : Good

TECHNIQUE : None

FINDINGS:

Anal canal:

Normal

Rectum:

Normal

Sigmoid Colon:

Normal

Descending Colon:

Normal

Splenic flexure:

Normal

Transverse Colon:

Normal

Hepatic flexure:

Normal

Ascending Colon:

polyp5mm,NICE2

Appendiceal Orifice:

Normal

Cecum:

Normal

Terminal ileum:

N/A

POST-DIAGNOSTIC

K635 Colonic polyp

PROCEDURE

4542 Polypectomy

Cold snare

SPECIMEN : Rt side colon polyp 1 Bottle

COMPLICATION : None Complication

ESTIMATED BLOOD LOSS : N/A

BLOOD TRANSFUSION : N/A

PLAN : N/A



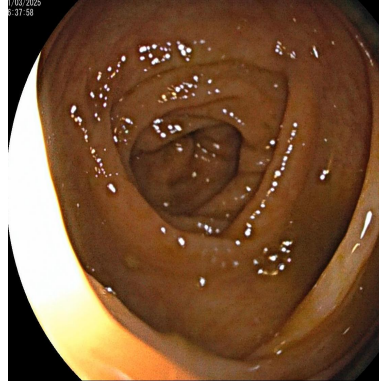

[1]



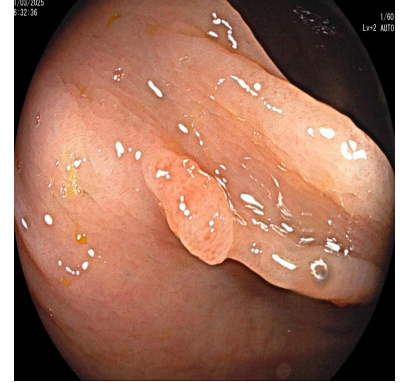

[2]



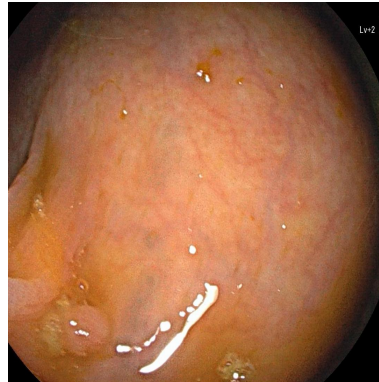

[3]



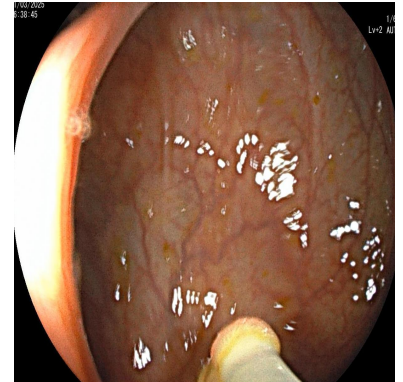

[4]



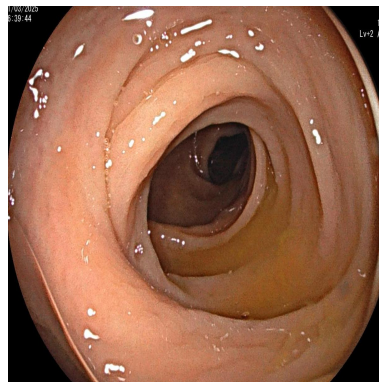

[5]



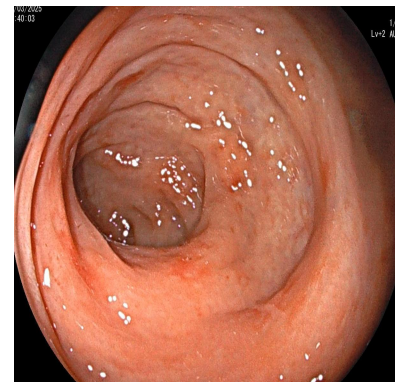

[6]



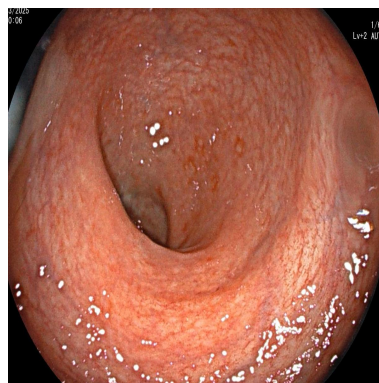

[7]

Signature

พญ.อุมพร สีหะวงษ์

Reported by EndoCAPTURE