



โรงพยาบาลเชียงใหม่

427 หมู่ 2 ตำบล เชียงคาน อำเภอ
เชียงคาน เลข 42110

HN : 0028768

Name : นางบุญมี คำกลั่น

Age : 01-01-1960 (65 ปี)

Operation Date : 21-03-2568 08:34:18

Treatment Coverage :

AN :

Gender: Female

Location :

โครงการคัดกรองมะเร็งลำไส้
(Colonoscopy Screening)

Screening Report (Colonoscopy)

ENDOSCOPIST

endocapture

ASSISTANTS

N/A

ATTENDENT

PATIENT IN: 08:34:18

OPERATION TIME : 08:34:18 - 09:07:24 (33
Minutes)

WITHDRAWAL TIME : - 09:07:24 (547 Minutes)

INSERTION TIME : 08:34:18 - 00000000 (514
Minutes)

PLACE :

ENDOSCOPE USED : medica SN 00000 [medica]

BRIEF HISTORY : FIT+

INDICATION : CRC screening

ANESTHESIA : IV sedation

MEDICATION : N/A

PRE-DIAGNOSTIC : FIT+

BOWEL PREPARATION : Good

TECHNIQUE : None

FINDINGS:

Anal canal:	Normal
Rectum:	Normal
Sigmoid Colon:	Normal
Descending Colon:	Normal
Splenic flexure:	N/A
Transverse Colon:	N/A
Hepatic flexure:	N/A
Ascending Colon:	N/A
Appendiceal Orifice:	N/A
Cecum:	N/A
Terminal ileum:	N/A

Incomplete colonoscopy due to difficult
angulation

POST-DIAGNOSTIC

Sigmoid diverticulosis

PROCEDURE

4523 Colonoscopy

COMPLICATION : None Complication

ESTIMATED BLOOD LOSS : N/A

BLOOD TRANSFUSION : N/A

PLAN : N/A



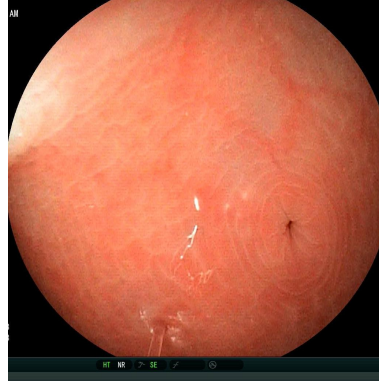

[1]



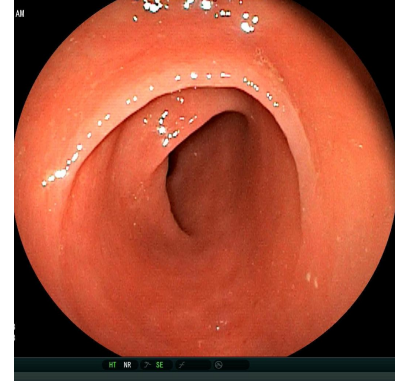

[2]



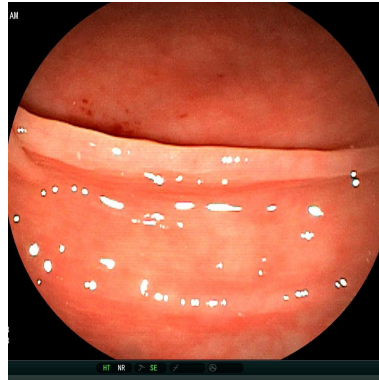

[3]



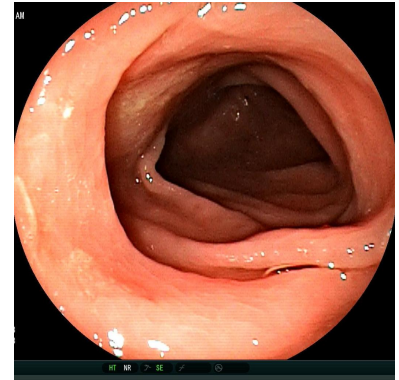

[4]



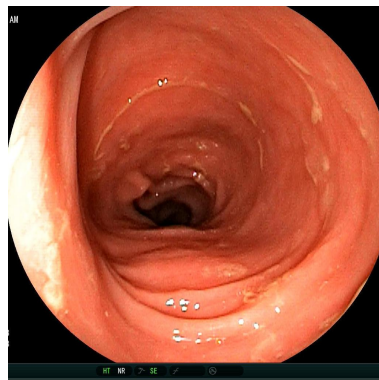

[5]



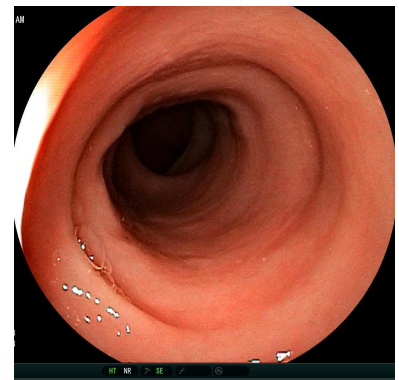

[6]



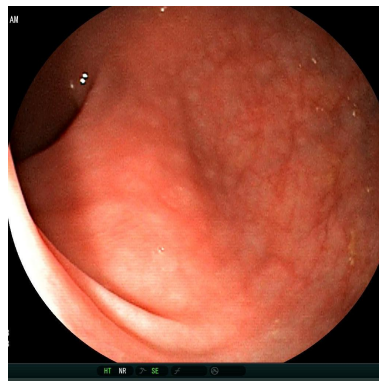

[7]



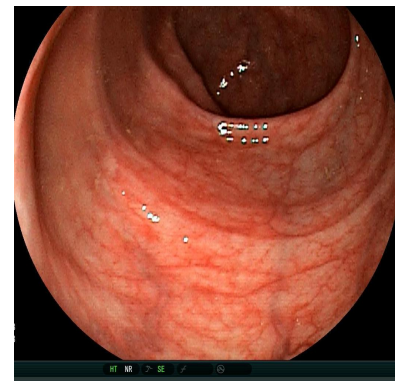

[8]

Signature _____ endocapture

Reported by EndoCAPTURE