



โรงพยาบาลเชียงใหม่

427 หมู่ 2 ตำบล เชียงคน อำเภ
เชียงคน เลข 42110

HN : 0043088

Name : นางสาวดวงใจ คำสีทา

Age : 01-01-1975 (50 ปี)

Operation Date : 22-03-2568 09:26:52

Treatment Coverage :

AN :

Gender: Female

Location :

โครงการคัดกรองมะเร็งลำไส้

(Colonoscopy Screening)

Screening Report (Colonoscopy)

ENDOSCOPIST

นพ.ชอศศักดิ์ เสาร์โสง

ASSISTANTS

N/A

ATTENDENT

PATIENT IN: 09:26:52

OPERATION TIME : 09:26:52 - 09:37:45 (10
Minutes)

WITHDRAWAL TIME : - 09:37:45 (577 Minutes)

INSERTION TIME : 09:26:52 - 00000000 (566
Minutes)

PLACE : Station 1

ENDOSCOPE USED : medica SN 00000 [medica]

BRIEF HISTORY : Fit test positive

INDICATION : CRC screening

ANESTHESIA : IV sedation

MEDICATION : N/A

PRE-DIAGNOSTIC : Fit test positive

BOWEL PREPARATION : Good

TECHNIQUE : None

FINDINGS:

Anal canal:	Normal
Rectum:	Normal
Sigmoid Colon:	Normal
Descending Colon:	Normal
Splenic flexure:	Normal
Transverse Colon:	Normal
Hepatic flexure:	Normal
Ascending Colon:	Normal
Appendiceal Orifice:	Normal
Cecum:	Normal
Terminal ileum:	Normal

POST-DIAGNOSTIC

Normal Colonoscopy

PROCEDURE

4523 Colonoscopy

COMPLICATION : None Complication

ESTIMATED BLOOD LOSS : N/A

BLOOD TRANSFUSION : N/A

PLAN : N/A



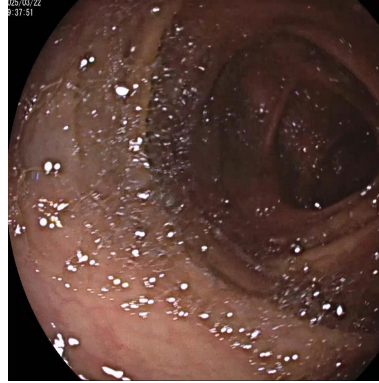

[1]



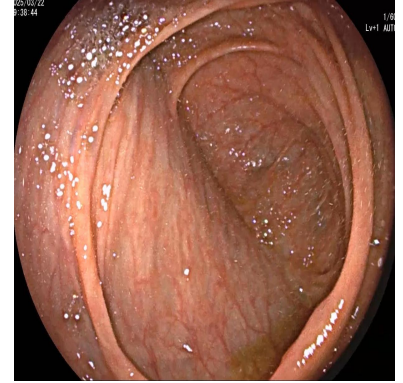

[2]



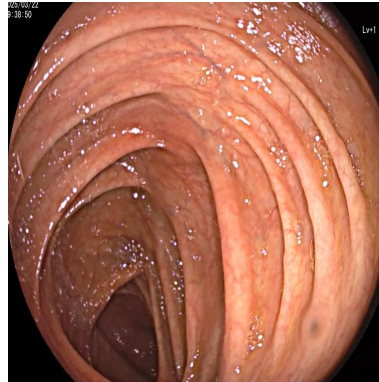

[3]



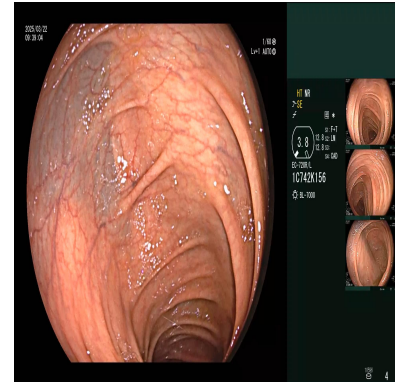

[4]



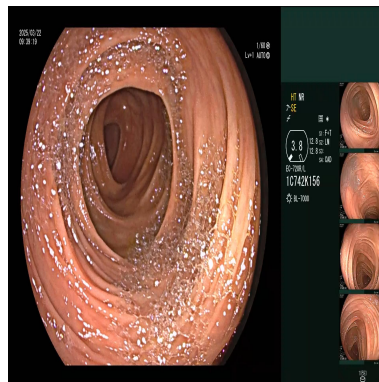

[5]



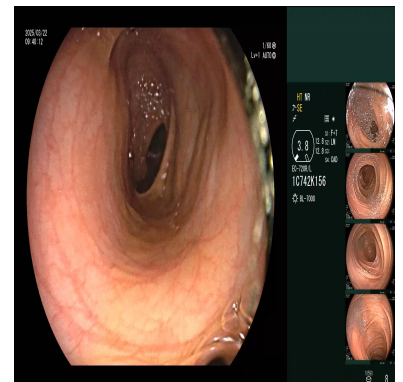

[6]



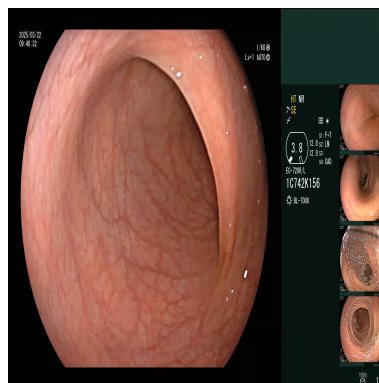

[7]



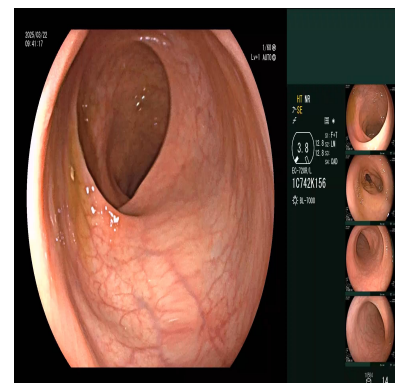

[8]

Signature _____ นพ.ชอศศักดิ์ เสาร์โสง

Reported by EndoCAPTURE